Three-dimensional analysis of pharyngeal airway change of skeletal class III patients in cone beam computed tomography after bimaxillary surgery

Young-Wook Kwon, Jong-Min Lee, Joo-Wan Kang, Chang-Hyen Kim, Je Uk Park Department of Oral and Maxillofacial Surgery, Seoul St. Mary's Hospital, The Catholic University of Korea, Seoul, Korea

Abstract (J Korean Assoc Oral Maxillofac Surg 2012;38:9-13)

Introduction: To evaluate the 3-dimensional changes in the pharyngeal airway of skeletal class III patients after bimaxillary surgery.

Materials and Methods: The study sample consisted of 18 Korean patients that had undergone maxillary setback or posterosuperior movement and mandibular bilateral sagittal split osteotomy setback surgery due to skeletal class III malocclusion (8 males, 10 females; mean age of 28.7). Cone beam computed tomography was taken 1 month before and 6 months after orthognathic surgery. Preoperative and postoperative volumes of the nasopharyngeal, oropharyngeal, and laryngopharyngeal airways and minimum axial areas of the oropharyngeal and laryngopharyngeal spaces were measured. Moreover, the pharyngeal airway volume of the patient group that had received genioplasty advancement was compared with the other group that had not.

Results: The nasopharyngeal and laryngopharyngeal spaces did not show significant differences before or after surgery. However, the oropharyngeal space volume and total volume of pharyngeal airway decreased significantly (P<0.05). The minimum axial area of the oropharynx also decreased significantly.

Conclusion: The results indicate that bimaxillary surgery decreased the volume and the minimum axial area of the oropharyngeal space. Advanced genioplasty did not seem to have a significant effect on the volumes of the oropharyngeal and laryngopharyngeal spaces.

Key words: Orthognathic surgery, Angle class III malocclusion, Pharynx

[paper submitted 2011. 8. 24 / revised 2011. 11. 1 / accepted 2012. 1. 20]

I. Introduction

There has been increasing interest in the change of tongue, hyoid bone, and pharyngeal airway space after bimaxillary surgery¹⁻⁵. Many authors have studied the change in airway space according to the movement direction of the maxilla and mandible and have shown different results. In particular, the impact of mandibular posterior movement on airway was controversial, as one with the airway space reduced and the other with no change^{2,4-13}.

Je Uk Park

E-mail: jupark@catholic.ac.kr

The majority of previous studies on pharyngeal airway change of skeletal class III patients after bimaxillary surgery have been conducted mainly by means of two-dimensional analysis using lateral cephalometric radiograph^{1,6-14}. Few studies on three-dimensional analysis using computed tomograpy (CT) reported that the pharyngeal airway space had insignificant change or even had increased after mandibular setback surgery²⁻⁴. Such disagreement was believed to have resulted from the difference in the corresponding movement direction of the maxilla.

The main purpose this retrospective study is to evaluate the changes of pharyngeal airway volume and minimal axial area in skeletal class III patients undergoing mandibular setback and maxillary setback or posterosuperior movement surgery, which is expected to decrease the pharyngeal airway space. Additionally, the effect of genioplasty advancement on pharyngeal airway was evaluated.

Department of Oral and Maxillofacial Surgery, Seoul St. Mary's Hospital, The Catholic University of Korea, 505, Banpo-dong, Seocho-gu, Seoul 137-501, Korea TEL: +82-2-2258-6291 FAX: +82-2-237-5374

[©] This is an open-access article distributed under the terms of the Creative Commons Attribution Non-Commercial License (http://creativecommons.org/licenses/by-nc/3.0/), which permits unrestricted non-commercial use, distribution, and reproduction in any medium, provided the original work is properly cited.

II. Materials and Methods

1. Materials

The study sample consisted of 18 skeletal class III Korean patients that had undergone maxillary setback or posterosuperior movement and mandibular bilateral sagittal split osteotomy (BSSRO) setback surgery from May 2010 to August 2010 at the Department of Oral and Maxillofacial Surgery, Seoul St. Mary's Hospital, the Catholic University of Korea (8 males and 10 females, mean age of 28.7; range 17-43).

2. Methods

This study was conducted with the approval of the Institutional Review Board in the Catholic University of Korea (Grant No.: KC11RISI0437).

Cone beam CT (CBCT) images of 0.4 mm axial thickness were taken 1 month before (T0) and 6 months after (T1) orthognathic surgery using i-CAT (Imaging Sciences International Inc., Hatfield, PA, USA) CBCT scanner. Patients were instructed to sit upright in natural head position with their jaws at maximum intercuspation and the lips and tongue in a resting position.

The axial images were reconstructed into threedimensional images using InVivo Dental software (version 5.1; Anatomage, San Jose, CA, USA). The three-dimensional images were reoriented by using Frankfort horizontal (FH) plane. The FH plane was constructed from the right and left porions located in the most superior point of the external auditory meatus and the left orbitale.(Fig. 1)

The airway space was divided into nasopharyngeal space, oropharyngeal space, and laryngopharyngeal space. Three horizontal pharyngeal cross sections were parallel to the FH plane and each passed through posterior nasal spine (PNS), epiglottis tip, and the most anteroinferior point of the body of 4th cervical spine (C4). The anterior limit of the nasopharyngeal space was defined by the coronal plane perpendicular to the FH plane and sagittal plane that passes through PNS. Oropharyngeal space was defined as the airway space between the planes passing through PNS and the epiglottis tip. Laryngopharyngeal space was defined as the airway space between the plane passing through the epiglottis tip and the most anteroinferior point of the body of C4.(Fig. 2)

Since the airway is an empty space surrounded with hard and soft tissue, the Inversion function of InVivo Dental software was used. The space of interest was separated by removing the unnecessary structures through freehand sculpture function.(Fig. 3) To standardize the measured values and to minimize the errors, the voxels within the range of -1,024 HU and -600 HU were calculated. The volume was

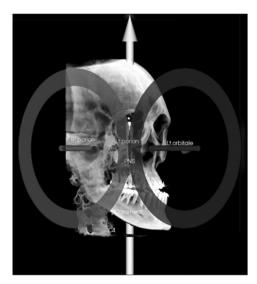

Fig. 1. Frankfort horizontal plane, the horizontal reference plane, was constructed from both porions and the left orbitale. *Young-Wook Kwon et al: Three-dimensional analysis of pharyngeal airway change of skeletal class III patients in cone beam computed tomography after binaxillary surgery. J Korean Assoc Oral Maxillofac Surg 2012*

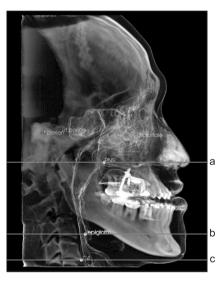

Fig. 2. Three cross-sectional planes of the pharyngeal airway used in this study. a: horizontal plane parallel to the Frankfort horizontal (FH) plane passing through posterior nasal spine (PNS), b: horizontal plane parallel to the FH plane passing through the superior margin of the epiglottis, c: horizontal plane parallel to the FH plane passing through the fourth cervical vertebra body.

Young-Wook Kwon et al: Three-dimensional analysis of pharyngeal airway change of skeletal class III patients in cone beam computed tomography after bimaxillary surgery. J Korean Assoc Oral Maxillofac Surg 2012

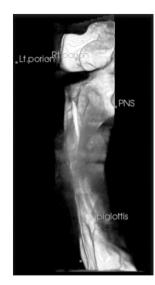

Fig. 3. Volume-rendered image of the pharyngeal airway. Young-Wook Kwon et al: Three-dimensional analysis of pharyngeal airway change of skeletal class III patients in cone beam computed tomography after binaxillary surgery. J Korean Assoc Oral Maxillofac Surg 2012

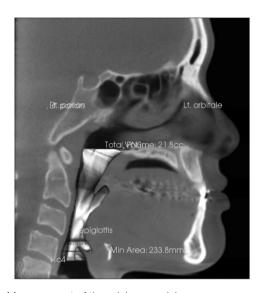

Fig. 4. Measurement of the minimum axial area. Young-Wook Kwon et al: Three-dimensional analysis of pharyngeal airway change of skeletal class III patients in cone beam computed tomography after bimaxillary surgery. J Korean Assoc Oral Maxillofac Surg 2012

then measured through the volume measurement function of the software. The airway measurement function was used to measure the minimum cross-sectional area of each airway space.(Fig. 4)

All statistical analyses of the obtained data were performed using the SPSS program (version 18.0; SPSS Inc., Chicago, IL, USA). The differences of the airway space volume and the minimum cross-sectional area between T0 and T1 were evaluated through a Wilcoxon-signed rank test. The pharyngeal airway changes of the genioplasty advancement

Table 1. Volumetric changes in the pharyngeal airway

Measurement	T0 (mm ³)	T1 (mm ³)	P-value
Nasopharynx	17,947±5,568	18,182±7,366	0.983
Oropharynx	19,648±8,300	14,710±5,916	0.001*
Laryngopharyx	$5,534 \pm 3,010$	5,334±3,179	0.811
Pharynx	43,130±13,595	38,227±13,688	0.011*

(**P*<0.05)

Values are mean±standard deviation.

Young-Wook Kwon et al: Three-dimensional analysis of pharyngeal airway change of skeletal class III patients in cone beam computed tomography after bimaxillary surgery. J Korean Assoc Oral Maxillofac Surg 2012

Table 2. Changes in the minimum axial area

Measurement	T0 (mm ²)	T1 (mm ²)	<i>P</i> -value
Oropharyngeal minimum axial section area	249.33±126	166.86±94	0.003*
Laryngopharyngeal minimum axial section area	204.46±114	190.73±110	0.446

(*P<0.05)

Values are mean±standard deviation.

Young-Wook Kwon et al: Three-dimensional analysis of pharyngeal airway change of skeletal class III patients in cone beam computed tomography after binaxillary surgery. J Korean Assoc Oral Maxillofac Surg 2012

Table 3. Comparison of volumetric changes in the pharyngeal airway between patients with and without advanced genioplasty

Measurement	With genioplasty (T1-T0)	Without genioplasty (T1-T0)	<i>P</i> -value
Oropharynx (mm ³)	-4,373±2,488	-5,322±5,320	0.93
Laryngopharyx (mm ³)	467±2,563	-496±2,242	0.536

Values are mean±standard deviation.

Young-Wook Kwon et al: Three-dimensional analysis of pharyngeal airway change of skeletal class III patients in cone beam computed tomography after bimaxillary surgery. J Korean Assoc Oral Maxillofac Surg 2012

group (7 patients) and the other without genioplasty (11 patients) at T0 and T1 were analyzed by Mann-Whitney U test. P<0.05 was regarded as significant.

III. Results

From the analysis of the CBCT data, a significant reduction in oropharyngeal space volume was observed (P<0.05). (Table 1) The total pharyngeal space volume which includes nasopharyngeal space, oropharyngeal space, and laryngopharyngeal space significantly decreased from an average of 43,130±13,595 mm³ preoperatively to an average of 38,227±13,688 mm³ postoperatively. There was no significant difference in nasopharyngeal and laryngopharyngeal space volume. The change of oropharyngeal space volume was from an average of 19,648±8,300 mm³ at T0 to an average of 14,710±5,916 mm³ at T1.(Table 1) The minimum cross-sectional area of oropharyngeal space decreased from an average of $249.33\pm126 \text{ mm}^2$ at T0 to an average of $166.86\pm94 \text{ mm}^2$ at T1 (*P*<0.05). The minimum cross-sectional area of laryngopharyngeal space decreased from an average of $204\pm114 \text{ mm}^2$ at T0 to an average of $190.73\pm110 \text{ mm}^2$ at T1. However, the difference was not statistically significant.(Table 2)

For the genioplasty advancement group, the oropharyngeal space volume decreased by an average of $4,373\pm2,488 \text{ mm}^3$, and the laryngopharyngeal space volume decreased by an average of $496\pm2,242 \text{ mm}^3$. In the group without genioplasty, the average oropharyngeal space volume showed a small decrease, whereas the laryngopharyngeal space volume was slightly increased. However, the changes in both groups were not statistically significant.(Table 3)

IV. Discussion

Pharyngeal airway change corresponding to soft and hard tissue change from orthognathic surgery have been thought to be important in functional aspect, and numerous previous studies have evaluated it¹⁻¹⁵. Until recently, cephalometry was mainly used in studies with purpose of finding out relationship between orthognathic surgery and pharyngeal airway space. In a series of studies on mandibular setback surgery, the distance between tongue base and pharyngeal wall in the lateral cephalometry has been shown to decrease significantly^{6,8,10,11}. In contrast, Saitoh⁹ reported that oropharyngeal area first showed significant decrease in 3-6 months after surgery and after 2 years the change was not significant anymore. On the other hand, Kawakami et al.⁷ reported that there first was no change in the distance between tongue base and pharyngeal wall up to 1 month. One year after, the significant reduction of the distance followed with the superior movement of hyoid bone.

There also was controversy for the bimaxillary surgery. Chen et al.¹⁴ reported that for mandibular single jaw setback surgery, airway distance was significantly decreased both in oropharynx and laryngopharynx. However, for bimaxillary surgery with maxillary advancement, airway distance first decreased until 3-6 months postoperatively and after 2 years, there was no significant change. Marşan et al.¹⁵ and Pereira-Filho et al.¹ also reported similar results. In other studies with two dimensional analysis conducted on CT, anteroposterior distance and width of airway space at the level of tongue base was shown to decrease postoperatively^{12,13}. Mattos et al.⁵ conducted a meta analysis and reported that in mandibular

12

single jaw setback surgery, anteroposterior airway distance decreased at the level of soft palate and tongue base. For the bimaxillary surgery with maxillary advancement, the anteroposterior airway distance at the level of soft palate and tongue base still decreased and the distance increased only at the level of posterior nasal spine. They also reported that whether significant change of cross sectional area of airway before and after mandibular setback or bimaxillary surgery is there or not is yet controversial.

However, these two dimensional studies based on lateral cephalometry or CT have innate limitations to reflect three dimensional changes of airway after orthognathic surgery. Because of this limitation, the study results of three dimensional changes of airway on CT or CBCT are showing different results²⁻⁴. Park et al.² reported that there was no significant change of nasopharyngeal and oropharyngeal airway volume after mandibular setback surgery. They suggested that the sagittal compression of the pharyngeal airway was compensated by physiologic deformation such as lateral expansion. Jakobsone et al.³ reported that after bimaxillary surgery with maxillary advancement and mandibular setback, oropharyngeal and hypopharyngeal airway volume increased. They assumed that the difference of their result from the previous works was from the movement of the tongue to the space created by advancement of maxilla on an average of 4.6 mm. Hong et al.⁴ observed significant decrease of airway volume in both mandibular setback group and bimaxillary surgery group on CBCT. However, the direction of maxillary movement was not specified in their study. The present study showed significant decrease of oropharyngeal airway volume which was similar to the result of Hong et al.⁴. Until present, there was no study in the literature that evaluated the impact of maxillary posterior or posterior superior movement on the pharyngeal airway space in combination with BSSRO setback. In this study, there was no significant change of nasopharyngeal space volume. Whether oropharyngeal space will be affected by maxillary posterior movement alone is uncertain and requires further study.

From the results of previous studies on nasal airway resistance after maxillary movement, the resistance has been shown to follow the change of nares which has the smallest cross sectional area of the nasal airway^{16,17}. From this point of view, evaluating the least cross sectional area of each airway space would reflect the functional aspect, such as airway resistance. In this study, we evaluated the change of the minimum cross sectional area of oropharyngeal and

laryngopharyngeal space. The oropharyngeal space showed significant decrease, whereas the laryngopharyngeal space did not.

Genioglossus advancement is one of the surgical therapies for obstructive sleep apnea syndrome¹⁸. Similarly, we expected genioplasty advancement to have effect on the position of the hyoid bone and tongue which would then have effect on the pharyngeal airway space. We compared the laryngopharyngeal airway volume between one group that had genioplasty advancement and the other that had not. Althought there was difference in mean laryngopharyngeal airway volume, it was not statistically significant. It might have been due to the small amount of advancement, which was an average of 3.42 mm.

The present study had limitations such as relatively short follow up period of 6 months and small sample size. In future studies, longer follow up period and larger sample size would help us to have better knowledge of the pharyngeal airway changes.

V. Conclusion

In the study of 18 Korean patients that had received bimaxillary surgery with mandibular BSSRO setback and maxillary posterior or posterosuperior movement and had had the follow up period of 6 months, the following results were obtained.

- 1. Nasopharyngeal and laryngopharyngeal airway volume did not have significant change whereas oropharyngeal volume decreased significantly.
- 2. The minimum cross sectional area of oropharyngeal space decreased after surgery, and laryngopharyngeal space did not show significant change.
- 3. The genioplasty advance did not have significant effect on the oropharyngeal and laryngopharyngeal airway volume.

References

- Pereira-Filho VA, Castro-Silva LM, de Moraes M, Gabrielli MF, Campos JA, Juergens P. Cephalometric evaluation of pharyngeal airway space changes in class III patients undergoing orthognathic surgery. J Oral Maxillofac Surg 2011;69:e409-15.
- 2. Park JW, Kim NK, Kim JW, Kim MJ, Chang YI. Volumetric,

planar, and linear analyses of pharyngeal airway change on computed tomography and cephalometry after mandibular setback surgery. Am J Orthod Dentofacial Orthop 2010;138:292-9.

- Jakobsone G, Neimane L, Krumina G. Two- and three-dimensional evaluation of the upper airway after bimaxillary correction of Class III malocclusion. Oral Surg Oral Med Oral Pathol Oral Radiol Endod 2010;110:234-42.
- Hong JS, Park YH, Kim YJ, Hong SM, Oh KM. Three-dimensional changes in pharyngeal airway in skeletal class III patients undergoing orthognathic surgery. J Oral Maxillofac Surg 2011;69: e401-8.
- Mattos CT, Vilani GN, Sant'Anna EF, Ruellas AC, Maia LC. Effects of orthognathic surgery on oropharyngeal airway: a metaanalysis. Int J Oral Maxillofac Surg 2011;40:1347-56.
- Chen F, Terada K, Hanada K, Saito I. Predicting the pharyngeal airway space after mandibular setback surgery. J Oral Maxillofac Surg 2005;63:1509-14.
- Kawakami M, Yamamoto K, Fujimoto M, Ohgi K, Inoue M, Kirita T. Changes in tongue and hyoid positions, and posterior airway space following mandibular setback surgery. J Craniomaxillofac Surg 2005;33:107-10.
- Eggensperger N, Smolka W, Iizuka T. Long-term changes of hyoid bone position and pharyngeal airway size following mandibular setback by sagittal split ramus osteotomy. J Craniomaxillofac Surg 2005;33:111-7.
- Saitoh K. Long-term changes in pharyngeal airway morphology after mandibular setback surgery. Am J Orthod Dentofacial Orthop 2004;125:556-61.
- Marşan G, Cura N, Emekli U. Changes in pharyngeal (airway) morphology in Class III Turkish female patients after mandibular setback surgery. J Craniomaxillofac Surg 2008;36:341-5.
- 11. Muto T, Yamazaki A, Takeda S, Sato Y. Effect of bilateral sagittal split ramus osteotomy setback on the soft palate and pharyngeal airway space. Int J Oral Maxillofac Surg 2008;37:419-23.
- Kawamata A, Fujishita M, Ariji Y, Ariji E. Three-dimensional computed tomographic evaluation of morphologic airway changes after mandibular setback osteotomy for prognathism. Oral Surg Oral Med Oral Pathol Oral Radiol Endod 2000;89:278-87.
- Degerliyurt K, Ueki K, Hashiba Y, Marukawa K, Nakagawa K, Yamamoto E. A comparative CT evaluation of pharyngeal airway changes in class III patients receiving bimaxillary surgery or mandibular setback surgery. Oral Surg Oral Med Oral Pathol Oral Radiol Endod 2008;105:495-502.
- Chen F, Terada K, Hua Y, Saito I. Effects of bimaxillary surgery and mandibular setback surgery on pharyngeal airway measurements in patients with Class III skeletal deformities. Am J Orthod Dentofacial Orthop 2007;131:372-7.
- Marşan G, Vasfi Kuvat S, Oztaş E, Cura N, Süsal Z, Emekli U. Oropharyngeal airway changes following bimaxillary surgery in Class III female adults. J Craniomaxillofac Surg 2009;37:69-73.
- Turvey TA, Hall DJ, Warren DW. Alterations in nasal airway resistance following superior repositioning of the maxilla. Am J Orthod 1984;85:109-14.
- Ghoreishian M, Gheisari R. The effect of maxillary multidirectional movement on nasal respiration. J Oral Maxillofac Surg 2009;67:2283-6.
- Riley RW, Powell NB, Guilleminault C. Inferior sagittal osteotomy of the mandible with hyoid myotomy-suspension: a new procedure for obstructive sleep apnea. Otolaryngol Head Neck Surg 1986;94: 589-93.