Case Report

Irreversible Hemorrhagic Complication of Recurrent Posterior Reversible Encephalopathy Syndrome in a **Patient with Systemic Lupus Erythematosus**

Ho Kyun Kim¹, Hui Joong Lee^{2, 3}, Kyung Min Shin³

- ¹Department of Radiology, Catholic University of Daegu School of Medicine, Daegu, Korea
- ²Department of Radiology, Kyungpook National University Hospital, Daegu, Korea
- ³Department of Radiology, Kyungpook National University, School of Medicine, Daegu, Korea

Although most cases of posterior reversible encephalopathy syndrome (PRES) are reversible, irreversible lesions as a form of hemorrhage or infarction have been described. PRES as a complication of systemic lupus erythematosus (PRES-SLE) is associated with hypertension or use of immunosuppressive agents. We present a case of recurrent atypical PRES-SLE, which showed restricted diffusion in the first manifestation of SLE, resulted in parenchymal hemorrhagic transformations in the recurrent episode.

Index words: Posterior reversible encephalopathy syndrome \cdot Hemorrhage \cdot SLE \cdot MRI

INTRODUCTION

A diagnosis of posterior reversible encephalopathy syndrome (PRES) is based on a combination of clinical symptoms including headache, altered alertness, abnormalities of visual perception, and seizure, and characteristic neuroimaging findings of transient white matter edema, mostly in the posterior parietal-temporaloccipital regions of the brain (1, 2). Conditions commonly associated with PRES include severe hypertension, eclampsia/ preeclampsia, immunosuppressive medications including cyclosporine and taclorimus, antineoplastic agents, and various cause of renal failure

(3, 4).

PRES as a complication of systemic lupus erythematosus (PRES-SLE) is not uncommon and neurologic or psychiatric abnormalities occur in up to two-thirds of patients with SLE (4). Usually PRES is reversible vasogenic edema in the posterior circuation territories, although atypical findings such as conversion to irreversible cytotoxic edema, hemorrhage, and enhancement have been described (3). And cytotoxic edema surrounded by extensive vasogenic edema resulted in poor outcome. We report a case of PRES-SLE showing irreversible hemorrhagic transformation as a complication of recurrent PRES.

- Received; November 1, 2012 Revised; December 18, 2012
- Accepted; January 17, 2013

This research was supported by Basic Science Research Program through the National Research Foundation of Korea (NRF) funded by the Ministry of Education, Science and Technology (2012005117)

Corresponding author: Hui Joong Lee, M.D.

Department of Radiology, Kyungpook National University Hospital, 52 Samduk 2ga, Jung-gu, Daegu 700-721, Korea.

Tel. 82-53-420-5390, Fax. 82-53-422-2677

E-mail: leehuijoong@knu.ac.kr

CASE REPORT

A 29-year-old woman without any specific disease history presented general tonic clonic seizure. Brain magnetic resonance imaging (MRI) demonstrated increased signal intensities in the gray and white matter of parieto-temporo-occipital lobes on T2weighted images (T2-WI) and fluid attenuated inversion recovery (FLAIR) (Fig. 1). Most of the lesions exhibited high values on the apparent diffusion coefficient (ADC) map, however area of diffusion restriction was seen in the gray matter of left temporoocciptal lobe. MRA showed no demonstrable vascular abnormality. She was diagnosed with PRES and provided with intensive control of blood pressure with IV antihypertensive agent.

She had proteinuria, a creatinine of 1.2 mg/dL. The laboratory studies disclosed leukocytes 15 900/mm³, hemoglobulin 7.2 g/dL, platelets 179 000/mm³, serum albumin 2.5 g/dL, C-reactive protein 2.2 mg/dL (reference, < 0.5), positive antinuclear antibodies (ANA) and anti-double stranded DNA antibodies (anti-dsDNA), and a low serum complement (C3: 24.3 mg/dL, reference, 90-180; C4: 2.1 mg/dL, reference, 10-40). Anti-cardiolipin, anti-phospholipid and lupus anticoagulant antibodies were negative and coagulation tests were normal. And she diagnosed lupus nephritis (WHO class IV) by renal biopsy. The patient did not experience chills or fever, and no evidence of viral or bacterial infection after extensive evaluation, including blood cultures, HIV and syphilis serology.

She was treated with methylprednisolone and cyclophosphamide pulse therapy followed by high doses of cyclosporine. Her systolic blood pressure was normalized to less than 130 mmHg, and her neurological symptoms resolved completely. Pancytopenia, developed after cyclophosphamide pulse therapy, was corrected by neutrogin. The bilateral posterior

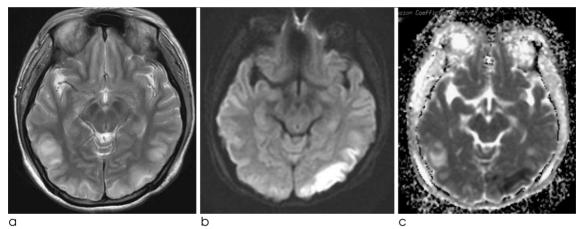

Fig. 1. A 29-year-old woman with SLE. T2-weighted image of magnetic resonance imaging shows increased signal intensities in the gray and white matter of parieto-temporo-occipital lobes (a). Most of the lesions exhibited high values on the apparent diffusion coefficient map, however area of diffusion restriction was seen in the gray matter of left temporoocciptal lobe on diffusion weighted image (b) and apparent diffusion coefficient map (c).

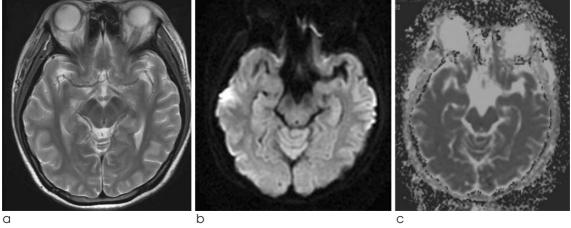

Fig. 2. MRI after one month shows near complete resolution of the bilateral posterior cerebral lesions.

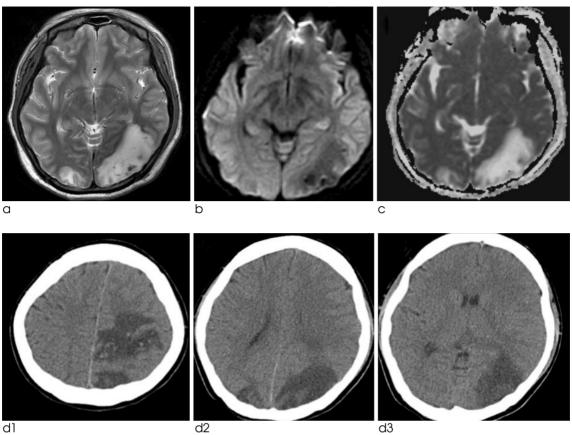

Fig. 3. MRI after two months shows extensive edematous lesions with hemorrhagic transformation in the left frontoparietal and temporooccipital lobes and right occipital lobe on T2WI (a), diffusion weighted image (b) and apparent diffusion coefficient map (c) and CT (d1, d2 and d3).

cerebral lesions had disappeared on follow-up MRI 1 month later (Fig. 2).

2 months later, she suddenly developed hypertension (190/130 mmHg), headache, a generalized seizure, and then confusion, vertigo and slurred speech. MRI showed extensive edematous lesions in the left frontoparietal and temporooccipital lobes and right occipital lobe on T2WI and FLAIR. And dark signal intensity spots suggestive hemorrhagic transformation are contained within the left occipital lesion, previously shown cytotoxic edema, and left parietal lobe (Fig. 3). Most of the lesions except small gliotic change were resolved on follow-up MRI.

DISCUSSION

DWI may be helpful for distinguishing arterial ischemic injury (characterized by a reduced ADC) from vasogenic brain edema (characterized by increased ADC), which is characteristically seen in PRES (5). However, a few case reports have described cytotoxic edema as a complication of PRES (6). Covarrubias et al. (6) reported that six of 22 PRES patients showed areas of high DWI signal intensity with normal ADC values, which they called pseudonormalized, surrounded by abnormal T2 signal intensity and high ADC values. The high DWI signal intensity and pseudonormalization were associated with an adverse outcome, and so might represent the earliest sign of non reversibility as severe vasogenic edema progressees to cytotoxic edema.

The pathophysiology of PRES is not clear. Severe hypertension with failed auroregulation, leading to hyperperfusion and breakthrough brain edema remains more popular as a potential cause of the vasogenic edema. Alternatively, cerebral autoregulatory vasoconstriction, ischemica, hypoperfusion, and subsequent brain edema have been demonstrated and could account for the watershed pattern (3, 7, 8).

Hinchey et al. (1) identified 2 patients who developed PRES-SLE and suggested that the mechanism of PRES was a brain-capillary leak syndrome related to hypertension, fluid retention, and the cytotoxic effects of immunosuppressive agents on the vascular endothelium. In our case, the patient was hospitalized with generalized seizure and showed hypertension and oliguria. She had no medication history for immunosuppressive agent. Therefore the 1st episode of PRES-SLE seemed to be associated with hypertension and fluid retention. However, area of diffusion high signal intensity with decreased ADC was seen in the gray matter of the left temporooccipital lobe, which showed near complete resolution on the follow-up MRI. MRA was normal. The pathophysiology of the PRES-SLE with diffusion restriction is not clear, but both of the two hypotheses may be available.

Recurrent episode of PRES is not common, and the incidence is unknown. To our best knowledge, there was only one case report for recurrent PRESS-SLE (9). In the case report, MRA showed narrowing segment of right M1 and left A2, representing either vasospasm or vasculitis. DWI showed normal. Sweany et al. (8) reported 3 recurrent cases (3.8%) of 78 PRES patients in a retrospective review, and was associated with sickle-cell disease with infection, antibody-positive autoimmune disease and allogeneic bone marrow transplantation with infection. Through the comparison of the clinical features in the 3 patients, they emphasized the importance of infection, multiple organ dysfunction syndrome, and endothelial injury in PRES. Although most occurrences of PRES are reversible, irreversible lesions can occur as a form of hemorrhage or infarction. In most cases of PRES, clinical symptoms and neuro images resolved with aggressive blood pressure management and removal of the causative factors. Immediate recognition and correction of a condition that provokes PRES is the best way to treat the disorder (1, 2).

Prior studies have demonstrated parenchymal hematoma or sulcal subarachnoid hemorrhage in 5-17% of patients with PRES (3, 10), but the mechanism behind hemorrhage in PRES is equally unclear (3). In our case, petechial hemorrhagic lesions with extensive vasogenic edema were developed in the

left occipital lobe, previously shown cytotoxic edema, and left parietal lobe at the recurrent attack. She was on steroid and cyclosporin treatment for the lupus nephritis and showed post-chemotherapy pancytopenia. Cyclosporin-induced immunosuppression and endothelial injury and pancytopenia induced by chemotherapy might be the cause of the recurrence and hemorrhagic lesions.

We present the first case of hemorrhagic transformation as a recurrent PRES in a patient with SLE who presented atypical radiologic features of PRES including diffusion restriction. In the management of PRES, medication of cyclosporin should be considered carefully especially in the case of having diffusion restriction within extensive vasogenic edema.

References

- 1. Hinchey J, Chaves C, Appignani B, et al. A reversible posterior leukoencephalopathy syndrome. N Engl J Med 1996;334:494-
- 2. Kinoshita T, Moritani T, Shrier DA, et al. Diffusion-weighted MR imaging of posterior reversible leukoencephalopathy syndrome: a pictorial essay. Clin Imaging 2003;27:307-315
- 3. McKinney AM, Short J, Truwit CL, et al. Posterior reversible encephalopathy syndrome: incidence of atypical regions of involvement and imaging findings. AJR Am J Roentgenol 2007;189:904-912
- 4. Magnano MD, Bush TM, Herrera I, Altman RD. Reversible posterior leukoencephalopathy in patients with systemic lupus erythematosus. Semin Arthritis Rheum 2006;35:396-402
- 5. Provenzale JM, Petrella JR, Cruz LC, Wong JC, Engelter S, Barboriak DP. Quantitative assessment of diffusion abnormalities in posterior reversible encephalopathy syndrome. AJNR Am J Neuroradiol 2001;22:1455-1461
- 6. Covarrubias DJ, Luetmer PH, Campeau NG. Posterior reversible encephalopathy syndrome: prognostic utility of quantitative diffusion-weighted MR images. AJNR Am J Neuroradiol 2002;23:1038-1048
- 7. Bartynski WS. Posterior reversible encephalopathy syndrome, part 2: controversies surrounding pathophysiology of vasogenic edema. AJNR Am J Neuroradiol 2008;29:1043-1049
- 8. Sweany JM, Bartynski WS, Boardman JF. "Recurrent" posterior reversible encephalopathy syndrome: report of 3 cases--pres can strike twice! J Comput Assist Tomogr 2007;31:
- 9. Thaipisuttikul I, Phanthumchinda K. Recurrent reversible posterior leukoencephalopathy in a patient with systemic lupus erythematosus. J Neurol 2005;252:230-231
- 10. Lee VH, Wijdicks EF, Manno EM, Rabinstein AA. Clinical spectrum of reversible posterior leukoencephalopathy syndrome. Arch Neurol 2008;65:205-210

전신성 홍반성 낭창 환자에서 재발한 가역적 후두부 뇌병증 증후군의 비가역적 출혈성 합병증

¹대구가톨릭대학교 의과대학 영상의학과 ²경북대학교병원 영상의학과 ³경북대학교 의학전문대학원 영상의학과

김호균1 · 이희중2.3 · 신경민3

대부분의 가역적 후두부 뇌병증 증후군 (PRES)는 가역적인 경과를 보이나 출혈 또는 경색을 동반한 비가역적 경과들도 보고되고 있다. 전신성 홍반성 낭창 (SLE)과 관련된 PRES는 고혈압이나 면역억제제와 관련이 있다. 저자들은 최초 PRES발병 시 확산강조영상에서 확산제한을 보인 부위에서, PRESS의 반복 발생 시 출혈성 변환을 보인 증례를 보고한다.

통신저자 : 이희중, (700-721) 대구시 중구 삼덕동 2가 52, 경북대학교 의학전문대학원 영상의학과 Tel. (053) 420-5390 Fax. (053) 422-2677 E-mail: leehuijoong@knu.ac.kr