http://dx.doi.org/10.13104/jksmrm.2013.17.4.312

#### Case Report

# **Perfusion MR Imaging of Seizure-related Cerebral Cortical Lesion: A Case Report**

### Hyemin Seo<sup>1</sup>, Dae Seob Choi<sup>1, 2</sup>, Hwa Seon Shin<sup>1</sup>, Seungnam Son<sup>3</sup>

<sup>1</sup>Department of Radiology, <sup>2</sup>Gyeongsang Institute of Health Science and <sup>3</sup>Department of Neurology, Gyeongsang National University School of Medicine, Jinju, Korea

When cerebral cortical hyperintensities on diffusion-weighted image are seen in patients with suspected acute stroke accompanying seizure, it is necessary to differentiate whether they are caused by infarction or seizure-related change. We report a case of seizure-related cortical hypertensities in a patient with suspected acute infarction. With perfusion MR imaging, we could differentiate from acute infarction.

Index words: Seizure · Cortical hyperintensities · Diffusion-weighted image (DWI) · Perfusion MR

#### INTRODUCTION

It has been reported that seizure-related hyperintense lesions can be demonstrated in the cerebral cortices on diffusion-weighted image (DWI). They are usually reversible but can become irreversible and permanent in severe or prolonged seizures (1, 2).

Acute infarction is the most common cause of the cerebral cortical hyperintensities on DWI. However, seizure-related change and encephalitis can also show cortical hyperintensities on DWI (1–3). Some patients with acute infarction show seizures in the clinical manifestations (4). Therefore, it is necessary to differentiate whether the DWI hyperintensities in the cerebral cortices are caused by infarction or seizurerelated change. Sometimes, it is not easy to differentiate between acute infarction and seizure-related

Corresponding author: Dae Seob Choi, M.D.

Department of Radiology, Gyeongsang National University Hospital, Gyeongsang National University School of Medicine, 90 Chilam-dong, Jinju 660-702, Korea.

Tel. 82-55-750-8211, Fax. 82-55-758-1568

E-mail: choids@gnu.ac.kr

lesions with only conventional imaging findings. We report a case of seizure-related cortical hyperintensities in a patient with suspected acute infarction. With perfusion MR imaging, it was possible to differentiate from infarction.

#### **CASE REPORT**

A 45-year-old male patient was presented with tonic-clonic seizure and left hemiparesis, 1 hour 30 minutes ago. On the neurologic examinations at admission, his mentality was drowsy. He had decreased motor function of his upper and lower limbs as grade II on the left side and had mild to moderate dysarthria. The NIH stroke score was eight. On the past medical history, 3.5 years ago, he suffered hypertensive intracerebral hemorrhage (ICH) and fully recovered without any neurologic sequelae. He has been managed with oral antihypertensive medication. According to the stroke imaging protocol of our institution, MR examination was performed with a 1.5T scanner (Avanto, Siemens, Germany). On MR, there was tissue loss due to previous ICH in the right temporoparietal lobes. DWI showed cortical hyperintensities in the right temporoparietal lobes adjacent to

<sup>•</sup> Received; November 16, 2013 • Revised; November 19, 2013

<sup>•</sup> Accepted; November 26, 2013

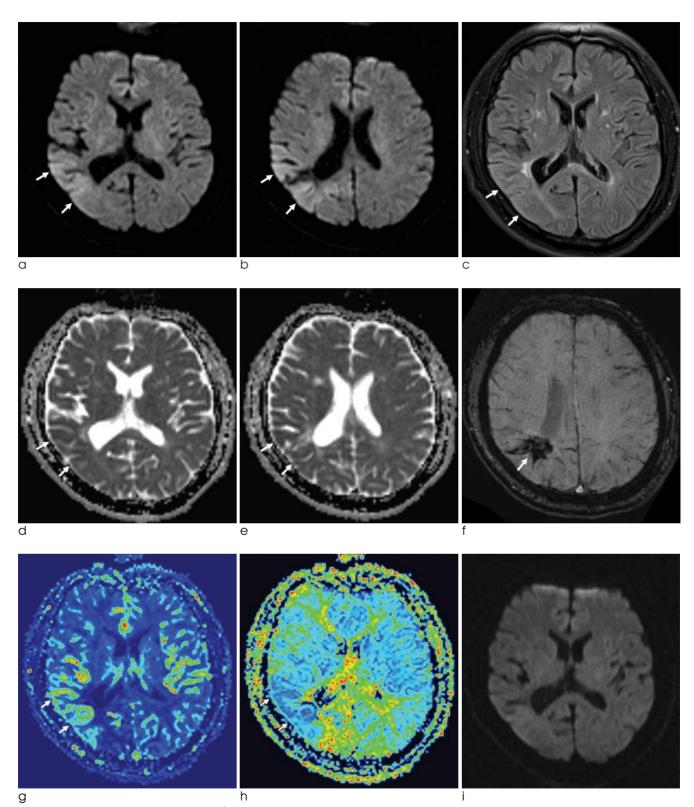

Fig. 1. A 45-year-old male patient with left hemiparesis and seizure.

Diffusion-weighted images (a, b) show hyperintense lesion in the right temporoparietal lobe cortices (arrows). On fluid-attenuated inversion recovery image (c), the lesion shows subtle hyperintensity (arrows). Apparent diffusion coefficient map images (d, e) show restricted water diffusion of the lesion (arrows). There is tissue loss due to old hemorrhage in the parietal lobe on susceptibilityweighted image (f) (arrow). Perfusion MR images show increased cerebral blood flow (g) and shortened mean transit time (h) in the corresponding area (arrows). On follow-up diffusion image 3 days later (i), the lesion has disappeared.

the hemorrhagic tissue loss. The lesions showed slightly decreased signal intensities on apparent diffusion coefficient (ADC) map images. On fluidattenuated inversion recovery (FLAIR) images, the lesions showed subtle hyperintensities. Dynamic susceptibility contrast MR perfusion images showed increased cerebral blood flow (CBF) and decreased mean transit time (MTT) of the lesions (Fig. 1). On contrast-enhanced MR angiography, there was no significant stenosis or occlusion in the neck and intracranial arteries. Electrocardiography was normal and cardiac echo was also normal without mild left ventricular dysfunction. There was no definite abnormality on electroencephalography. After the MR examination, his symptoms gradually improved. He fully recovered 24 hours later. Third day follow-up MR imaging showed complete resolution of the lesions. The patient was discharged the next day.

## **DISCUSSION**

Treatment of thrombolytic agent can be considered when DWI hyperintensities are seen in the cerebral cortices in patients with suspected acute infarction. Decision for thrombolytic therapy should be cautious because it may cause hemorrhage as a complication, which can be potentially harmful to the patients. According to the European Cooperative Acute Stroke Study II (ECASS II), 17% of the patients who received thrombolytic treatment were finally proven not to have suffered strokes (5). In cases of cerebral cortical hyperintensities on DWI, not only acute infarction, but also seizure-related lesions, encephalitis, hypoxicischemic encephalopathy (HIE), and hypoglycemic encephalopathy should be included in the differential diagnosis (1-3, 6). Encephalitis can usually be diagnosed by cerebral spinal fluid (CSF) study. Considering symmetric distributions of the lesions and clinical history and blood glucose level of the patients, it is not difficult to diagnose HIE and hypoglycemic encephalopathy.

Seizures can be associated in patients with acute stroke (4). Patients with seizure can also be associated with focal neurologic deficits such as aphasia or hemiparesis, which can mimic stroke (7). Therefore, when DWI hyperintensities in the cerebral cortices are

seen in patients with suspected stroke accompanying seizure, it is necessary to differentiate whether they are caused by infarction or seizure-related change. If they are caused by seizure-related change, thrombolytic treatment is not indicated. With only the conventional imaging findings, it is not easy to differentiate between acute infarction and seizure-related lesions.

In the present case, with perfusion MR imaging, we could differentiate seizure-related change from acute infarction in a patient with suspected stroke accompanying seizure. According to a report which was evaluated with single photon emission computed tomography and perfusion MR imaging in seizure patients, CBF and MTT of the lesions were increased and shortened, respectively in the ictal and postictal periods (8). Acute infarction usually shows decreased CBF and delayed MTT and time to peak (TTP), respectively (9).

In summary, in our patient with suspected acute infarction, seizure-related cortical hypertensities could be differentiated from infarction with perfusion MR imaging.

#### References

- 1. Cianfoni A, Caulo M, Cerase A, et al. Seizure-induced brain lesions: a wide spectrum of variably reversible MRI abnormalities. Eur J Radiol 2013;82:1964-1972
- 2. Kim JA, Chung JI, Yoon PH, et al. Transient MR signal changes in patients with generalized tonicoclonic seizure or status epilepticus: periictal diffusion-weighted imaging. AJNR Am J Neuroradiol 2001;22:1149-1160
- 3. Kiroğlu Y, Calli C, Yunten N, et al. Diffusion-weighted MR imaging of viral encephalitis. Neuroradiology 2006;48:875-880
- 4. Reith J, Jørgensen HS, Nakayama H, Raaschou HO, Olsen TS. Seizures in acute stroke: predictors and prognostic significance. The Copenhagen Stroke Study. Stroke 1997;28:1585-1589
- 5. The Multicenter Acute Stroke Trial-Europe Study Group. Thrombolytic therapy with streptokinase in acute ischemic stroke. N Engl J Med 1996;335:145-150
- 6. Gutierrez LG, Rovira A, Portela LA, Leite Cda C, Lucato LT. CT and MR in non-neonatal hypoxic-ischemic encephalopathy: radiological findings with pathophysiological correlations. Neuroradiology 2010;52:949-976
- 7. Masterson K, Vargas MI, Delavelle J. Postictal deficit mimicking stroke: role of perfusion CT. J Neuroradiol 2009;36:48-51
- 8. Szabo K, Poepel A, Pohlmann-Eden B, et al. Diffusion-weighted and perfusion MRI demonstrates parenchymal changes in complex partial status epilepticus. Brain 2005;128:1369-1376
- 9. Hochberg AR, Young GS. Cerebral perfusion imaging. Semin Neurol 2012:32:454-465

대한자기공명의과학회지 17:312-315(2013)

# 발작에 의한 대뇌피질 병변의 관류 MR영상: 증례 보고

1경상대학교 의학전문대학원 영상의학교실 <sup>2</sup>경상대학교 의학전문대학원 건강과학연구원 <sup>3</sup>경상대학교 의학전문대학원 신경과학교실

서혜민¹ · 최대섭¹ · 신화선¹ · 손승남³

발작을 동반한 급성 뇌경색이 의심되는 환자에서 대뇌피질에 고신호 강도의 병변이 확산강조영상에서 보일 때 뇌경 색에 의한 병변인지 발작에 동반된 이차적 병변인지 구분하는 것은 혈전용해제의 치료방침과 관련하여 대단히 중요하 다. 발작을 동반한 뇌경색이 의심되는 환자에서 관류 MR영상을 이용하여 뇌경색과 감별이 가능하였던 발작에 동반된 대뇌피질의 고신호 강도를 보였던 1예를 보고하고자 한다.

통신저자: 최대섭. (660-702) 경남 진주시 칠암동 90. 경상대학교병원 영상의학과 Tel. (055) 750-8211, Fax. (055) 758-1568, E-mail: choids@gnu.ac.kr