

Atrial Septal Defect Closure: Comparison of Vertical Axillary Minithoracotomy and Median Sternotomy

Huseyin Hakan Poyrazoglu, M.D.¹, Mustafa Kemal Avsar, M.D.¹, Şerafettin Demir, M.D.²,
Zeynep Karakaya, M.D.², Tayfun Güler, M.D.³, Funda Tor, M.D.⁴

Background: This study aims to evaluate whether or not the method of right vertical axillary minithoracotomy (RVAM) is preferable to and as reliable as conventional sternotomy surgery, and also assesses its cosmetic results. **Methods:** Thirty-three patients (7 males, 26 females) with atrial septal defect were admitted to the Cardiovascular Surgery Clinic of Cukurova University from December 2005 until January 2010. The patients' ages ranged from 3 to 22. Patients who underwent vertical axillary minithoracotomy were assigned to group I, and those undergoing conventional sternotomy, to group II. Group I and group II were compared with regard to the pre-operative, perioperative and postoperative variables. Group I included 12 females and 4 males with an average age of 16.5 ± 9.7 . Group II comprised 14 female and 3 male patients with an average age of 18.5 ± 9.8 showing similar features and pathologies. The cases were in Class I-II according to the New York Heart Association (NYHA) Classification, and patients with other cardiac and systemic problems were not included in the study. The ratio of the systemic blood flow to the pulmonary blood flow (Qp/Qs) was 1.8 ± 0.2 . The average pulmonary artery pressure was 35 ± 10 mmHg. Following the diagnosis, performing elective surgery was planned. **Results:** No significant difference was detected in the average time of the patients' extraportal circulation, cross-clamp and surgery ($p > 0.05$). In the early postoperative period of the cases, the duration of mechanical ventilator support, the drainage volume in the first 24 hours, and the hospitalization time in the intensive care unit were similar ($p > 0.05$). Postoperative pains were evaluated together with narcotic analgesics taken intravenously or orally. While 7 cases (43.7%) in group I needed postoperative analgesics, 12 cases (70.6%) in group II needed them. No mortality or major morbidity has occurred in the patients. The incision style and sizes in all of the patients undergoing RVAM were preserved as they were at the beginning. Furthermore, the patients of group I were mobilized more quickly than the patients of group II. The patients of group I were quite pleased with the psychological and cosmetic results. No residual defects have been found in the early postoperative period and after the end of the follow-up periods. All of the patients achieved functional capacity per NYHA. No deformation of breast growth has been detected during 18 months of follow-up for the group I patients, who underwent RVAM. **Conclusion:** To conclude, the repair of atrial septal defect by RVAM, apart from the limited working zone for the surgeon in these pathologies as compared to sternotomy may be considered in terms of the outcomes, and early and late complications. And this has accounted for less need of analgesics and better cosmetic results in recent years.

Key words: 1. Minithoracotomy
2. Sternotomy
3. Atrial heart septal defects

¹Department of Cardiovascular Surgery, Taksim Germany Hospital, ²Department of Cardiology, Adana State Hospital, ³Department of Anesthesia, Taksim German Hospital, ⁴Department of Cardiovascular Surgery, Adana Public Hospital

Received: December 3, 2012, Revised: January 26, 2013, Accepted: March 29, 2013

Corresponding author: Şerafettin Demir, Department of Cardiology, Adana State Hospital, 01270, Adana, Turkey

(Tel) 90-533-627-1991 (Fax) 90-533-627-1991 (E-mail) demirkardiyoloji@hotmail.com

© The Korean Society for Thoracic and Cardiovascular Surgery. 2013. All right reserved.

© This is an open access article distributed under the terms of the Creative Commons Attribution Non-Commercial License (<http://creativecommons.org/licenses/by-nc/3.0>) which permits unrestricted non-commercial use, distribution, and reproduction in any medium, provided the original work is properly cited.

INTRODUCTION

Atrial septal defect (ASD) closure presents a normal life expectancy and quality of life to children and young adults [1]. Median sternotomy is the surgery technique applied in the treatment of congenital lesions. However, this method causes trouble due to poor cosmetic results and sternotomy-related complications. Minimally invasive interventions have been preferred in recent years [2-6] in children and young adults, particularly females. In the postoperative period of minimally invasive interventions, less pain is observed and the hospitalization period is shorter [3,7]. The purpose of our study is to evaluate whether or not the right vertical axillary minithoracotomy (RVAM) technique is preferable to conventional sternotomy surgery in 33 patients who presented to our institution with secundum ASD. We also evaluated the consistency of results and the quality of cosmetic outcomes.

METHODS

Thirty-three patients (7 males, 26 females) with ASD were admitted to the Cardiovascular Surgery Clinic of Cukurova University from December 2005 until January 2010. The patients' ages ranged from 3 to 22. Surgery was performed with vertical axillary minithoracotomy for the patients in group I and it was performed with conventional sternotomy for those in group II. Undergoing different operations with different approaches, the group I and group II patients were compared with regard to preoperative, peroperative, and postoperative variables. Group I included 12 females and 4 males with an average age of 16.5 ± 9.7 . Group II comprised 14 female and 3 male patients at an average age of 18.5 ± 9.8 showing similar features and pathologies. The cases were in Class I-II according to the New York Heart Association (NYHA) Classification and patients with other cardiac and systemic problems were not included in the study. The ratio of the systemic blood flow to the pulmonary blood flow was (Qp/Qs) 1.8 ± 0.2 . The average rate of pulmonary artery pressure was 35 ± 10 mmHg. Following the diagnosis, surgery was planned under elective conditions. All of the patients and their relatives were informed about the probability of median sternotomy as needed during the operation, and they signed

Table 1. Demographic features of the patients undergoing surgery for atrial septal defect

	Average age	Female/male
Group I	16.5 ± 9.7	12/4
Group II	18.5 ± 9.8	14/3

their consent prior to the surgery. All of the patients of both of groups were prepared for the surgery with the same anaesthetic evaluation and application (such as electrocardiography and monitoring of arterial blood pressure, monitoring of the left and right cardiac cavities' pressures with a Swan-Ganze catheter, and urinary follow-up with a Foley catheter). Factors such as age, gender, and the presence of other diseases not only constituted the preoperative variables (Table 1) but also affected the decision of the surgeon about whether or not to apply a minimally invasive intervention through a limited incision. In selecting the patients, the hematologic values, the presence of other diseases, and the eligibility of the physical structure for an easy RVAM application were concerned. Patients with the Fossa ovalis type of ASD were included in group I. Within our study, the patients of the group I underwent the surgery via RVAM and direct aortic canulation while the group II patients underwent surgery by conventional sternotomy. Extracorporeal circulation (ECC) was started once activated clotting time exceeded 400 seconds after the canulation for all the patients. Arterial canulation through the ascending aorta, bicaval venous canulation, and right upper pulmonary vein canulation were applied to all of the patients. Aortic arterial canulation, bicaval venous canulation, and right upper pulmonary vein canulation were performed with standard manipulations through the limited minithoracotomy. Except for the thoracic retractor for RVAM, the same materials were used in the ECC and surgery for all of the cases. For the myocardial protection of the patients of both groups, systemic mild hypothermia at 32°C , cold blood cardioplegia, and outer cold saline administration were applied. After more or less equalizing all of the preoperative parameters, the patients of both groups had surgery through the sternal incision or minithoracotomy with suitable surgery techniques for their existing cardiac lesions. A limited length RVAM (range, 8 to 15 cm) was applied in group I and median sternotomy in-



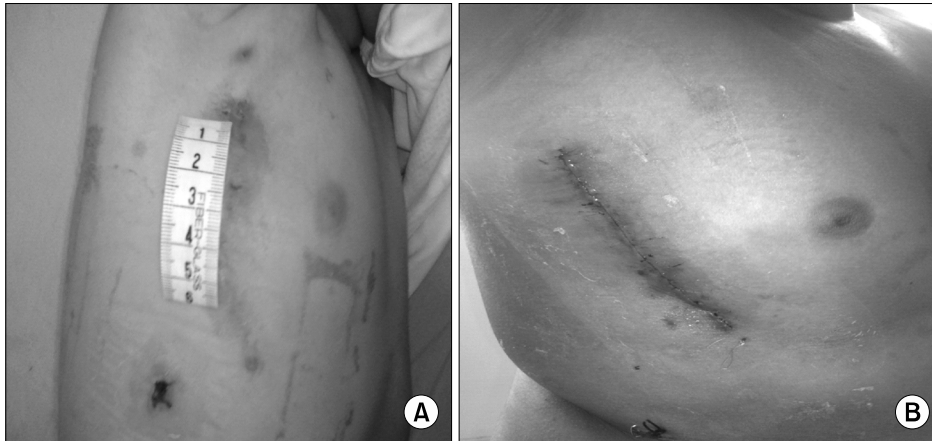

Fig. 1. (A, B) The postoperative image of a patient undergoing the right vertical axillary minithoracotomy.

Table 2. Features of the patients undergoing surgery for ASD

Variable	Value
ASD type	
Fossa ovalis	11
Posterior inferior	14
Sinus venosus	8
Qp/Qs	1.8±0.2
Average PAP (mmHg)	35±10
Surgeric repair	
Direct closure	10
Patched closure	23

Qp/Qs: the ratio of the systemic blood flow to the pulmonary blood flow.

ASD, atrial septal defect; PAP, pulmonary artery pressure.

cisions were used for all of the patients of group II. The RVAM incision was placed at the fourth or fifth intercostal spaces (Fig. 1). In both of the groups, standard cannulation methods were applied for the ECC. Within this study, ECC time, cross clamp (CC) time and duration of surgery were considered the perioperative variables (Table 2). The postoperative variables were the mechanical ventilation times, hospitalization time in the intensive care unit (ICU), overall hospitalization time, mediastinal drainage volume in the first 24 hours, and volumes of transfused blood and blood products (Table 3). The ECC time, CC time, duration of surgery, and mechanical ventilation time were measured in minutes, the postoperative ICU hospitalization time was measured in hours, the inpatient time was measured in days, the mediastinal drainage volume in mL/m²/day (in the first 24 hours),

and volume of transfused blood and blood products in mL/m². In the statistical analysis, for the comparison of variables complying with the normal distribution, the Student t-test and chi-square test were applied, and to compare variables without a normal distribution, the Mann-Whitney U and Fisher's exact tests were used. Values± were given as the average standard error. Values with p<0.05 were accepted as statistically significant.

RESULTS

In comparing the average duration of the patients' ECC, their CC of time, and the duration of the surgery (p>0.05), no significant difference was detected between the two groups. In the early postoperative period of the cases, the duration of mechanical ventilator support, the drainage amount in the first 24 hours, and the hospitalization time in the intensive care unit were similar in the two groups (p>0.05). The dosages of analgesics used were determined according to the need of the patients. Postoperative pain was evaluated together with narcotic analgesics taken intravenously or orally. While 7 cases (43.7%) in group I needed postoperative analgesics, 12 cases (70.6%) in group II needed them. The first 24 hours of postoperative follow-up of the cases is shown in Table 2. No mortality or major morbidity was found in the patients. The incision style and sizes in all of the patients undergoing RVAM were preserved as they were at the beginning. No residual defects were found in the early postoperative period and at the end of the follow-up period. All

Table 3. Perioperative and postoperative variables

	Mean CC time (min)	Mean CPB time (min)	Mean operation time (min)	Mean ICU time (hr)	Mean hospitalization duration (day)	Mean mechanical ventilation time (min)	Mean drainage in first 24 hours (mcc/m ²)	Mean transfusion of blood and blood products (mL/m ²)	Analgesia requirement (%)
Group I	11.3±1.3	17.3±2.8	168±17.5	23±2.5	5.4±1.4	135±49	135±49	189±52	43.7
Group II	10.8±1.2	16.9±2.6	150±12.8	24±3.2	7.7±1.8	144±15.3	143±31	177±72	70.6
p-value	NS	NS	0.078	NS	NS	NS	NS	NS	<0.05

CC, cross clamp; CPB, cardiopulmonary bypass; ICU, intensive care unit; NS, non-specific.

of the patients achieved a functional capacity as per NYHA. No deformation of breast growth was detected at 18 months' follow-up for the group I patients, who underwent RVAM.

DISCUSSION

Median sternotomy has been the gold standard in the repair of congenital cardiac defects since Gibbon closed an ostium secundum type ASD in 1953 [8]. However, the use of minimally invasive operations in the treatment of children and non-complicated young adults has been growing, and this technique has become the preferred method for the pediatric population and young adults.

In terms of cosmetic results, RVAM is superior to median sternotomy and right posterolateral thoracotomy [9]. In the repair of small cardiac congenital defects like ASD, drawbacks of median sternotomy include the length of the incision in the median sternotomy, postoperative pain, non-ideal cosmetic results, and possible complications of the sternotomy (mediastinitis, osteomyelitis, etc.) [10]. The major advantage of minimally invasive cardiac surgery is avoiding sternotomy. Lancaster et al. [11] reported that the surgical scar was larger than the patient or surgeon expected in 58% of median sternotomy patients who were followed at 1 and 5 months postoperatively. Experience with minimally invasive thoracic and cardiac surgery has shown that the surgical method has more reliable outcomes, minimizes surgical complications, provides rapid and functional healing, shortens the hospitalization time, and accordingly reduces the cost. Within these series, morbidity and mortality have not been observed. Outcomes have been almost perfect [11].

Most surgeons have preferred anterolateral thoracotomy in the closure of ASD [12]. The advantage of this approach is

the field of vision. Its disadvantage is the dissection of large muscle zones and soft tissues, and accordingly, it may cause the deformation of muscles, decrease in the sensitivity of papilla, poor development of the breast and pectoral muscles and cosmetic problems [13].

There are certain advantages and disadvantages of the use of RVAM as the incision for a minimally invasive approach as compared to the application of ministernotomy or subxiphoid approaches within our study. Either the ministernotomy or subxiphoid approach provides direct access to the heart from front, which is the angle from which surgeons most often approach the heart. RVAM approaches the heart from a different point of view, and all of the anatomic structures in the mediastinum are perceived in a different orientation. However, the difference in orientation can be coped with after having only a bit of experience. As compared to the incisions that allow for front access to the mediastinum, one of the other advantages is the lower possibility of adhesion between the reverse side of the sternum and mediastinal structures in subsequent mediastinal surgeries. ECC times and CC times showed no detectable differences between the two groups that we included in our study because the same techniques were applied in the repair of existing pathology except for location of the incision. Because of the fact that these cardiac defects were applied with minithoracotomy from a restricted space, surgery may last longer in the minithoracotomy [14]. The study by Liu et al. [14] has demonstrated that the duration of surgery of the patients whose ASD is closed with minithoracotomy is longer, but their hospitalization time is shorter. Even though it was not a statistically significant difference in the minithoracotomy cases when we compared with conventional sternotomy, the duration of surgery was found to be longer time and no need

arose for additional interventions. Similarly, in comparing the two operation types, no difference in the intensive care unit hospitalization time, drainage volume, or blood transfusion volume was detected. If and when the appropriate intercostal space is used during the RVAM (typically intercostal space 4 or 5), the access to the aorta and the cannulation of the aorta is easily ensured. In case a higher or lower intercostal space were needed, the angle of vision can be enlarged by separating the rib in the middle from the costochondral joint. The cannulation of the aorta from the minithoracotomy incision can prevent the need for another incision and additional complications that may stem from the femoral artery. By applying aorta-bicaval cannulation, we have avoided femoral artery and vein cannulation in such cases. This has not caused any restrictions in the working field or visual field. Mishra et al. [15] reported that, in their experience, this method provides maximum security and requires less drainage, a lower transfusion volume, and less re-exploration and stated that it shortens the intensive care unit stay and offers early recovery as well. In case of before having a thoracic surgery operation, in which the right hemithorax adhesion has developed, the access to the mediastinum and the cannulation from this point through mini thoracotomy are quite challenging. Therefore, in selecting the cases, patients should be examined thoroughly for these anatomic changes and a plan for surgery should be arranged in accordance with these changes.

One of the most feared and serious complications in conventional median sternotomy is an infection of the sternum. A particularly deep sternum infection produces mediastinitis, which causes a high rate of morbidity and mortality [16]. On the other hand, in a minimally invasive intervention, the incidence of postoperative mediastinitis is quite low and scar site pain is minimized. No incisional or pleural infections were found in the patients undergoing sternotomy or thoracotomy in our study. In spite of the fact that greater pleural pain is expected with thoracotomy, Salzer et al. [17] noted that post-thoracotomy costal fractures do not cause the deformation of costovertebral joints or the exacerbation of chest drainage. In our study, resection and division of the rib were not needed. Due to the small incision, 1-2 pericostal sutures have been adequate to stabilize the thoracic wall. In the 70.6% of the cases with a RVAM, analgesics were not need-

ed, and as compared to sternotomy cases, the use of analgesics was significantly lower ($p < 0.05$). Because we preserved the latissimus dorsi and serratus anterior muscles, our patients did not experience any pain or limitation in arm movement. Furthermore, the thoracotomy patients did not face any restrictions in their position when lying down or in their daily activities (such as riding in a car or lifting a weight). In comparison with right posterolateral thoracotomy, Baeza and Foster [18], who applied the right vertical axillary thoracotomy for the first time, have revealed that this technique has functional and cosmetic advantages.

To conclude, repair of ASD with RVAM technique, apart from the limited working zone for the surgeon as compared to sternotomy, has a number of advantages including the reliability of surgical outcomes, similar early and late complications, less need for analgesics, and better cosmetic results years later. Additionally, when thinking an early recovery and avoiding sternum immobilization and sternum infections, we are of the opinion that RVAM is a reliable alternative to sternotomy.

CONFLICT OF INTEREST

No potential conflict of interest relevant to this article was reported.

REFERENCES

1. Park PW, Roh JR, Kim CW, Suh KP, Lee Y. *Secundum type atrial septal defect*. Korean J Thorac Cardiovasc Surg 1981;14:241-6.
2. Burke RP. *Minimally invasive techniques for congenital heart surgery*. Semin Thorac Cardiovasc Surg 1997;9:337-44.
3. Massetti M, Babatasi G, Rossi A, et al. *Operation for atrial septal defect through a right anterolateral thoracotomy: current outcome*. Ann Thorac Surg 1996;62:1100-3.
4. Rosengart TK, Stark JF. *Repair of atrial septal defect through a right thoracotomy*. Ann Thorac Surg 1993;55:1138-40.
5. Cremer JT, Boning A, Anssar MB, et al. *Different approaches for minimally invasive closure of atrial septal defects*. Ann Thorac Surg 1999;67:1648-52.
6. Black MD, Freedom RM. *Minimally invasive repair of atrial septal defects*. Ann Thorac Surg 1998;65:765-7.
7. Chang CH, Lin PJ, Chu JJ, et al. *Surgical closure of atrial septal defect: minimally invasive cardiac surgery or median*

- sternotomy?* Surg Endosc 1998;12:820-4.
8. Abdel-Rahman U, Wimmer-Greinecker G, Matheis G, et al. *Correction of simple congenital heart defects in infants and children through a minithoracotomy.* Ann Thorac Surg 2001;72:1645-9.
 9. Yang X, Wang D, Wu Q. *Repair of atrial septal defect through a minimal right vertical infra-axillary thoracotomy in a beating heart.* Ann Thorac Surg 2001;71:2053-4.
 10. Nicholson IA, Bichell DP, Bacha EA, del Nido PJ. *Minimal sternotomy approach for congenital heart operations.* Ann Thorac Surg 2001;71:469-72.
 11. Lancaster LL, Mavroudis C, Rees AH, Slater AD, Ganzel BL, Gray LA Jr. *Surgical approach to atrial septal defect in the female. Right thoracotomy versus sternotomy.* Am Surg 1990;56:218-21.
 12. Grinda JM, Folliguet TA, Dervanian P, Mace L, Legault B, Neveux JY. *Right anterolateral thoracotomy for repair of atrial septal defect.* Ann Thorac Surg 1996;62:175-8.
 13. Cherup LL, Siewers RD, Futrell JW. *Breast and pectoral muscle maldevelopment after anterolateral and posterolateral thoracotomies in children.* Ann Thorac Surg 1986;41:492-7.
 14. Liu YL, Zhang HJ, Sun HS, Li SJ, Su JW, Yu CT. *Correction of cardiac defects through a right thoracotomy in children.* J Thorac Cardiovasc Surg 1998;116:359-61.
 15. Mishra YK, Malhotra R, Mehta Y, Sharma KK, Kasliwal RR, Trehan N. *Minimally invasive mitral valve surgery through right anterolateral minithoracotomy.* Ann Thorac Surg 1999;68:1520-4.
 16. Kluytmans JA, Mouton JW, Ijzerman EP, et al. *Nasal carriage of Staphylococcus aureus as a major risk factor for wound infections after cardiac surgery.* J Infect Dis 1995; 171:216-9.
 17. Salzer GM, Klingler P, Klingler A, Unger A. *Pain treatment after thoracotomy: is it a special problem?* Ann Thorac Surg 1997;63:1411-4.
 18. Baeza OR, Foster ED. *Vertical axillary thoracotomy: a functional and cosmetically appealing incision.* Ann Thorac Surg 1976;22:287-8.