J Korean Neurosurg Soc 53: 129-131, 2013

Copyright © 2013 The Korean Neurosurgical Society

Case Report

An Unusual Cervical Spinal Meningioma in a Child

Hyok-Rae Cho, M.D.,¹ Jong-Koo Lee, M.D.,² Ae-Lan Paik, M.D.,³ Woo-Young Jang, M.D.¹ Departments of Neurosurgery,¹ Radiology,² Pathology,³ Pohang St. Mary's Hospital, Pohang, Korea

The incidence of spinal meningioma is very rare in children. A 14-year-old girl presented with right arm weakness, gait disturbance, and urinary incontinence. Cervical magnetic resonance imaging revealed an intradural extramedullary tumor dorsal to the spinal cord in the level of C1. The tumor was totally removed despite the severe cord compression. Meningotheliomatous meningioma was diagnosed after histological examination.

Key Words : Spinal meningioma.

INTRODUCTION

Spinal meningioma, like intracranial meningioma, is extremely rare in children. Meningiomas, unlike the case of the adult population, account for less than 5% of intradural extramedullary spinal cord tumors^{3,12)}. Tumor locations also differ from those seen in adults. These rare lesions tend to occur in the cervical or thoracic region in children¹⁰⁾. The recognition and complete excision of these tumors are very important in view of their benign nature and complete curability. With a review of the literature, we present a rare case of a 14-year-old girl with cervical spinal meningioma.

CASE REPORT

A 14-year-old girl was admitted to our hospital in May 2012 due to right arm weakness and gait disturbance lasting for 2 weeks. She had also urinary incontinence. On general appearance, this patient looked healthy. Her neurological examination revealed right hemiparesis (Grade 2-3/4) that was more severe in the upper extremity than the lower and in the distal region than the proximal. The right biceps reflex, knee jerk, and ankle jerk were hyperactive. The Babinski sign was not found. There was no discernible sensory level.

A magnetic resonance imaging (MRI) revealed an intradural extramedullary mass that was an isointense lesion on T1- and a slightly hyperintense on T2-weighted images, dorsal to the spinal cord in the level of C1. Spinal meningioma showed an intense enhancement on MRI after gadolinium administration (Fig. 1).

Surgery was performed in the prone position. A rigid head holder, such as the skeletal fixation device, was used to secure the head in a neutral position. A laminectomy was performed with Kerrison punch at the C1 level. The dura mater was not tense. The operation was performed using a microsurgical technique. The dura was then opened straightly in the midline. A yellowish, hard tumor of oval shape was found immediately. The tumor was found to be intradural-extramedullary (Fig. 2). The thinned cervical cord was displaced laterally by the tumor. First, the central decompression of the tumor was done with the use of the ultrasonic surgical aspirator. The well-circumscribed, encapsulated tumor was separated easily from the surrounding tissue, allowing total excision. During the dissection, a major intradural vessel did not adhere to the tumor. After the tumor removal, hemostasis was obtained with warm saline irrigation and avitene hemostatic collagen. The dura was then closed primarily in a watertight fashion. The wounds were closed without tension.

Postoperatively, the patient received systemic dexamethasone. Over the few days, her motor strength was markedly improved. The postoperative magnetic resonance study was done 2 days after the surgery (Fig. 3). Her neurological function had completely returned to its normal level at the time of discharge, 3 weeks after the surgery.

The histology examination of the tumor revealed that it was a meningotheliomatous meningioma. Individual tumor cells had

Address for reprints : Hyok-Rae Cho, M.D.
Department of Neuroeurgeny, Pohang St. Mar

Received : July 5, 2012 • Revised : November 13, 2012 • Accepted : February 4, 2013

Department of Neurosurgery, Pohang St. Mary's Hospital, 17 Daejamdong-gil, Nam-gu, Pohang 790-825, Korea Tel : +82-54-289-4577, Fax : +82-54-275-1991, E-mail : drchr@hanmail.net

[•] This is an Open Access article distributed under the terms of the Creative Commons Attribution Non-Commercial License (http://creativecommons.org/licenses/by-nc/3.0) which permits unrestricted non-commercial use, distribution, and reproduction in any medium, provided the original work is properly cited.

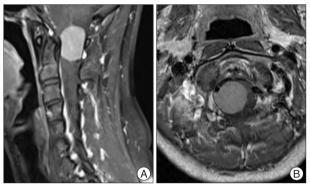

Fig. 1. Preoperative midsagittal (A) and axial (B) T1-weighted magnetic resonance images obtained after gadolinium administration, demonstrating a well enhanced intradural extramedullary tumor posterior to the cervical spinal cord.

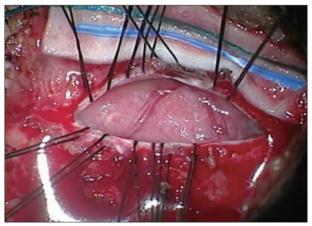

Fig. 2. Intraoperative photography shows meningioma impinges on the cervical spinal cord.

indistinct cytoplasmic boundaries and nuclear clearing, cellular whorls, and psammoma body were noticed (Fig. 4).

DISCUSSION

In children, tumors of the spinal canal constitute a smaller proportion (5 to 10%) of tumors of the central nervous system than in adults. The various types of tumors that occur in children also differ from those seen in adults¹¹⁾. There has not been much study on the pediatric spinal meningioma series. Meningioma of the brain is also very rare in children younger than 16 years old, with an incidence as low as 2.19% of whole-brain tumors. The ratio of intracranial to intraspinal tumors in children is approximately 20 : 1; thus, intraspinal meningioma in childhood is extremely rare⁹.

These rare lesions tend to occur in the cervical or thoracic region in children. Meningioma occurrence in the lumbosacral area is the least common but not unheard of. Spinal meningioma may occur not only in the intradural, extramedullary space (83%) but also in the extradural space (14%) and intradural, intramedullary space $(3\%)^{10}$.

Compared to children, adult spinal meningioma commonly

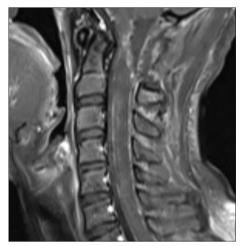

Fig. 3. Postoperative magnetic resonance imaging 2 days after operation shows total resection of tumor.

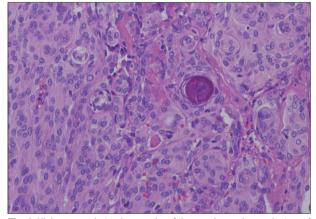

Fig. 4. High-power photomicrography of the specimen shows clusters of meningothelial cells with indistinct cytoplasmic boundaries, nuclear clearing, cellular whorls and psammoma body (H&E, ×400).

occurs in middle aged women in the form of a benign lesion. It accounts for approximately 25-46% of spinal tumors. The most frequent location of spinal meningioma is the thoracic region in the intradural-extramedullary spaces²).

The patient presented here is a 14-year-old girl with upper cervical intradural extramedullary meningioma. Dermoids, epidermoids, nerve sheath tumors, and diffuse leptomeningeal tumors were also considerated to be a diagnostic candidate for the intradural extramedullary tumors before surgery.

Cervical kyphosis does not commonly develop after cervical laminectomy. Nonetheless, postlaminectomy deformities are most common in pediatric patients with an immature skeletal system, but are also more common in young adults (<25 years of age) than older adults.

The risk of postlaminectomy kyphosis should be always considered before approaching tumors in the spinal canal for resection, especially in higher-risk patients such as children and young adults. Multiple risk factors are associated with cervical spine deformity after laminectomy, including age, the extent of laminectomy and facetectomy, the number of laminae removed, the location of laminectomy (upper, middle, or lower cervical spine), the preoperative loss of lordosis, the pathological condition in the intramedullary spinal cord, and the radiation treatment in the spine¹).

To decrease the risk of postlaminectomy kyphosis in our case, efforts were made to leave the facets intact and preserve the facet capsules when performing the muscle detachment. Only onelevel laminectomy was only performed.

Spinal meningioma arises from cap cells of the arachnoid membrane and originates in proximity to nerve root, accounting for its predominantly lateral location^{2,8)}. In our case, the tumor originated from an upper dorsal cervical rootlet. Reports on pediatric spinal meningioma that mention histology indicate psammomatous and meningotheliomatous patterns as well as malignant meningioma^{4,6,7)}. The hallmark of psammomatous meningioma is the presence of a cellular whorl growth pattern with central psammoma bodies. Meningotheliomatous meningiomas, also known as syncytial meningiomas, are characterized by large nucleoli surrounded by polygonal cytoplasmic borders. Intranuclear cytoplasmic inclusions or whorl formations may appear as well. Increased cellularity and the presence of mitotic figures push the diagnosis to one of malignancies¹⁰. Histologically, our patient's tumor was a meningotheliomatous meningioma with increased cellularity and rare mitoses.

Advances in radiological and surgical techniques such as computed tomography (CT), MRI, intraoperative ultrasound, evoked responses, ultrasonic aspirators, and lasers have contributed to better clinical results. The best treatment for meningioma is surgery. The goal of surgery must be total resection. The gross total removal is possible in most cases. However, there is frequently significant spinal cord compression. When the tumor is ventral to the cord and calcified, surgery becomes more hazardous and may damage the cord⁷). Excessive manipulation of the cord should be avoided during resection. Usually the prognosis of these tumors is good when they are completely resected, showing the need for early diagnosis and timely intervention.

However, meningioma may recur, especially as a result of incomplete resection. In children, meningioma tends to grow rapidly and undergoes malignant changes⁹⁾. There are few long-term studies that examine the recurrence rate in both adult and children. Recurrences range from 1.3% to 32%²⁾. Klekamp and Samii⁵⁾ demonstrated that partial tumor removal, arachnoid scarring, primary dural suture, surgery on a recurrent meningioma, and male sex are significant risk factors for a clinical recurrence.

CONCLUSION

Because the tumor of our patient was diagnosed early and removed completely, the rapid recovery of neurologic deficit could be achieved. The operation was successful. Since the recurrence rate in pediatric spinal meningioma is not low, we need to conduct a long-term follow-up study to determine whether a tumor recurs.

References

- Fassett DR, Clark R, Brockmeyer DL, Schmidt MH : Cervical spine deformity associated with resection of spinal cord tumors. Neurosurg Focus 20 : E2, 2006
- Gezen F, Kahraman S, Canakci Z, Bedük A : Review of 36 cases of spinal cord meningioma. Spine (Phila Pa 1976) 25 : 727-731, 2000
- Jallo GI, Kothbauer KF, Epstein FJ : Intraspinal tumors in infants and children in Winn HR (ed) : YOUMANS Neurological Surgery, ed 5. Philadelphia : Saunders, 2004, Vol 3, pp3707-3716
- Kaya U, Ozden B, Turantan MI, Aydin Y, Barlas O : Spinal epidural meningioma in childhood : a case report. Neurosurgery 10 (6 Pt 1) : 746-747, 1982
- Klekamp J, Samii M : Surgical results of spinal meningiomas. Acta Neurochir Suppl 65 : 77-81, 1996
- Liu HC, De Armond SJ, Edwards MS : An unusual spinal meningioma in a child : case report. Neurosurgery 17 : 313-316, 1985
- Naderi S, Yilmaz M, Canda T, Acar U : Ossified thoracic spinal meningioma in childhood : a case report and review of the literature. Clin Neurol Neurosurg 103 : 247-249, 2001
- Schwartz TH, McCormick PC : Spinal cord tumors in adults in Winn HR (ed) : YOUMANS Neurological Surgery, ed 5. Philadelphia : Saunders, 2004, Vol 4, pp4817-4834
- Watanabe M, Chiba K, Matsumoto M, Maruiwa H, Fujimura Y, Toyama Y : Infantile spinal cord meningioma. Case illustration. J Neurosurg 94 (2 Suppl) : 334, 2001
- Wellons JC, Oackes WJ: Pediatric intradural and extramedullary spinal cord tumors in Beger MS, Prados MD (eds): Textbook of NEURO-ONCOLOGY. Philadelphia: Elsevier Saunders, 2005, pp794-800
- Yamamoto Y, Raffel C: Intraspinal extramedullary neoplasms in Albright AL, Pollack IF, Adelson PD (eds): Operative techniques in pediatric neurosurgery. New York : Thieme Medical Publishers, 2001, pp183-192
- Yamamoto Y, Raffel C : Spinal extradural neoplasms and intradural extramedullary neoplasms in Albright AL, Pollack IF, Adelson PD (eds) : Principles and Practice of Pediatric Neurosurgery. New York : Thieme Medical Publishers, 1999, pp685-696