**J Korean Neurosurg Soc 56 (1):** 58-60, 2014

Copyright © 2014 The Korean Neurosurgical Society

## Case Report

# Non-Dural-Based Spinal Meningioma: The First Case Report of a Fibrous Subtype and a Review of the Literature

Ji Hye Lee, M.D., Hong Joo Moon, M.D., Ph.D., Joo Han Kim, M.D., Ph.D., Youn-Kwan Park, M.D., Ph.D. Department of Neurosurgery, Korea University Guro Hospital, Korea University College of Medicine, Seoul, Korea

Spinal meningiomas typically adhere to the dura matter. Non-dural based spinal meningiomas are rare and most are clear cell meningiomas. We report here the first case of a fibrous meningioma with non-dural attachment. The patient was a 49-year-old female, who complained of numbness in the legs and a gait disturbance. Magnetic resonance imaging revealed a 1.7×1.4-cm mass in the C7–T1 intra-dural extramedullary space, showing peripheral gadolinium enhancement without a "dural tail sign". A complete microsurgical resection was performed. The mass was covered with a white membrane but was not adhered to the dura, and its appearance was consistent with a neurilemmoma. The histopathological diagnosis was fibrous-type meningioma. The recovery of the patient was uneventful. No surgical complications and no recurrence of the tumor had occurred at the 6-month follow-up.

Key Words: Spinal tumor · Fibrous meningioma · Non-dural based.

# INTRODUCTION

Spinal meningiomas are common, comprising 25–46% of primary intra-spinal tumors<sup>7)</sup>. They affect mostly female patients, and the average age of patients is about 50 years<sup>7,15,23,24)</sup>. Spinal meningiomas are located in the intra-dural and extra-medullary spaces, and typically adhere to the dura matter<sup>7,15)</sup>. To date, few cases of non-dural-based meningiomas have been reported<sup>2-4,6,8,9,11,13,14,16-22)</sup>, as most are reports of clear cell meningiomas<sup>2-4,6,8,11,13,14,16,18,20-22)</sup>. This case report describes the first case of a non-dural based fibrous meningioma in the cervico-thoracic region in a 49-year-old female patient.

# **CASE REPORT**

A 49-year-old female patient was admitted complaining of persistent pain and numbness in both legs for 4 months and a recently developed gait disturbance. These symptoms had intensified recently, and she was unable to walk without assistance. No remarkable disease or trauma history was noted. A

neurological examination revealed bilateral numbness of the lower extremities that was particularly right-side dominant with an unclear dermatome. Hip flexion and extension motor grade was grade IV bilaterally. The pathological Babinski and ankle clonus reflexes were positive. Bladder and anal sphincter functions were preserved and motor and sensory functions of the upper extremities were normal. A laboratory examination and plain radiography of the cervical and thoracic spine were unremarkable. Magnetic resonance image (MRI) demonstrated a 1.7×1.4-cm lobulated mass in the C7-T1 dorsal space, probably the intra-dural extramedullary space (Fig. 1). T2-weighted MRI showed a low-signal-intensity elliptical lesion, which was enhanced peripherally on a gadolinium enhanced T1-weighted image. The spinal cord was severely compressed and displaced anteriorly by the mass lesion.

A C7-T1 cervical laminectomy and vertical incision in the dura were performed. No dural attached or adherent point was observed around the mass lesion when the intra-dural space was explored. The mass was covered with a white membrane, which was dissected and opened, revealing a 1.6×1.4-cm yel-

<sup>•</sup> Received : July 3, 2013 • Revised : September 17, 2013 • Accepted : December 30, 2013

<sup>•</sup> Address for reprints : Youn-Kwan Park, M.D., Ph.D.

Department of Neurosurgery, Korea University Guro Hospital, Korea University College of Medicine, 148 Gurodong-ro, Guro-gu, Seoul 152-703, Korea Tel: +82-2-2626-3096, Fax: +82-2-863-1684, E-mail: kiwi765@hanmail.net

<sup>•</sup> This is an Open Access article distributed under the terms of the Creative Commons Attribution Non-Commercial License (http://creativecommons.org/licenses/by-nc/3.0) which permits unrestricted non-commercial use, distribution, and reproduction in any medium, provided the original work is properly cited.

lowish round mass (Fig. 2). Debulking and careful resection was performed using a microsurgical technique. A complete resection was achieved.

Spindle-shaped cells in a collagen-rich matrix were observed microscopically. The spindle tumor cells showed moderate nuclear polymorphism and formed parallel fascicles. Immunohistochemical staining revealed vimentin-positive, epithelial membrane antigen-negative, and S-100-protein-negative tissues (Fig. 3). These findings were consistent with a fibrous-type meningioma.

The leg numbness and gait disturbance showed gradual improvement postoperatively. The 1 week postoperative MRI revealed no residual tumor and no complications (Fig. 4). The patient was discharged without any complications. At the 1-month follow-up, the gait disturbance had improved, and she was able to walk without assistance.

## DISCUSSION

Spinal meningiomas typically affect females at a female-to-male ratio of 4-5:1 and usually occur in patients >50 years<sup>7,15,24)</sup>. The most frequent site of a spinal meningioma is the thoracic spine, followed in frequency by the cervical and lumbo-sacral spinal levels<sup>7,15,24)</sup>. Meningothelial and psammomatous meningiomas are the most common histo-

pathological subtypes of spinal menin-giomas<sup>15,24)</sup>. A fibrous meningioma is an uncommon subtype, representing about 1% of all spinal meningiomas<sup>15,24)</sup> and has benign features.

Spinal meningiomas typically attach to the dura, and non-dural spinal meningiomas are rare<sup>1,7,10,12)</sup>. Eighteen cases of non-dural based spinal meningiomas have been reported to date (Table 1)<sup>2-4,6,8,9,11,13,14,16-22)</sup>. Most tumors in these cases occur in the lumbosacral region (16 cases), including the thoraco-lumbar junction (two cases)<sup>2-4,6,8,9,11,13,14,16-20,22)</sup>. The other two cases were cervical (C3-5) and thoracic (T9-10) meningiomas<sup>11,21)</sup>. Our case is the third case that involvesd cervico-thoracic spine (C7-T1). The average age of these cases was about 25 years, which is less than the average age of patients with general spinal meningiomas, except one case (a 65-year-old female with a thoracic clear cell meningioma)<sup>21)</sup>.

Most of histopathologic subtype of non-dural-based spinal meningiomas was clear cell meningioma (15 cases)<sup>2-4,6,8,11,13,14,16,18,20-22)</sup>, whereas the remaining three cases were angiomatous, transition-

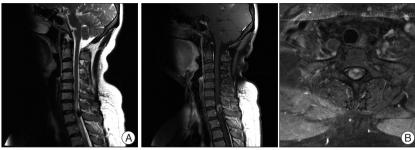

**Fig. 1.** Preoperative magnetic resonance image of the cervical spine. A 1.7×1.4-cm lobulated mass in the C7-T1 dorsal space. A low-signal-intensity elliptical lesion on a T2-weighted image (A). Peripherally enhanced lesion on a gadolinium-enhanced T1-weighted image (B).

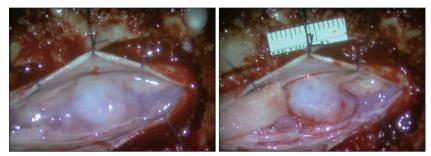

Fig. 2. Operative microscopic view. The tumor is covered with a white membrane, and there is no attachment to the dura mater.

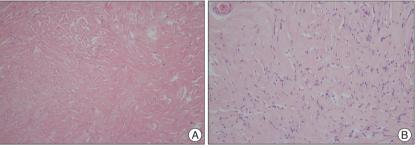

Fig. 3. Pathologic findings of the tumor. Spindle-shaped cells in a collagen-rich matrix, showing moderate nuclear polymorphism, and forming parallel fascicles. H&E stain, ×100 (A), ×200 (B).

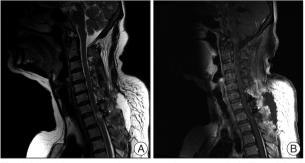

**Fig. 4.** Magnetic resonance image 1 week postoperatively. T2-weighted (A) and gadolinium-enhanced T1-weighted image (B). No residual tumor is detected.

al, and meningotheliomatous meningiomas<sup>9,17,19</sup>. The clear cell meningiomas were quite predominant, as high as approximately 83.3%. In several cases of clear cell meningioma, complete total resection with postoperative radiotherapy was considered because of high recurrence rate<sup>4,13,22)</sup>. Therefore, in cases of non-du-

ral based spinal mengiomas, the possibility of total resection and/or radiotherapy should be taken into consideration. However, it is remarkable that subtype of present case was benign as fibrous subtype, and there were other three cases of benign subtypes.

MRI of a spinal meningioma typically shows homogenous enhancement and the "dural tail sign", which is dural enhancement or thickening near the tumor on enhanced T1-weighted images<sup>5)</sup>. However, the meningioma in the present case showed only peripheral enhancement of the tumor on a gadolinium enhanced T1-weighted image and no "dural tail sign". Therefore, even if no typical sign of a meningioma on MRI such as the "dural tail sign" is present, the possibility of a meningioma should not be ruled out.

Table 1. The reported cases of non-dural-b based spinal meningiomas

	Authors	Sex	Age	Location	Subtype of tumor
1	Ng et al. <sup>19)</sup>	M	23	L5 root	Angiomatous
2	Holtzman and Jormark <sup>8)</sup>	M	32	L3-4	Clear-cell
3	Maxwell et al.16)	F	31	L3	Clear-cell
4	Dubois et al. <sup>6)</sup>	F	10	L1-4	Clear-cell
5	Jallo et al. <sup>11)</sup>	F	8	L1-3	Clear-cell
6	Jallo et al. <sup>11)</sup>	F	2	C3-5	Clear-cell
7	Carrà et al.2)	M	2	T11-L4	Clear-cell
8	Mizutani et al.17)	F	20	L5-S1	Transitional
9	Cho et al.4)	F	17	S1	Clear-cell
10	Chen et al.3)	F	41	L4-5	Clear-cell
11	Payano et al. <sup>22)</sup>	M	24	L3-4	Clear-cell
12	Payano et al. <sup>22)</sup>	F	19	L3	Clear-cell
13	Hwang et al.9)	F	46	T12-L4	Meningotheliomatous
14	Oviedo et al. <sup>20)</sup>	M	7	L3	Clear-cell
15	Park et al. <sup>21)</sup>	F	65	T9-10	Clear-cell
16	Nakajima et al. <sup>18)</sup>	F	21	L2-4	Clear-cell
17	Ko et al. <sup>13)</sup>	F	34	L2-3	Clear-cell
18	Kobayashi et al. <sup>14)</sup>	M	43	L1-3	Clear-cell
19	Present case	F	49	C7-T1	Fibrous

### CONCLUSION

We report the first case of a fibrous-type spinal meningioma without dural attachment.

### References

- 1. Abraham J, Chandy J: Meningiomas of the posterior fossa without dural attachment: a case report. J Neurosurg 20: 177-179, 1963
- Carrà S, Drigo P, Gardiman M, Perilongo G, Rigobello L: Clear-cell meningioma in a 22-month-old male: a case report and literature review. Pediatr Neurosurg 34: 264-267, 2001
- Chen MH, Chen SJ, Lin SM, Chen MH: A lumbar clear cell meningioma with foraminal extension in a renal transplant recipient. J Clin Neurosci 11: 665-667, 2004
- Cho CB, Kim JK, Cho KS, Kim DS: Clear cell meningioma of cauda equina without dural attachment. J Korean Neurosurg Soc 34: 584-585. 2003
- De Verdelhan O, Haegelen C, Carsin-Nicol B, Riffaud L, Amlashi SF, Brassier G, et al.: MR imaging features of spinal schwannomas and meningiomas. J Neuroradiol 32: 42-49, 2005
- Dubois A, Sévely A, Boetto S, Delisle MB, Manelfe C: Clear-cell meningioma of the cauda equina. Neuroradiology 40: 743-747, 1998
- Gottfried ON, Gluf W, Quinones-Hinojosa A, Kan P, Schmidt MH: Spinal meningiomas: surgical management and outcome. Neurosurg Focus 14: e2, 2003
- 8. Holtzman RN, Jormark SC: Nondural-based lumbar clear cell meningioma. Case report. J Neurosurg 84: 264-266, 1996
- Hwang SL, Liu CS, Su YF, Shen WJ, Chuo CY, Liu GC, et al.: Giant nondural-based cauda equina meningioma with multiple cysts. J Neurooncol 74: 173-177, 2005
- Ishigaki D, Arai H, Sasoh M, Ogasawara K, Uesugi N, Sugai T, et al.: Meningioma in the posterior fossa without dural attachment. Neurol Med Chir (Tokyo) 47: 364-366, 2007
- 11. Jallo GI, Kothbauer KF, Silvera VM, Epstein FJ: Intraspinal clear cell meningioma: diagnosis and management: report of two cases. Neuro-

- surgery 48: 218-221; discussion 221-222, 2001
- Kim SM, Jung SS, Park MS, Park KS: Meningioma in the lateral cerebellomedullary Cistern without dural attachment. J Korean Neurosurg Soc 47: 464-466, 2010
- 13. Ko JK, Choi BK, Cho WH, Choi CH: Non-dura based intaspinal clear cell meningioma. J Korean Neurosurg Soc 49: 71-74, 2011
- 14. Kobayashi Y, Nakamura M, Tsuji O, Iwanami A, Ishii K, Watanabe K, et al.: Nondura-based clear cell meningioma of the cauda equina in an adult. J Orthop Sci 18: 861-865, 2013
- 15. Levy WJ Jr, Bay J, Dohn D : Spinal cord meningioma. J Neurosurg 57 : 804-812. 1982
- Maxwell M, Shih SD, Galanopoulos T, Hedley-Whyte ET, Cosgrove GR: Familial meningioma: analysis of expression of neurofibromatosis 2 protein Merlin. Report of two cases. J Neurosurg 88: 562-569, 1998
- 17. Mizutani J, Fukuoka M, Tsubouchi S, Otsuka T, Tono Y, Shimizu S, et al. : A rare case of lumbosacral meningioma : nondural attachment and possible enlargement by orally administered sex steroid. Spine (Phila Pa 1976) 27: E377-E381, 2002
- 18. Nakajima H, Uchida K, Kobayashi S, Takamura T, Yayama T, Baba H: Microsurgical excision of multiple clear cell meningiomas of the cauda equina: a case report. Minim Invasive Neurosurg 52: 32-35, 2009
- Ng TH, Chan KH, Mann KS, Fung CF: Spinal meningioma arising from a lumbar nerve root. Case report. J Neurosurg 70: 646-648, 1989
- Oviedo A, Pang D, Zovickian J, Smith M: Clear cell meningioma: case report and review of the literature. Pediatr Dev Pathol 8: 386-390, 2005
- Park SH, Hwang SK, Park YM: Intramedullary clear cell meningioma.
  Acta Neurochir (Wien) 148: 463-466, 2006
- Payano M, Kondo Y, Kashima K, Daa T, Yatsuka T, Kida H, et al.: Two cases of nondura-based clear cell meningioma of the cauda equina. AP-MIS 112: 141-147, 2004
- Scheithauer BW: Tumors of the meninges: proposed modifications of the World Health Organization classification. Acta Neuropathol 80: 343-354, 1990
- Solero CL, Fornari M, Giombini S, Lasio G, Oliveri G, Cimino C, et al.: Spinal meningiomas: review of 174 operated cases. Neurosurgery 25: 153-160, 1989