

Case Report

Cerebral Arteriovenous Malformation Associated with Moyamoya Disease

Jung-Hoon Noh, M.D., Je Young Yeon, M.D., Jae-Han Park, M.D., Hyung Jin Shin, M.D., Ph.D.

Department of Neurosurgery, Samsung Medical Center, Sungkyunkwan University School of Medicine, Seoul, Korea

The coexistence of moyamoya disease (MMD) with an arteriovenous malformation (AVM) is exceedingly rare. We report two cases of AVM associated with MMD. The first case was an incidental AVM diagnosed simultaneously with MMD. This AVM was managed expectantly after encephaloduro-arterio-synangiosis (EDAS) as the main feeders stemmed from the internal carotid artery, which we believed would be obliterated with the progression of MMD. However, the AVM persisted with replacement of the internal carotid artery feeders by new external carotid artery feeders from the EDAS site. The AVM was eventually treated with gamma knife radiosurgery considering an increasing steal effect. The second case was a *de novo* AVM case. The patient was initially diagnosed with MMD, and acquired an AVM eight years later that was slowly fed by the reconstituted anterior cerebral artery. Because the patient remained asymptomatic, the AVM is currently being closely followed for more than 2 years without further surgical intervention. Possible differences in the pathogenesis and the radiologic presentation of these AVMs are discussed with a literature review. No solid consensus exists on the optimal treatment of MMD-associated AVMs. Gamma knife radiosurgery appears to be an effective treatment option for an incidental AVM. However, a *de novo* AVM may be managed expectantly considering the possible risks of damaging established collaterals, low flow characteristics, and probably low risks of rupture.

Key Words : Moyamoya disease · Arteriovenous malformation · Pediatric · Children.

INTRODUCTION

Moyamoya disease (MMD) is a chronic cerebral vasculopathy characterized by progressive bilateral steno-occlusion at the terminal portion of the internal carotid artery (ICA), and/or at the proximal portion of the anterior cerebral artery (ACA), and/or the middle cerebral artery (MCA), with concomitant abnormal vascular networks in the vicinity of the steno-occlusive lesions⁴⁾. The coexistence of MMD with an arteriovenous malformation (AVM) is very rare. We report two cases of MMD associated with AVM.

CASE REPORT

Case 1

A 12-year-old girl presented with a history of transient ischemic attacks (TIAs) on the right side for 2 years. MRI and MRA showed a signal void structure in the right parietal lobe and steno-occlusive vascular lesions mainly involving the left ICA and the left posterior cerebral artery. Neither infarction nor hemor-

rhage was detected in both cerebral hemispheres. A neurological examination showed no deficits on admission. The patient underwent cerebral angiography and was diagnosed with MMD by bilateral steno-occlusive lesions and the typical occurrence of abnormal vascular networks (Fig. 1A). Additionally, a small AVM was noted in the right parietal lobe supplied by the posterior parietal and angular arteries. Single photon emission computed tomography (SPECT) revealed global hypoperfusion in the left hemisphere and mild hypoperfusion in the right anterior temporal lobe. Encephaloduro-arterio-synangiosis (EDAS) was performed on the left hemisphere using branches of the external carotid artery (ECA), followed by subsequent EDAS on the right hemisphere.

The incidental AVM was managed expectantly as obliteration of the main feeders was anticipated with the future progression of MMD. Follow-up angiography, performed 4.5 years after EDAS, showed progressive stenosis of the right ICA with decreased flow to the AVM (Fig. 1B). The AVM appeared to regress on MRI taken 6.5 years after EDAS but subsequent MRI taken 3 years later showed the increased AVM. Subsequent an-

• Received : March 31, 2014 • Revised : September 6, 2014 • Accepted : September 29, 2014

• Address for reprints : Hyung Jin Shin, M.D., Ph.D.

Department of Neurosurgery, Samsung Medical Center, Sungkyunkwan University School of Medicine, 81 Irwon-ro, Gangnam-gu, Seoul 135-710, Korea
Tel : +82-2-3410-3492, Fax : +82-2-3410-0048, E-mail : shinhj@skku.edu

• This is an Open Access article distributed under the terms of the Creative Commons Attribution Non-Commercial License (<http://creativecommons.org/licenses/by-nc/3.0>) which permits unrestricted non-commercial use, distribution, and reproduction in any medium, provided the original work is properly cited.

giography, performed 9.5 years after EDAS, demonstrated newly-developed AVM feeders from the EDAS site causing no significant change in the size of the AVM (Fig. 1C). Gamma knife radiosurgery (GKS) was performed with a marginal dose of 28 Gy (50% of the maximal dose) considering an increasing steal effect by the persistent AVM. The patient is currently being closely followed with no significant neurological change, and obliteration of the AVM was strongly indicated by MRI taken 2 years after GKS (Fig. 1D).

Case 2

A 7-year-old girl visited our outpatient clinic complaining of TIAs in the left arm and leg for 3 years. Brain MRI did not reveal

any parenchymal lesion, but severe ICA steno-occlusion was suspected on MRA. A neurological examination on admission revealed no focal neurological deficit. The patient underwent cerebral angiography, which revealed severe steno-occlusion of the right ICA, ACA, and MCA with abnormal vascular networks (Fig. 2A). The left ICA was relatively unaffected but diffuse stenosis of the left MCA and ACA was observed. There was no arteriovenous shunting at that time. Diamox-enhanced SPECT revealed mild hypoperfusion in the right posterior parietal lobe and decreased vascular reserve in the right frontal, temporal, and parietal lobes. EDAS was performed on the right hemisphere, followed by subsequent EDAS on the left hemisphere. Follow-up MRI and MRA, taken 1 year after EDAS, confirmed the ab-

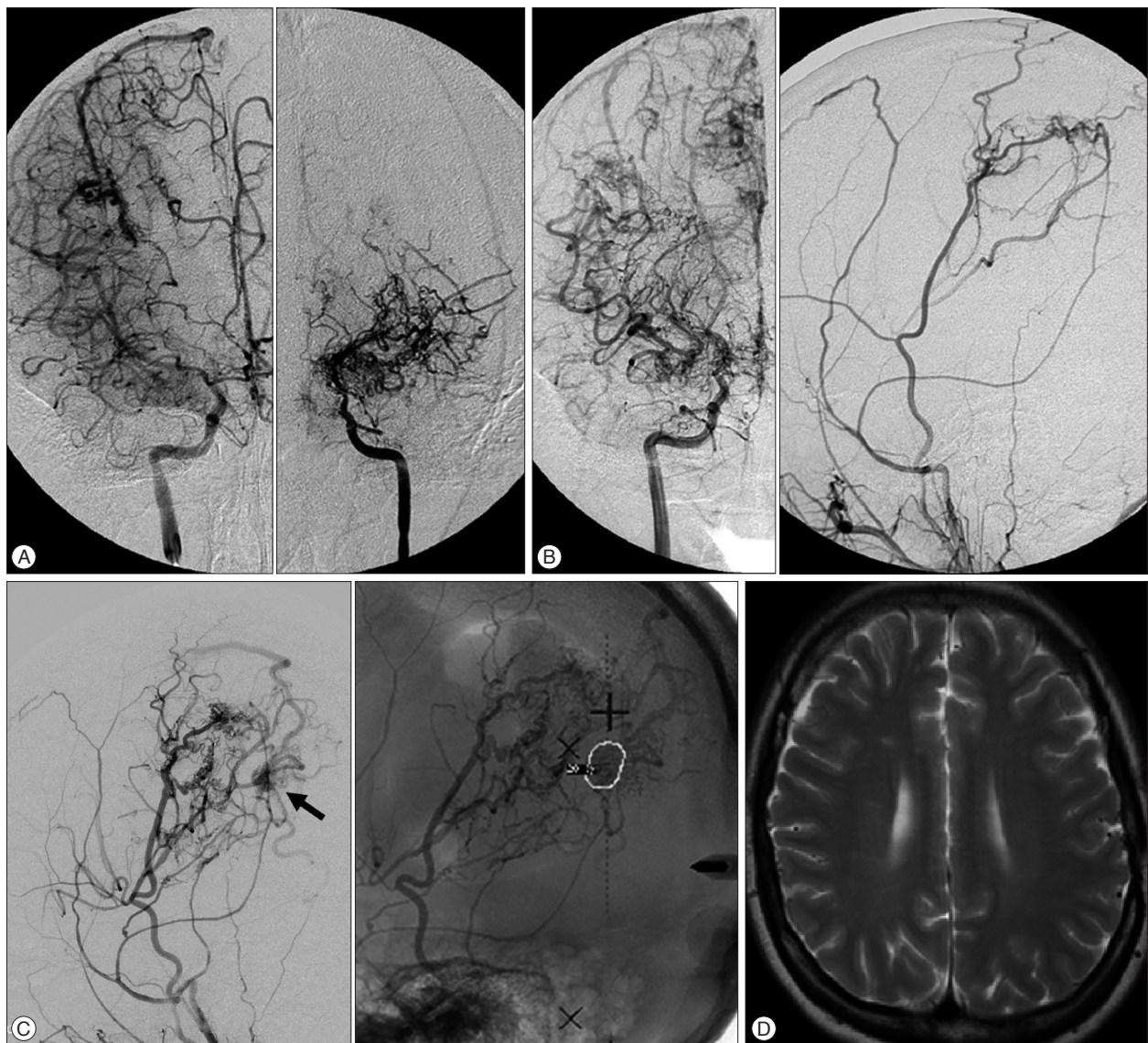

Fig. 1. Case 1 images. A : Initial right ICA angiograms obtained in the late arterial phase, showing a small AVM in the right parietal lobe. Left ICA angiogram shows abnormal vascular networks suggestive of MMD. B : Follow-up angiography performed 4.5 years after EDAS, showing progressive stenosis of the right ICA with decreased flow to the AVM. Right ECA angiogram shows surgically established collaterals at the EDAS site. C : Subsequent angiography performed 9.5 years after EDAS, demonstrating newly-developed AVM feeders from the EDAS site. D : Obliteration of the AVM is strongly indicated by MRI taken 2 years after gamma knife radiosurgery. ICA : internal carotid artery, AVM : arteriovenous malformation, MMD : moyamoya disease, EDAS : encephalo-duro-arterio-synangiosis, ECA : external carotid artery.

sence of abnormal signal void structures and the presence of transdural collateral vessels from the bilateral EDAS sites. The patient reported no TIAs thereafter but has been lost to follow-up.

The patient revisited our outpatient clinic 6 years after the last follow-up for evaluation of incidental lesions on MRI. Although no new infarctions or hemorrhages were identified, ab-

normal signal void structures were noted at the anterior part of the right cingulate gyrus (Fig. 2B). Follow-up angiography was performed 8 years after EDAS and confirmed a newly developed AVM with MMD progression. The AVM was slowly fed by the reconstituted anterior cerebral artery and drained into the superior sagittal sinus through a single cortical vein (Fig. 2C). The

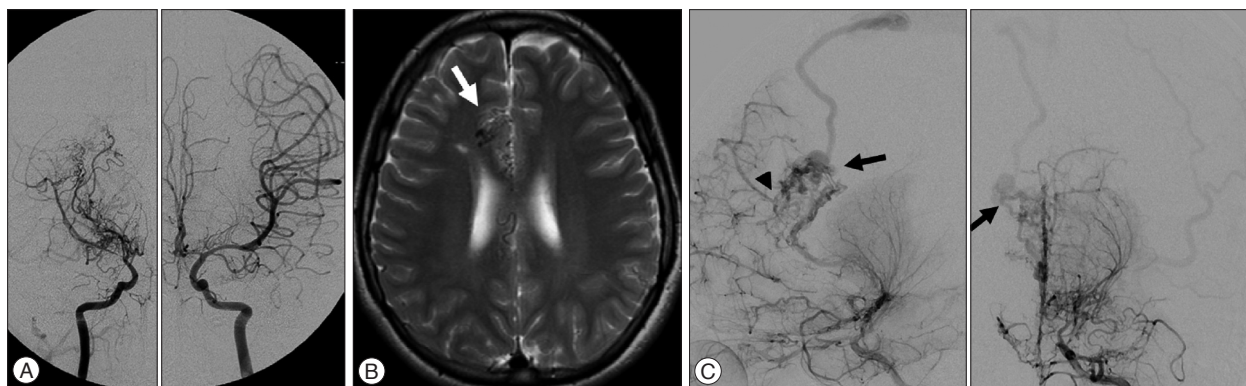

Fig. 2. Case 2 images. A : Initial angiography showing steno-occlusive lesions with abnormal vascular networks in the right hemisphere. The left ICA is relatively unaffected. B : Subsequent follow-up MRI taken 8 years after EDAS reveals abnormal signal void structures at the anterior part of the right cingulate gyrus (arrow). C : Follow-up angiography performed 8 years after EDAS, confirming a newly developed AVM with MMD progression. Anomalous arteriovenous shunting (arrow) is more visible on left ICA angiograms. Note the established collateral channels (arrowhead) to the adjacent frontal lobe. ICA : internal carotid artery, EDAS : encephalo-duro-arterio-synangiosis, AVM : arteriovenous malformation, MMD : moyamoya disease.

Table 1. Summary of AVMs associated with MMD

Authors	De novo AVM	Age /Sex	Presentation	Location	Treatment	Follow-up
Kayama et al. ⁷⁾	No	33/M	Ischemic (infarct)	Right frontal	No	N/A
Lichter and Mullan ⁸⁾	No	34/M	Ischemic (infarct?)	Corpus callosum	No	3 years, no event
	No	50/F	Ischemic (infarct)	Right parieto-temporal	No	N/A
	No	43/M	Hemorrhagic (right basal ganglia hemorrhage)	Right frontal	No	N/A
Montanera et al. ¹⁰⁾	No	54/F	Ischemic (TIAs)	Right frontal and left frontal	N/A	N/A
Okada et al. ¹³⁾	No	38/F	Ischemic (infarct)	Left frontal	Resection	N/A
Akiyama et al. ¹⁾	No	42/F	Hemorrhagic (remote right basal ganglia hemorrhage)	Left frontal	N/A	N/A
Schmidt et al. ¹⁴⁾	Yes	11/M	Asymptomatic (previous infarct)	Left parietal (previous infarct area)	No	N/A
Fuse et al. ⁵⁾	Yes	9/F	Asymptomatic (previous TIAs)	Left medial frontal	No	6 years, no event
Halatsch et al. ⁶⁾	No	30/F	Ischemic (TIAs)	Left precentral	Resection	N/A
Nakashima et al., ¹¹⁾	No	37/M	Ischemic (infarct)	Right occipital	No	1 year, no event
	No	44/F	Hemorrhagic (left basal ganglia hemorrhage)	Left basal ganglia	No	4 years, no event
Seol et al. ¹⁵⁾	No	23/M	Ischemic (TIAs)	Left frontal	GKS	3 years, AVM cured
Nawawi et al. ¹²⁾	No	35/M	Hemorrhagic (remote left basal ganglia hemorrhage)	Left parieto-occipital	No	N/A
Chen et al. ²⁾	No	8/M	Ischemic (TIAs)	Right basal ganglia and thalamus	No	N/A
Somasundaram et al. ¹⁶⁾	No	48/M	Hemorrhagic (remote subarachnoid hemorrhage)	Left frontal	No	N/A
Fujimura et al. ³⁾	Yes	14/F	Ischemic (TIAs)	Right occipital	No	2 years

AVM : arteriovenous malformation, MMD : moyamoya disease, N/A : not available, TIAs : transient ischemic attacks, GKS : gamma knife radiosurgery

new but asymptomatic AVM is currently being closely followed for more than 2 years without further surgical intervention. Subsequent MRI performed 9.5 years after EDAS did not reveal any significant change.

DISCUSSION

The two cases described herein represent an unusual combination of MMD with AVM. We have reviewed previous case reports of MMD-associated AVMs (Table 1). In most cases, AVM and MMD were diagnosed simultaneously at the time of initial presentation at the hospital^{1,2,6-8,10-13,15,16}, which makes it difficult to evaluate the relationship and their effect on each other. The high-flow stress of an AVM may have resulted in intimal thickening of feeding arteries leading to the moyamoya phenomenon, especially in cases with unilateral (probable) MMD^{9,12}. Some AVMs are supplied by normal cerebral arteries; thus, the coexistence of AVM and MMD was thought to be purely incidental¹³. These incidental AVMs may be supplied by moyamoya collaterals with MMD progression and by branches of the ECA through naturally developed transdural collaterals at the end-stage of MMD or through surgically established collaterals at the synangiosis or bypass sites as in our first case^{6,11}. Our first case was presumed to be an incidental AVM because such a small size AVM was not expected to elicit a high-flow stress, the AVM was fed by relatively normal arteries, and MMD was less severe in the ipsilateral hemisphere at initial diagnosis.

Rarely, MMD may precede the development of a *de novo* AVM as in our second case. Three *de novo* AVMs have been reported until recently^{3,5,14}. One developed in the same region of a previous parietal infarct in an 11-year-old boy¹⁴. Another case developed in the medial frontal lobe where SPECT demonstrated decreased perfusion in a 9-year-old girl⁵. This case is very similar to our second case with respect to AVM location and angiographic appearance. The authors assumed that the hyperangiogenic environment of MMD in combination with the local angiogenic stimulation might have contributed to the development of the new AVM^{5,14}. The last case is a *de novo* occipital AVM that developed after bilateral revascularization surgery in a 14-year-old girl³. The authors assumed that, because they did not perform extended indirect pial synangiosis and/or an additional burr-hole trephination in the posterior circulation, the initiation of AVM development could not have been due to the iatrogenic arteriovenous fistula. However, the authors did not completely rule out the possibility that the patient initially had a micro-AVM or small arteriovenous fistula before surgery.

A *de novo* AVM would be better explained by anomalous arteriovenous shunting that developed as a consequence of angiogenic failure¹¹. It has been assumed that increased flow from perforating vessels and their end capillaries could link to normal draining veins which, in turn, became distended and take on the appearance of an AVM⁸. From the viewpoint of basic pathology, moyamoya disease and an AVM are known to have sim-

ilar biologic backgrounds of the increased expression of angiogenic factors such as vascular endothelial growth factor, as well as inflammatory molecules, including tumor necrosis factor- α , interleukin-6, and matrix metalloproteinases³. Development of a *de novo* AVM, although rare, might have been attributable to the expression of these molecules in moyamoya disease.

As the pathogenesis of AVM associated with MMD is still poorly understood, no solid consensus on optimal treatment has been reached. Surgical removal of the AVM is generally indicated if symptoms arise, but surgical resection poses a significant risk of interrupting the delicate collateral channels to adjacent ischemic brain tissue. Thus, less invasive treatment options such as GKS may be an effective alternative for treating AVM associated with MMD¹⁵. In the first case, we initially decided to manage the incidental AVM expectantly, as the main feeder stemmed from the ICA, which we believed would be obliterated with the progression of MMD. But unlike our expectation, new collateral vessels from the ECA formed as the ICA feeder became progressively occluded. The AVM persisted, and GKS was performed considering an increasing steal effect by the persistent AVM. In the second case, however, GKS was considered to have a significant risk of damaging the established collateral channels to the adjacent frontal lobe. In addition, we assumed that the risk of rupture of MMD-associated AVMs would be low given the low flow characteristics. In the reviewed literature, five of the 17 patients with a MMD-associated AVM presented with hemorrhage (Table 1). Two developed basal ganglia hemorrhage close to the AVM location^{8,11}, which might be also attributable to the fragile moyamoya vessels¹¹. The other three had remote hemorrhage from the AVM location. Furthermore, none of the four AVMs with expectant management developed later hemorrhage over follow-ups of 1–6 years^{5,8,11}.

CONCLUSION

The pathogenesis, natural history, and optimal treatment of MMD-associated AVMs are still poorly understood. An incidental AVM diagnosed simultaneously with MMD can be effectively managed with GKS even after surgical revascularization. However, a *de novo* AVM may be managed expectantly considering the possible risks of damaging established collaterals, low flow characteristics, and probably low risks of rupture.

References

1. Akiyama K, Minakawa T, Tsuji Y, Isayama K : Arteriovenous malformation associated with moyamoya disease : case report. *Surg Neurol* 41 : 468-471, 1994
2. Chen Z, Zhu G, Feng H, Lin J, Wu N : Giant arteriovenous malformation associated with unilateral moyamoya disease in a child : case report. *Surg Neurol* 67 : 89-92; discussion 93, 2007
3. Fujimura M, Kimura N, Ezura M, Niizuma K, Uenohara H, Tominaga T : Development of a *de novo* arteriovenous malformation after bilateral revascularization surgery in a child with moyamoya disease. *J Neurosurg Pediatr* 13 : 647-649, 2014

4. Fukui M : Guidelines for the diagnosis and treatment of spontaneous occlusion of the circle of Willis ('moyamoya' disease). Research Committee on Spontaneous Occlusion of the Circle of Willis (Moyamoya Disease) of the Ministry of Health and Welfare, Japan. *Clin Neurol Neurosurg* 99 Suppl 2 : S238-S240, 1997
5. Fuse T, Takagi T, Fukushima T, Hashimoto N, Yamada K : Arteriovenous malformation associated with moyamoya disease. *Childs Nerv Syst* 12 : 404-408, 1996
6. Halatsch ME, Rustenbeck HH, Jansen J : Progression of arteriovenous malformation in moyamoya syndrome. *Acta Neurochir (Wien)* 139 : 82-85, 1997
7. Kayama T, Suzuki S, Sakurai Y, Nagayama T, Ogawa A, Yoshimoto T : A case of moyamoya disease accompanied by an arteriovenous malformation. *Neurosurgery* 18 : 465-468, 1986
8. Lichtor T, Mullan S : Arteriovenous malformation in moyamoya syndrome. Report of three cases. *J Neurosurg* 67 : 603-608, 1987
9. Mawad ME, Hilal SK, Michelsen WJ, Stein B, Ganti SR : Occlusive vascular disease associated with cerebral arteriovenous malformations. *Radiology* 153 : 401-408, 1984
10. Montanera W, Marotta TR, terBrugge KG, Lasjaunias P, Willinsky R, Wallace MC : Cerebral arteriovenous malformations associated with moyamoya phenomenon. *AJNR Am J Neuroradiol* 11 : 1153-1156, 1990
11. Nakashima T, Nakayama N, Furuichi M, Kokuzawa J, Murakawa T, Sakai N : Arteriovenous malformation in association with moyamoya disease. Report of two cases. *Neurosurg Focus* 5 : e6, 1998
12. Nawawi O, Sinnasamy M, Ramli N : Unilateral moyamoya disease with co-existing arteriovenous malformation. *Br J Radiol* 79 : e12-e15, 2006
13. Okada T, Kida Y, Kinomoto T, Sakurai T, Kobayashi T : Arteriovenous malformation associated with moyamoya disease--case report. *Neurol Med Chir (Tokyo)* 30 : 945-948, 1990
14. Schmit BP, Burrows PE, Kuban K, Goumnerova L, Scott RM : Acquired cerebral arteriovenous malformation in a child with moyamoya disease. Case report. *J Neurosurg* 84 : 677-680, 1996
15. Seol HJ, Kim DG, Oh CW, Han DH : Radiosurgical treatment of a cerebral arteriovenous malformation in a patient with moyamoya disease : case report. *Neurosurgery* 51 : 478-481; discussion 481-482, 2002
16. Somasundaram S, Thamburaj K, Burathoki S, Gupta AK : Moyamoya disease with cerebral arteriovenous malformation presenting as primary subarachnoid hemorrhage. *J Neuroimaging* 17 : 251-254, 2007