J Korean Neurosurg Soc 56 (3): 257-260, 2014

Copyright © 2014 The Korean Neurosurgical Society

Case Report

Cerebral Dissecting Aneurysms in Patients with Essential Thrombocythemia

Jin Wook Baek, M.D.,¹ Young Don Kim, M.D., Ph.D.²

Department of Neurosurgery,¹ Armed Forces Hospital, Yangju, Korea Department of Neurosurgery,² Catholic University of Daegu College of Medicine, Daegu, Korea

The etiologies of intracranial artery dissection are various, the exogenous as well as inherited connective tissue disorders. We report on a patient who presented with diffuse subarachnoid hemorrhage who had been suffered from essential thrombocythemia. He was diagnosed to multiple dissecting aneurysms of left superior cerebellar artery, left posterior inferior cerebellar artery and right pericallosal artery and treated with endovascular coil embolization.

Key Words : Aneurysm \cdot Dissecting \cdot Essential thrombocythemia \cdot Subarachnoid hemorrhage.

INTRODUCTION

The etiologies of intracranial artery dissection are various, the exogenous triggers like trauma, infection as well as inherited connective tissue disorders like moyamoya disease, fibromuscular dysplasia, and Marfan's syndrome. Alpha 1 antitrypsin deficiency and hyperhomocysteinemia are also distributing factors of carotid artery dissection^{19,25)}. The internal carotid artery dissection is responsible for less than 2% of all stroke and for 10-20% of stroke of young adults²²⁾. The dissection tends to occur in proximal internal carotid artery (ICA) and rare in distal ICA except when the cause is exogenous such as infection. Dissecting aneurysms of the intracranial posterior circulation are also rare that produce acute brain stem infarction or hemorrhage in young, healthy patients^{13,28,29)}. We report a case of multiple dissecting aneurysms of left superior cerebellar artery (SCA), left posterior inferior cerebellar artery (PICA) and right pericallosal artery in patient who presented with subarachnoid hemorrhage. We will also discuss of the relevance between dissecting aneurysm with the patient's medical history, thrombocythemia.

CASE REPORT

A 42-year-old man was admitted to emergency room with a history of decrease in the level of consciousness. The patient was in drowsy mentality, localizing to painful stimuli. His pupil reflexes were equal and symmetric. Yet, his motor response was reduced to grade three on the right. He had no previous event of motor weakness or dizziness before the onset of mental change. He had past medical history of hereditary spherocytosis and underwent splenectomy. During the follow up, his blood test showed thrombocytosis. His bone marrow biopsy reported megakaryocytic hyperplasia and he was diagnosed to essential thrombocythemia (ET). After a year, he was diagnosed to cerebral infarction and had been taking oral anti-platelet agent, since then. His chest X-ray, electrocardiogram, and echocardiogram showed normal findings. The routine laboratory tests were normal except the platelet count, 660 K/uL. Serum elastase was also within normal limit.

Emergent brain CT showed diffuse subarachnoid hemorrhage (SAH) in the basal cistern and acute hydrocephalus (Fig. 1). The hematoma was located in posterior fossa, especially in interpeduncular cistern and prepontine cistern. The diffusion MRI, which was done one year prior to the time of stroke, showed multiple cerebral infarctions on both cerebellum and body of corpus callosum (Fig. 2A). With MR angiography, we could identify the fusiform aneurysms on the left SCA and the left PICA. Each size was 3.2×3.7×7.0 mm and 3.9×4.0×7.2 mm (Fig. 2B). The conventional angiography revealed multiple dissecting aneurysms in left SCA, left PICA and right pericallosal artery (Fig. 3). There was no proximal carotid artery dissection. Considering hematoma distribu-

· Address for reprints : Young Don Kim, M.D., Ph.D.

[•] Received : February 20, 2013 • Revised : April 15, 2014 • Accepted : September 6, 2014

Department of Neurosurgery, Catholic University of Daegu College of Medicine, 33 Duryugongwon-ro 17-gil, Nam-gu, Daegu 705-718, Korea Tel: +82-53-650-4257, Fax: +82-53-650-4932, E-mail: shydshyd@cu.ac.kr

This is an Open Access article distributed under the terms of the Creative Commons Attribution Non-Commercial License (http://creativecommons.org/licenses/by-nc/3.0) which permits unrestricted non-commercial use, distribution, and reproduction in any medium, provided the original work is properly cited.

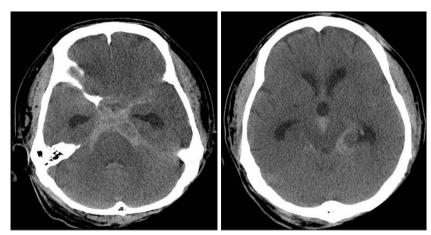

Fig. 1. Initial brain CT shows subarachnoid hemorrhage and acute hydrocephalus.

tion, we concluded that the SCA aneurysm was responsible for SAH. Since collateral circulation to midbrain, pons and cerebellum was abundant, we decided to occlude left SCA with coil embolization (Fig. 4). During the procedure, there was no event of vessel occlusion or thrombus formation. Postoperative diffusion MRI revealed cerebellar infarction; however, the patient showed no clinical symptom and was able to discharge with alert mentality, recovered from hemiparesis after rehabilitation (Fig. 5).

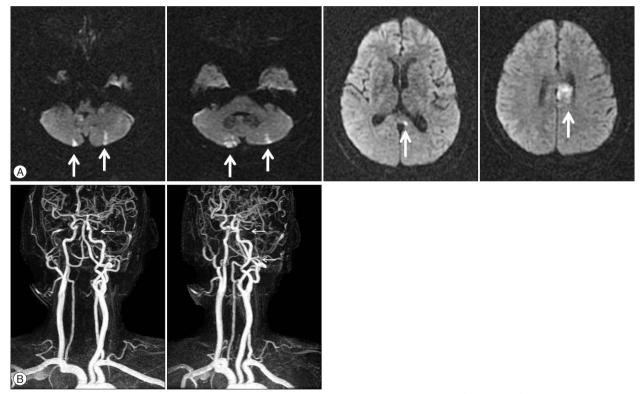

Fig. 2. A : MRI that shows multiple cerebral infarctions on both cerebellum and body of corpus callosum (white arrows). B : MR angiography. The white arrows indicate fusiform aneurysms on the left SCA and the left PICA. SCA : superior cerebellar artery, PICA : posterior inferior cerebellar artery.

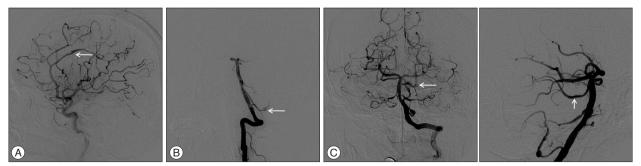

Fig. 3. Conventional angiography. The arrows indicate intimal flaps of right pericallosal artery (A), left PICA (B), and left SCA (C). PICA : posterior inferior cerebellar artery, SCA : superior cerebellar artery.

DISCUSSION

Intracranial dissection is rare event comparing to extracranial dissection, and is usually demonstrate ischemic event of young adults when it's symptomatic^{5,22)}. It usually relates to exogenous triggers like trauma, infection as well as inherited connective tissue disorders. Our case was very rare one because it was a case of multiple intracranial dissecting aneurysms that resulted in SAH as well as acute cerebral infarction which was related to no other risk factors except ET.

Essential thrombocythemia is characterized by a high platelet count, originating from a pluripotent stem cell and usually affects middle aged to elderly. Nearly half of the patients are asymptomatic while the other half has vascular occlusive or hemorrhagic event¹⁴⁾. It is known to cause a prothrombic state^{10,17)}, and there are reports that describe the relationship between ET with cerebral ischemic event. Arboix et al.³⁾ has reported several cases of large-vessel occlusion which resulted in ischemic stroke due to ET. Bogousslavsky et al.⁶⁾ has reported that the ischemic stroke attributed to ET was found in 0.4% of cases in the

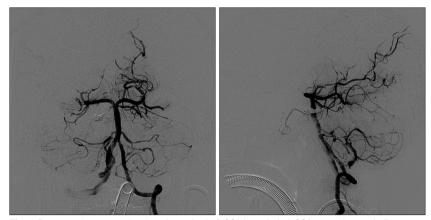

Fig. 4. Postoperative conventional angiography. Left SCA is occluded. SCA : superior cerebellar artery.

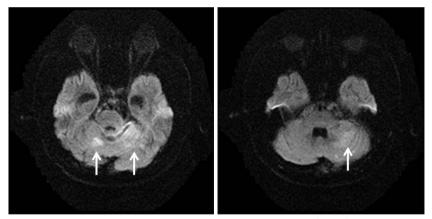

Fig. 5. Postoperative diffusion MRI. Acute cerebellar infarction is detected (arrows).

Lausanne Stroke registry. There have been reports of intrapetrous ICA dissection of the patient with ET^{9,12)}, yet multiple intracrnial dissecting aneurysms of the patient with ET has been rarely reported. Piepgras et al.²⁰⁾ has reported the case of distal middle cerebral artery dissecting aneurysm secondary to proximal artery dissection, however, in our case, we could not find any dissection or occlusion in proximal arteries.

There are explanations that ET increases the incidence of intracranial dissection. ET, by changing prothrombotic state, causes a disturbance of microcirculation of vasa vasorum and as a result, increases the vulnerability of the vessel walls¹⁰. However, this theory only explains the dissection of extracranial arteries that the vasa vasorum is usually distributed to and does not fit in our case⁷. ET can induce endothelial damage by activating leukocyte and releasing the elastase and alkaline phosphatase that play a role of the pathogenesis of the prothrombic state⁸.

There are anatomical differences between extracranial artery and intracranial artery. The most characteristic structure of intracranial artery is internal elastic lamina. Instead of lack of external elastic membrane, thinner adventitia, and fewer elastic fibers of media, internal elastic lamina is thicker than extracranial artery²³. In addition, the media and internal layer of intracranial artery is lack of vasa vasorum⁷⁾. These changes occurs at the level of skull base in the carotid artery and at the 1 cm proximal to the dural perforation in vertebral artery²⁷⁾.

With the anatomical differences, there are pathological differences between dissecting aneurysm of extracranial and intracranial arteries. In the extracranial artery, dissection usually occurs between the media and adventitia or outer layer of the media^{11,13,23,28}. In extracranial artery dissection, for example, cystic medial necrosis and degeneration of elastic tissue in the media is observed^{4,18}. In the intracranial artery, on the other hand, intramural hematoma is usually formed between internal elastic lamina and media^{1,15,16,28,29}. Thus, the clinical manifestation of the intracranial dissection is usually an ischemic stroke. When the dissection involves the subadventitia and rupture into the subarachnoid space, SAH is presented^{2,21,24,26,29}.

References

- Adams HP Jr, Aschenbrener CA, Kassell NF, Ansbacher L, Cornell SH : Intracranial hemorrhage produced by spontaneous dissecting intracranial aneurysm. Arch Neurol 39 : 773-776, 1982
- 2. Alexander CB, Burger PC, Goree JA : Dissecting aneurysms of the basilar artery in 2 patients. Stroke 10 : 294-299, 1979
- 3. Arboix A, Besses C, Acín P, Massons JB, Florensa L, Oliveres M, et al. :

Ischemic stroke as first manifestation of essential thrombocythemia. Report of six cases. **Stroke 26** : 1463-1466, 1995

- Austin MG, Schaefer RF : Marfan's syndrome, with unusual blood vessel manifestations. AMA Arch Pathol 64 : 205-209, 1957
- Benninger DH, Georgiadis D, Kremer C, Studer A, Nedeltchev K, Baumgartner RW : Mechanism of ischemic infarct in spontaneous carotid dissection. Stroke 35 : 482-485, 2004
- Bogousslavsky J, Van Melle G, Regli F : The Lausanne Stroke Registry : analysis of 1,000 consecutive patients with first stroke. Stroke 19 : 1083-1092, 1988
- 7. Brice JG, Crompton MR : Spontaneous dissecting aneurysms of the cervical internal carotid artery. Br Med J 2 : 790-792, 1964
- Brihaye J, Retif J, Jeanmart L, Flament-Durand J : Occlusion of the basilar artery in young patients. Acta Neurochir (Wien) 25 : 225-229, 1971
- D'Ambrosio D, Della-Morte D, Gargiulo G, Rossetti M, Rundek T, Rengo F, et al. : Intrapetrous internal carotid artery dissection and essential thrombocythemia : what relationship? A case report. Cases J 1 : 354, 2008
- Falanga A, Marchetti M, Evangelista V, Vignoli A, Licini M, Balicco M, et al. : Polymorphonuclear leukocyte activation and hemostasis in patients with essential thrombocythemia and polycythemia vera. Blood 96: 4261-4266, 2000
- Foord AG, Lewis RD : Primary dissecting aneurysms of peripheral and pulmonary arteries : dissecting hemorrhage of media. Arch Pathol 68 : 553-577, 1959
- Freilinger T, Saam T, Duering M, Dichgans M, Peters N: Internal carotid artery dissection and ischemic cerebral infarction in the setting of essential thrombocythemia. Clin Appl Thromb Hemost 17: E138-E140, 2011
- Kulla L, Deymeer F, Smith TW, Weiner M, Mullins TF 3rd: Intracranial dissecting and saccular aneurysms in polycystic kidney disease. Arch Neurol 39: 776-778, 1982
- 14. Michiels JJ, Berneman Z, Van Bockstaele D, van der Planken M, De Raeve H, Schroyens W : Clinical and laboratory features, pathobiology of platelet-mediated thrombosis and bleeding complications, and the molecular etiology of essential thrombocythemia and polycythemia vera : therapeutic implications. Semin Thromb Hemost 32 : 174-207, 2006

- Mizutani T, Goldberg HI, Parr J, Harper C, Thompson CJ : Cerebral dissecting aneurysm and intimal fibroelastic thickening of cerebral arteries. Case report. J Neurosurg 56: 571-576, 1982
- Nass R, Hays A, Chutorian A : Intracranial dissecting aneurysms in childhood. Stroke 13 : 204-207, 1982
- Nurden P, Bihour C, Smith M, Raymond JM, Nurden AT : Platelet activation and thrombosis : studies in a patient with essential thrombocythemia. Am J Hematol 51 : 79-84, 1996
- O'Dwyer JA, Moscow N, Trevor R, Ehrenfeld WK, Newton TH : Spontaneous dissection of the carotid artery. Radiology 137 : 379-385, 1980
- Pezzini A, Del Zotto E, Archetti S, Negrini R, Bani P, Albertini A, et al. : Plasma homocysteine concentration, C677T MTHFR genotype, and 844ins68bp CBS genotype in young adults with spontaneous cervical artery dissection and atherothrombotic stroke. Stroke 33 : 664-669, 2002
- Piepgras DG, McGrail KM, Tazelaar HD : Intracranial dissection of the distal middle cerebral artery as an uncommon cause of distal cerebral artery aneurysm. Case report. J Neurosurg 80: 909-913, 1994
- 21. Ramsey TL, Mosquera VT : Dissecting aneurysm of the middle cerebral artery. Ohio Med 44 : 168-170, 1948
- Schievink WI : Spontaneous dissection of the carotid and vertebral arteries. N Engl J Med 344 : 898-906, 2001
- Scott GE, Neubuerger KT, Denst J: Dissecting aneurysms of intracranial arteries. Neurology 10: 22-27, 1960
- Senter HJ, Sarwar M : Nontraumatic dissecting aneurysm of the vertebral artery. Case report. J Neurosurg 56: 128-130, 1982
- 25. Vila N, Millán M, Ferrer X, Riutort N, Escudero D : Levels of alpha1-antitrypsin in plasma and risk of spontaneous cervical artery dissections : a case-control study. Stroke 34 : E168-E169, 2003
- Waga S, Fujimoto K, Morooka Y : Dissecting aneurysm of the vertebral artery. Surg Neurol 10 : 237-239, 1978
- Wilkinson IM : The vertebral artery. Extracranial and intracranial structure. Arch Neurol 27 : 392-396, 1972
- 28. Wolman L: Cerebral dissecting aneurysms. Brain 82: 276-291, 1959
- Yonas H, Agamanolis D, Takaoka Y, White RJ : Dissecting intracranial aneurysms. Surg Neurol 8: 407-415, 1977