





pISSN 2384-1095 eISSN 2384-1109



Technical Note

Received: December 6, 2016 Revised: February 16, 2017 Accepted: March 7, 2017

Correspondence to:

Joon-Yong Jung, M.D. Department of Radiology, Seoul St. Mary's Hospital, College of Medicine, The Catholic University of Korea, 222 Banpo-daero, Seocho-gu, Seoul 06591, Korea. **Tel.** +82-2-2258-1449 **Fax.** +82-2-599-6771 **E-mail:** jjdragon112@gmail.com

This is an Open Access article distributed under the terms of the Creative Commons Attribution Non-Commercial License (http://creativecommons.org/licenses/ by-nc/3.0/) which permits unrestricted non-commercial use, distribution, and reproduction in any medium, provided the original work is properly cited.

Copyright © 2017 Korean Society of Magnetic Resonance in Medicine (KSMRM)

Measurement and Compensation of Respiration–Induced BO Variations in Lumbar Spine Bone Marrow Fat Quantification

Yoonho Nam, Eojin Hwang, Joon-Yong Jung

Department of Radiology, Seoul St. Mary's Hospital, College of Medicine, The Catholic University of Korea, Seoul, Korea

Purpose: To investigate and compensate the effects of respiration-induced BO variations on fat quantification of the bone marrow in the lumbar spine.

Materials and Methods: Multi-echo gradient echo images with navigator echoes were obtained from eight healthy volunteers at 3T clinical scanner. Using navigator echo data, respiration-induced BO variations were measured and compensated. Fat fraction maps were estimated using T2*-IDEAL algorithm from the uncompensated and compensated images. For manually drawn bone marrow regions, the estimated BO variations and the calculated fat fractions (before and after compensations) were analyzed.

Results: An increase of temporal BO variations from inferior level to superior levels was observed for all subjects. After compensation using navigator echo data, the effects of the BO variations were reduced in gradient echo images. The calculated fat fractions show significant differences (P < 0.05) in L1 and L3 between the uncompensated and the compensated.

Conclusion: The results of this study raise the need for considering respirationinduced BO variations for accurate fat quantification using gradient echo images in the lumbar spine. The use of navigator echo data can be an effective way for the reduction of the effects of respiratory motion on the quantification.

Keywords: Marrow fat; Lumbar spine; IDEAL; Respiration; BO navigator; Physiological noise

INTRODUCTION

Fat fraction of the bone marrow has been suggested as an important quantitative parameter in the assessment of treatment response and determination of the benignity in oncologic imaging (1, 2) or in the investigation into the association between bone health and bone marrow adiposity (3-5). Therefore, accurate fat quantification is a prerequisite for the fat fraction to be established as a reliable imaging biomarker. For this purpose, a MR spectroscopy (MRS) has been widely studied, and these studies demonstrated the potential clinical utilities of the bone marrow fat quantifications (4, 6). Although MRS has been considered as a non-invasive standard fat fraction

measurement tool, a spatial coverage is limited due to its time consuming spectral encoding process. Recently, multiecho spoiled gradient echo (GRE) based fat guantification methods have been suggested to resolve this limitation because these methods have fast scan time and wide volume coverage (7, 8). However, these GRE-based methods are inherently susceptible to spatial and temporal BO variations from various sources such as respiration, cardiac pulsation, and body motion. Among them, a respiratory motion is one potential obstacle to estimating reliable fat fraction in the spine region. Respiration induces BO field variations as well as physical motions. These variations make signal dispersions on both magnitude and phase images, and may hamper accurate fat quantification from gradient echo data. A recent 3T study has reported that BO variations between inspired and expired conditions were measured up to 74 Hz in the cervical spine (9).

In this study, we investigate the effects of respirationinduced BO variations on fat quantification of the bone marrow in the lumbar spine using the modified multi-echo GRE sequence. Furthermore, we compensate these effects using simultaneously acquired navigator echoes.

MATERIALS AND METHODS

Eight healthy volunteers (6 male and 2 female, mean age = 24 years, and age range = 21-30; IRB-approved) were scanned at 3T clinical scanner (Verio, Siemens, Erlangen, Germany). For bone marrow fat quantification, 3D multiecho GRE was acquired with following parameters: TR = 17 ms, # of echoes = 7, first echo time = 1.7 ms, echo spacing = 1.7 ms, 7th echo was used as a 1D (superior to inferior direction) navigator without phase encoding, flip angle =

iMRI

 10° , voxel size = $1.2 \times 1.2 \times 2.4 \text{ mm}^3$, readout bandwidth = 704 Hz/px, 48 sagittal slices, scan time = 2 min. Bipolar readout gradients were used for acquisition efficiency and phase/magnitude errors due to bipolar acquisitions were corrected before fat quantification (10). Figure 1 summarizes the pulse sequence diagram used in this study.

Temporal B0 variations in the readout direction (superior to inferior) were estimated by calculating phase differences between navigator echoes after 1D Fourier transform. Before calculation, navigator echo data were low-pass filtered (0 to 2 Hz) temporally to reduce high-frequency variations (not related to respiration). By the aid of the reconstructed images (1st to 6th echoes), each vertebral level (from L1 to L5) was manually defined in the navigator echo data (Fig. 2). For each vertebral level, the standard deviation of temporal B0 variations and the difference of maximum and minimum B0 variations were calculated for comparison. By utilizing the estimated B0 variations in the readout direction, each k-space line was compensated before 3D Fourier transform according to the following equation (11–13):

$$K_{\text{compensated}} (N, k_x, \text{TE}) = \text{iFFT (LPF (FFT (K (N, k_x, \text{TE})))} \\ \cdot \exp^{-i(\Delta \phi(N, x)\text{TE})/\text{TE}_{nav}})$$
[1]

where K (N, Kx, TE) is the k-space line of Nth TR at each echo time, FFT is the Fourier transform, iFFT is the inverse Fourier transform, LPF is a low pass filtering, and $\Delta \emptyset$ (N, x) is a phase difference between Nth TR and 1st TR in the readout direction.

For both uncompensated and compensated complex images, fat quantification was performed using T2*-IDEAL technique with 6 echoes (8) We used six echoes for both T2* and fat fraction rather than three echoes because previous studies have shown the improved fat fraction estimation

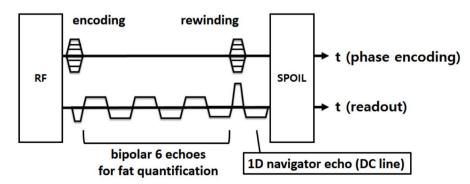

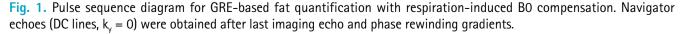

iMRI

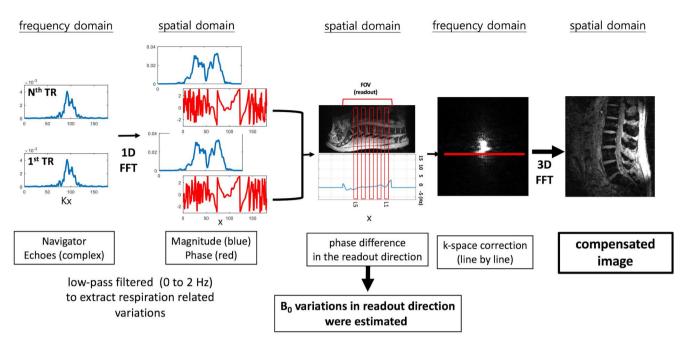

Fig. 2. Processing steps for navigator echo compensation. Each k-space line was compensated by phase differences (relative to 1st TR) in the readout direction.

when six-echo is applied in GRE-based fat quantification (14-16). Assuming identical T2* decay for both water and fat, the signal from a voxel including water and fat can be represented as:

$$s(t) = (W + Fe^{i2\pi\Delta ft}) e^{i2\pi\phi t} e^{-t/T2^*}$$
 [2]

where W and F are the amount of water and fat, Δf is the chemical shift difference between water and fat, Ψ is the B0 field inhomogeneity. Total 4 unknowns (W, F, Ψ , and T2*) were estimated using the iterative water and fat decomposition algorithm (8), then fat fraction was calculated as follows:

Fat fraction (%) =
$$100*F / (W+F)$$
 [3]

where W is the amount of water and F is the amount of fat, respectively.

Vertebral region of interests (ROIs) were manually drawn on the magnitude images, and then ROI-averaged fat fractions were calculated for five vertebral levels. For results of 8 subjects, a pair-wise Student's t-test was performed to determine statistical significance between the uncompensated and compensated. A P-value of 0.05 or smaller was considered statistically significant for statistical analysis.

RESULTS

Figure 3 shows the estimated B0 variations from navigator echo data. A representative temporal fluctuation of a healthy volunteer showed an increase of B0 variations from L5 to L1 as shown in Figure. 3B. This increase was observed for all eight subjects. The results showed relatively high variations in the vertebral levels close to lungs such as L1 and L2, whereas relatively small fluctuations were observed in the lower vertebral levels (L4 and L5). In eight healthy volunteers, the standard deviations of temporal B0 variations (Hz) were 5.1 ± 1.1 , 3.4 ± 0.8 , 3.0 ± 1.0 , $2.3 \pm$ 1.0 and 1.8 ± 0.7 for L1, L2, L3, L4 and L5, respectively. The difference of maximum and minimum B0 variations (Hz) were 22.2 ± 2.8 , 15.1 ± 3.5 , 12.6 ± 4.3 , 10.0 ± 3.8 and 10.1 ± 3.7 for L1, L2, L3, L4 and L5, respectively.

These BO variations result in signal dispersions in gradient echo images, particularly, in late TE images. After compensation using navigator echo data, the effects of the BO variations were reduced in magnitude images, particularly in L1 (red dotted circle in Fig. 4A). Similar difference patterns can be observed in the calculated fat fraction maps (Fig. 4B). For eight healthy volunteers, the means and standard deviations of the calculated fat fractions are displayed in Figure 5. The results showed significant differences (P < 0.05) in L1 and L3 between the

uncompensated and the compensated fat fractions (Fig. 5).

DISCUSSION

We have investigated the effects of respiration-induced B0 variations on fat quantification in the lumbar spine. In the lumbar spine, approximately 20 Hz temporal B0 variations were observed in the superior vertebral levels (L1 and L2) and 10 Hz variations were observed in the inferior vertebral levels (L4 and L5). Furthermore, we have demonstrated that the proposed compensation method based on navigator echo data can effectively reduce the signal dispersions in the lumbar spine GRE images. The fat fraction maps calculated from the uncompensated and the compensated GRE images also showed the significant differences in the superior levels (L1 and L3). These observations raise the need for considering respirationinduced BO variations for GRE-based fat quantification in the lumbar spine.

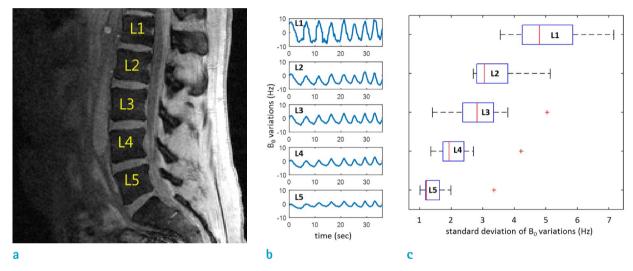

Fig. 3. (a) A representative six-echo combined magnitude image of a healthy volunteer (root sum of squares). (b) The estimated BO variations for 5 vertebral levels from a healthy volunteer. (c) Standard deviations of BO variations for all 8 volunteers.

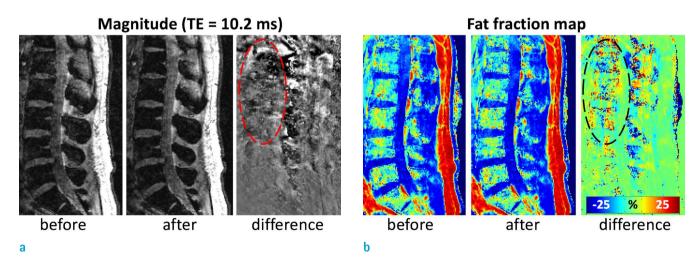

Fig. 4. Comparison of the uncompensated and compensated results. (a) The magnitude images at TE = 10.2 ms and (b) the estimated fat fraction maps.

iMRI

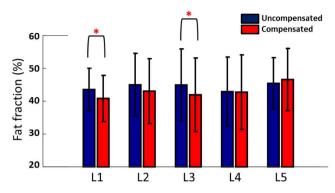

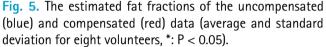

In this work, the respiration induced BO variations were measured and compensated using the navigator echo data along the readout direction. The readout direction used in this study was superior to inferior direction. This approach is reasonable because the effects of the respirations on the images are directly related to the distance from lungs. The use of navigator echo could increase the total scan time slightly. In this study, however, the additional duration due to navigator echo occupied only 2 ms in each repetition time.

The navigator echo of this study was placed at the last echo time rather than the first echo time due to fast T2* decay of the marrow regions. Although navigator echo signals could be noisy with increasing the number of echoes, relatively high signal to noise navigator echo signals were obtained at our echo time of navigator because no phase encodings were applied for navigator echo data. Previous study using dual navigator echoes (TE = 7.36 and 32.62 ms) has shown that the respiration-induced B0 variations estimated from two navigator echoes were not substantially different at sagittal imaging with superior to inferior readout direction (17).

This study has a few limitations. Firstly, validation for accuracy of the estimated fat fractions was absent in this study. The phantom experiments with known fat fractions and breathing simulations will be considered for this purpose. Second, the number of subjects was insufficient to reach a reliable statistically significant conclusion. Lastly, the participants were limited to a young healthy group and the imaging conditions did not include the various situations such as deep or sudden changes of subject breathing.

In conclusion, the use of navigator echo data can be an

effective way for the reduction of the effects of respiratory motion on the quantification of fat fraction because it requires a TR increase of only a few milliseconds. The proposed method may improve GRE-based fat quantification in the lumbar spine regions.

Acknowledgments

This work was supported by MR engineering study group in Korean Society of Magnetic Resonance in Medicine (KSMRM). This research was supported by Basic Science Research Program through the National Research Foundation of Korea (NRF) funded by the Ministry of Science, ICT & Future Planning (2014R1A1A1038210, 2016R1A6A3A01007677).

REFERENCES

- Ragab Y, Emad Y, Gheita T, et al. Differentiation of osteoporotic and neoplastic vertebral fractures by chemical shift {in-phase and out-of phase} MR imaging. Eur J Radiol 2009;72:125-133
- Padhani AR, Makris A, Gall P, Collins DJ, Tunariu N, de Bono JS. Therapy monitoring of skeletal metastases with wholebody diffusion MRI. J Magn Reson Imaging 2014;39:1049-1078
- Baum T, Yap SP, Dieckmeyer M, et al. Assessment of whole spine vertebral bone marrow fat using chemical shiftencoding based water-fat MRI. J Magn Reson Imaging 2015;42:1018-1023
- 4. Li X, Kuo D, Schafer AL, et al. Quantification of vertebral bone marrow fat content using 3 Tesla MR spectroscopy: reproducibility, vertebral variation, and applications in osteoporosis. J Magn Reson Imaging 2011;33:974-979
- Rosen CJ, Ackert-Bicknell C, Rodriguez JP, Pino AM. Marrow fat and the bone microenvironment: developmental, functional, and pathological implications. Crit Rev Eukaryot Gene Expr 2009;19:109–124
- Schellinger D, Lin CS, Fertikh D, et al. Normal lumbar vertebrae: anatomic, age, and sex variance in subjects at proton MR spectroscopy--initial experience. Radiology 2000;215:910-916
- 7. Ma J. Dixon techniques for water and fat imaging. J Magn Reson Imaging 2008;28:543-558
- 8. Yu H, McKenzie CA, Shimakawa A, et al. Multiecho reconstruction for simultaneous water-fat decomposition and T2* estimation. J Magn Reson Imaging 2007;26:1153-1161
- 9. Verma T, Cohen-Adad J. Effect of respiration on the BO

field in the human spinal cord at 3T. Magn Reson Med 2014;72:1629-1636

- 10. Yu H, Shimakawa A, McKenzie CA, et al. Phase and amplitude correction for multi-echo water-fat separation with bipolar acquisitions. J Magn Reson Imaging 2010;31:1264-1271
- Hu X, Kim SG. Reduction of signal fluctuation in functional MRI using navigator echoes. Magn Reson Med 1994;31:495-503
- Wen J, Cross AH, Yablonskiy DA. On the role of physiological fluctuations in quantitative gradient echo MRI: implications for GEPCI, QSM, and SWI. Magn Reson Med 2015;73:195-203
- Nam Y, Kim DH, Lee J. Physiological noise compensation in gradient-echo myelin water imaging. Neuroimage 2015;120:345-349
- 14. Yoo YH, Kim HS, Lee YH, et al. Comparison of Multi-Echo

Dixon Methods with Volume Interpolated Breath-Hold Gradient Echo Magnetic Resonance Imaging in Fat-Signal Fraction Quantification of Paravertebral Muscle. Korean J Radiol 2015;16:1086-1095

- 15. Kang BK, Yu ES, Lee SS, et al. Hepatic fat quantification: a prospective comparison of magnetic resonance spectroscopy and analysis methods for chemical-shift gradient echo magnetic resonance imaging with histologic assessment as the reference standard. Invest Radiol 2012;47:368-375
- Yokoo T, Shiehmorteza M, Hamilton G, et al. Estimation of hepatic proton-density fat fraction by using MR imaging at 3.0 T. Radiology 2011;258:749-759
- Lee H, Nam Y, Han D, Gho SM, Kim DH. SWI of the cervical-spinal cord with respiration noise correction using navigator echo. ISMRM 23rd Annual Meeting & Exhibition, Toronto, Ontario, Canada. 30 May-5 June, 2015, #1727