



pISSN 2384-1095 eISSN 2384-1109



Contralateral Internal Mammary Lymphadenopathy Mimicking Metastasis in a Patient with a History of Breast Cancer and Prior Interstitial Mammoplasty by Paraffin Injection: MRI, PET-CT, and Pathological Findings

Kyung Jin Nam¹, Ki Seok Choo¹, Jee Yeon Kim²

¹Department of Radiology, Pusan National University Yangsan Hospital, Pusan National University School of Medicine, Gyeongnam, Korea ²Department of Pathology, Pusan National University Yangsan Hospital, Pusan National University School of Medicine, Gyeongnam, Korea

Case Report

Received: October 5, 2018 Revised: October 31, 2018 Accepted: November 1, 2018

Correspondence to:

Ki Seok Choo, M.D. Department of Radiology, Pusan National University Yangsan Hospital, Pusan National University School of Medicine, 20, Geumo-ro, Mulgeum-eup, Yangsan-si, Gyeongnam 50612, Korea. **Tel.** +82-55-360-1840 **Fax.** +82-55-360-1848

E-mail: kschoo0618@naver.com

This is an Open Access article distributed under the terms of the Creative Commons Attribution Non-Commercial License (http://creativecommons.org/licenses/ by-nc/3.0/) which permits unrestricted non-commercial use, distribution, and reproduction in any medium, provided the original work is properly cited.

Copyright © 2018 Korean Society of Magnetic Resonance in Medicine (KSMRM) Foreign body injections into breasts may produce foreign body reactions, fibrosis, and local swelling of involved lymph nodes, which can be misdiagnosed as metastasis or malignancy. Here, the authors report MR imaging, PET-CT imaging, and pathologic findings of contralateral internal mammary lymphadenopathy suspicious of breast cancer metastasis in a 58-year-old woman with history of left breast cancer, and previous interstitial mammoplasty by paraffin injection in both breasts.

Keywords: Paraffin; Lymphadenopathy; Internal mammary lymph nodes; Breast cancer metastasis; Magnetic resonance imaging (MRI); Positron emission tomography-computed tomography (PET-CT)

INTRODUCTION

Foreign body injections into breasts may produce local swelling of involved lymph nodes, which may be misdiagnosed as metastasis or malignancy (1). Contralateral internal mammary paraffin lymphadenopathy, mimicking breast cancer metastasis has not been described. Here, we report the case of a 58-year-old woman with history of interstitial mammoplasty via paraffin injection in both breasts, that presented with contralateral internal mammary lymphadenopathy, suspicious of breast cancer metastasis by magnetic resonance imaging (MRI) and positron emission tomography-computed tomography (PET-CT).

CASE REPORT

The 58-year-old woman concerned had history of liquid paraffin injection in both

iMRI

breasts 10 years previously, and had been diagnosed 2 years previously with left breast cancer and undergone left skin-sparing mastectomy, and left axillary lymph node dissection. Following complete tumor removal, bilateral breast reconstruction with submuscular silicone implants was performed. During surgery, most paraffinoma in both breasts was removed. Histopathological report of the left breast was invasive ductal carcinoma, not otherwise specified, of Bloom-Richardson grade 3, and 17 of 25 lymph nodes showed macrometastasis with extracapsular extension. TNM staging was $pT_2N_3M_x$, and after surgery, she received adjuvant chemotherapy.

She was followed routinely by her oncologist for 2 years, with no evidence of breast cancer local recurrence or metastasis. However, she underwent breast MRI during

routine follow-up a month prior to this presentation. Axial contrast-enhanced T1-weighted breast MR images showed two abnormally enlarged lymph nodes (0.8-cm and 1.0-cm) at the right first and third intercostal spaces (Fig. 1a, b). PET-CT was performed for further evaluation, and axial images showed increased ¹⁸F-fluorodeoxyglucose (FDG) uptake, confined to the same right internal mammary lymph nodes not observed in pre-operative PET-CT scan (Fig. 1c, d). SUV max values of two enlarged nodes were 1.6 and 3.2, respectively, and both were suspicious for breast cancer metastasis based on MRI and PET-CT findings. Nodes were not accessible by imaging guided percutaneous techniques, and thus, biopsy was performed by single-port video-assisted thoracoscopy. Biopsy specimen showed drained lipoid droplets into the lymph node. Multiple empty spaces

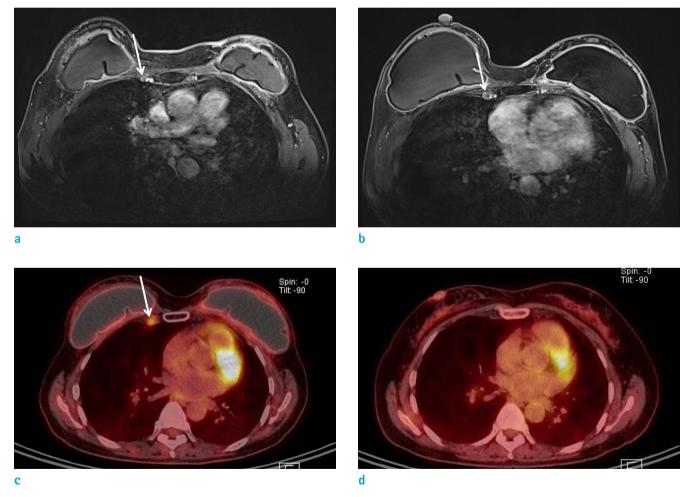

Fig. 1. A 58-year-old woman with history of left breast cancer, and previous interstitial mammoplasty via paraffin injection in both breasts. (a, b) Axial contrast-enhanced T1-weighted breast MR images showing two enlarged lymph nodes (0.8-cm and 1.0-cm) at the right first, and third intercostal spaces (arrows). (c) Axial PET-CT image showing increased FDG uptake, confined to the same right internal mammary lymph nodes (arrow). (d) Pre-operative axial PET-CT image at the same anatomical level as in (c) showing no FDG uptake.

iMRI

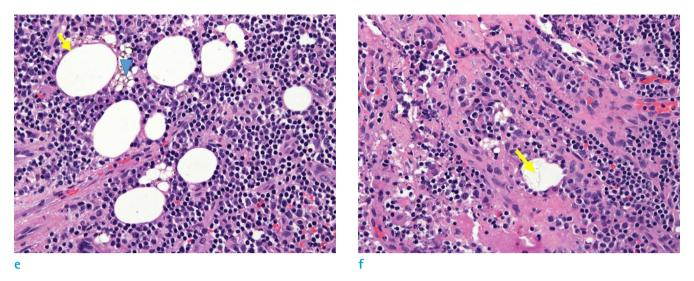

Fig. 1. (e) Photomicrograph of histopathological specimen showing drained lipoid droplets, into the lymph node. Multiple empty spaces show a relatively thick and fibrotic wall (arrow). Macrophages with microvesicles, are also dispersed in the lymph node (arrowhead) (Hematoxylin & Eosin staining, × 400). (f) Photomicrograph of histopathological specimen, showing refractile material in empty cystic spaces (arrow) (Hematoxylin & Eosin staining, × 400).

containing fragments of refractile unstained material, showed a relatively thick and fibrotic wall. Macrophages with microvesicles were also dispersed in the lymph node (Fig. 1e, f). The picture was consistent with pathology of paraffin lymphadenopathy.

DISCUSSION

Interstitial mammoplasty by liquid paraffin injection, was used in the early 1900s until silicone was introduced (2). However, this method had serious complications, including local granulomatous reactions, material-induced mastitis, foreign body reactions, fibrosis, material migration, and autoimmune reactions (3). In addition, liquid paraffin was reported to interfere with physical examinations, mammography, and ultrasonography (4, 5). Dynamic contrast enhanced MR imaging is a reliable imaging modality, in patients with foreign body injection (6).

Contralateral internal mammary silicone lymphadenopathy, as a complication of breast prosthesis implantation, has been described twice in literature (7, 8).

This case demonstrates that in a patient with disrupted lymph drainage due to prior mastectomy and axillary node dissection for breast cancer, paraffin particles in breast parenchyma can migrate to internal mammary lymph nodes that imitate cancer metastasis. Although FDG positive lesions have high likelihood of harboring malignancy, false-positive uptake is not uncommon, and differential diagnosis of such lesions includes infection, inflammation, and granulomatous, including foreign body, related changes (9). Lymphadenopathy in patients with history of breast cancer raises concern of recurrence, and warrants prompt evaluation to prevent delays in diagnosis and treatment. Enlarged internal mammary nodes present a diagnostic challenge, due to interference by foreign body granuloma induced by paraffin injection on ultrasound, inaccessibility, and sample errors associated with imaging guided percutaneous needle biopsy (1). Video-assisted thoracoscopy provides reliable means of achieving accurate diagnosis.

In conclusion, we report a rare case of contralateral internal mammary paraffin lymphadenopathy suspicious of breast cancer metastasis, in a patient with history of breast cancer and previous interstitial mammoplasty by paraffin injection in both breasts.

REFERENCES

- 1. Kao CC, Rand RP, Holt CA, Pierce RH, Timmons JH, Wood DE. Internal mammary silicone lymphadenopathy mimicking recurrent breast cancer. Plast Reconstr Surg 1997;99:225-229
- 2. Cronin TD, Gerow FJ. Augmentation mammoplasty: a new "natural feel" prosthesis. In Broadbent TR, American

iMRI

Association of Plastic Surgeons, American Society of Plastic and Reconstructive Surgeons, International Confederation for Plastic Surgery, Transactions of the International Society of Plastic Surgeons. Transactions of the Third International Congress of Plastic and Reconstructive Surgery. Amsterdam: Excerpta Medica Foundation, 1963:41-49

- 3. Cheung YC, Su MY, Ng SH, Lee KF, Chen SC, Lo YF. Lumpy silicone-injected breasts: enhanced MRI and microscopic correlation. Clin Imaging 2002;26:397-404
- 4. Yang WT, Suen M, Ho WS, Metreweli C. Paraffinomas of the breast: mammographic, ultrasonographic and radiographic appearances with clinical and histopathological correlation. Clin Radiol 1996;51:130-133
- 5. Erguvan-Dogan B, Yang WT. Direct injection of paraffin into the breast: mammographic, sonographic, and MRI features of early complications. AJR Am J Roentgenol 2006;186:888-894

- 6. Youk JH, Son EJ, Kim EK, et al. Diagnosis of breast cancer at dynamic MRI in patients with breast augmentation by paraffin or silicone injection. Clin Radiol 2009;64:1175-1180
- 7. Collado-Mesa F, Yepes M, Doshi P, Umar SA, Net J. Contralateral intramammary silicone lymphadenitis in a patient with an intact standard dual-lumen breast implant in the opposite reconstructed breast. J Radiol Case Rep 2013;7:24-31
- 8. Gil T, Mettanes I, Aman B, et al. Contralateral internal mammary silicone lymphadenopathy imitates breast cancer metastasis. Ann Plast Surg 2009;63:39-41
- 9. Soudack M, Yelin A, Simansky D, Ben-Nun A. Fluorodeoxyglucose--positive internal mammary lymph node in breast cancer patients with silicone implants: is it always metastatic cancer? Eur J Cardiothorac Surg 2013;44:79-82