

Steatocystoma multiplex: A case report of a rare entity

Nan-Young Shin¹, Ju Hee Kang², Jo-Eun Kim², Khantaly Symkhampa^{1,3}, Kyung-Hoe Huh¹,
Won-Jin Yi¹, Min-Suk Heo^{1,*}, Sam-Sun Lee¹, Soon-Chul Choi¹

¹Department of Oral and Maxillofacial Radiology and Dental Research Institute, School of Dentistry, Seoul National University, Seoul, Korea

²Department of Oral and Maxillofacial Radiology, Seoul National University Dental Hospital, Seoul, Korea

³Division of Oral and Maxillofacial Radiology, Department of Basic Science, Faculty of Dentistry, University of Health Sciences, Vientiane, Laos

ABSTRACT

Steatocystoma multiplex is an uncommon benign skin disease, which typically manifests as numerous intradermal cysts that can be scattered anywhere on the body. Although usually asymptomatic, it can be significantly disfiguring. One type of steatocystoma multiplex is known to be associated with the autosomal dominant inheritance of a mutation in the gene coding for keratin 17 (*KRT17*). In such cases, it is often concurrent with other developmental abnormalities of the ectoderm-derived tissues, such as the nails, hair, and teeth. To the best of our knowledge, few cases have been reported of steatocystoma multiplex of the oral and maxillofacial region. This report describes a case of steatocystoma multiplex of both sides of the neck and multiple dental anomalies, with a focus on its clinical, radiological, and histopathological characteristics, as well as the possibility that the patient exhibited the familial type of this condition. (*Imaging Sci Dent* 2019; 49: 317-21)

KEY WORDS: Steatocystoma Multiplex; Computed Tomography; Keratin-17

Steatocystoma multiplex is a rare benign subcutaneous disease characterized by multiple dermal cyst-like lesions derived from the pilosebaceous glands. Its pathogenesis remains unclear, but it is predominantly referred to as a hamartomatous malformation of the pilosebaceous duct junction.¹ Steatocystoma multiplex is most commonly diagnosed in adolescence or early adulthood;² however, it has been reported as early as birth³ and in patients as old as 78 years old.⁴ The condition appears to lack any sex or race predilection.⁵ Although usually asymptomatic, it can cause patients social stress related to their appearance if the lesions are numerous or large, especially on the face and neck. Some cases are sporadic; however, an autosomal dominant inherited type associated with mutations of the gene coding for keratin 17 (*KRT17*) has also been described.⁶

Steatocystoma multiplex was first mentioned in a case report published by Jamieson in 1873 involving numerous cutaneous cysts scattered throughout the body.⁷ This condition has mainly been reported on the trunk and the proximal extremities, though it has been described as occurring on the oral mucosa⁸ as well. Few previous studies have reported lesions of the head and neck area concurrent with other characteristics resembling ectodermal dysplasia, especially with regard to their radiographic imaging features.

This report aimed to describe a case of steatocystoma multiplex on the cervical area concurrent with several dental anomalies, with a focus on its clinical, radiological, and histopathological characteristics, as well as the possibility that this condition was inherited.

Case Report

A 32-year-old man was referred to Seoul National University Dental Hospital for further evaluation and treatment of bilateral nodular lesions of the neck that had been present for several months. He had visited a local plastic

Received September 1, 2019; Revised September 17, 2019; Accepted September 23, 2019

*Correspondence to: Prof. Min-Suk Heo

Department of Oral and Maxillofacial Radiology and Dental Research Institute,
School of Dentistry, Seoul National University, 101 Daehak-ro, Jongno-gu, Seoul
03080, Korea

Tel) 82-2-2072-3016, E-mail) hmslsh@snu.ac.kr

Copyright © 2019 by Korean Academy of Oral and Maxillofacial Radiology

This is an Open Access article distributed under the terms of the Creative Commons Attribution Non-Commercial License (<http://creativecommons.org/licenses/by-nc/3.0>)
which permits unrestricted non-commercial use, distribution, and reproduction in any medium, provided the original work is properly cited.

Imaging Science in Dentistry · pISSN 2233-7822 eISSN 2233-7830

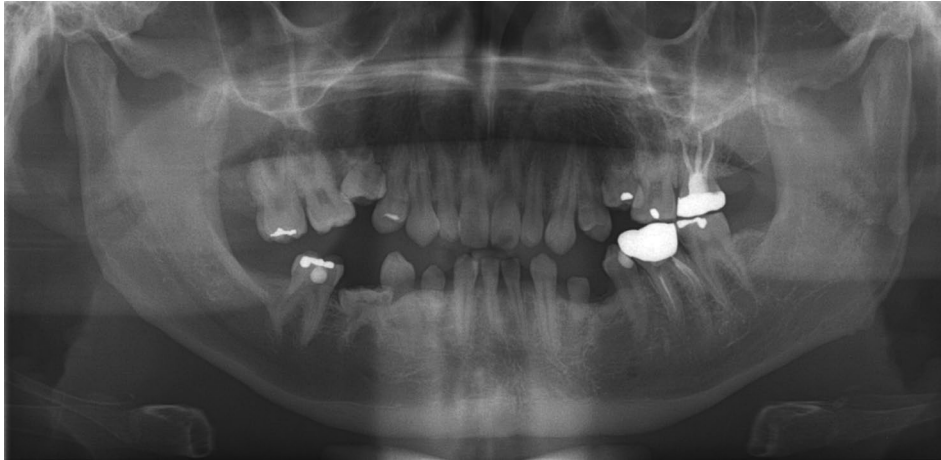

Fig. 1. A panoramic radiograph shows multiple examples of abnormal dentition, as follows: prolonged retention and submergence of the maxillary deciduous second molars on both sides and the mandibular deciduous second molar on the right side; absence of the maxillary second premolars on both sides, as well as 2 mandibular incisors on both sides and 1 mandibular molar on the right side; and microdontia of the maxillary lateral incisors on both sides and 2 mandibular premolars on both sides.

surgery clinic with a chief complaint of a large lesion and pain in the right cervical area. Documentation from the clinic stated that he had only agreed to a drainage procedure and had refused surgery to remove the lesions. According to the patient, the pain and swelling had subsided as a result of the aspiration performed during his visit to the clinic. Additionally, while the patient had an operative history of cardiac septal defect repair performed when he was 10 months old, he gave no family history associated with skin lesions like those that he exhibited.

Panoramic radiography showed abnormal dentition. First, the deciduous second molars were in a state of prolonged retention and submergence on both sides of the maxilla and the right side of the mandible. Second, multiple permanent teeth were missing, including the maxillary second premolars on both sides and 2 mandibular incisors on both sides and 1 mandibular molar on the right side. Finally, microdontia of 2 maxillary lateral incisors (peg lateral incisors) and 2 mandibular premolars was observed (Fig. 1).

To accurately evaluate the soft-tissue lesions, contrast-enhanced computed tomography (CECT) was performed. The images revealed multiple well-defined round to ovoid, smooth or scalloped, nodular lesions with diameters ranging from 2 to 20 mm in the subcutaneous layer on both sides of the cervical region. The internal structure showed fat attenuation on the level of -110 to -100 Hounsfield units (HU) and some lobulation. Additionally, the large lesion of the right upper neck, where the patient experienced the pain, displayed peripheral enhancement with mild swelling, suggesting that it was accompanied by inflammation. The epidermis of that lesion was elevated, and the adjacent platysma muscle and external jugular vein were displaced medially (Fig. 2). In other words, the

benign lesion exerted a pushing force on adjacent structures. Based on these radiographic findings, the initial diagnosis was lipomatosis.

For microscopic examination, excisional biopsy was performed on a lesion ($7 \times 5 \times 4$ mm) on the right side of the neck, and hematoxylin and eosin staining was used. The histological finding was a subcutaneous cystic lesion containing sebum-like material. At the lowest magnification ($\times 12.5$), a cavity surrounded by a thin epithelial lining that formed part of the cyst wall was observed. The middle magnification settings ($\times 40$ and $\times 100$) showed the specimen to have a wall lined by 3 to 5 layers of keratinized stratified squamous epithelium lacking a granular layer, and many sebaceous lobules were located very close to, as well as within, the cyst wall. In addition, a wavy luminal surface and sebum-like material or keratin debris were detected. The highest magnification ($\times 400$) showed numerous lobules of pilosebaceous glands on the cyst wall. The granular layer was completely absent (Fig. 3). Accordingly, the analysis resulted in a diagnosis of steatocystoma multiplex.

The patient revisited with bleeding of the above-mentioned large lesion of the right neck 6 months after the biopsy. The aspiration contained serous fluid, blood, and sebum-like material. His discomfort was relieved with medication a few days later, and he required no further visits.

Discussion

Steatocystoma multiplex consists of benign cystic lesions derived from the sebaceous glands. The lesions are macroscopically smooth and uniform with a size of a few millimeters to centimeters along the long axis. Their col-

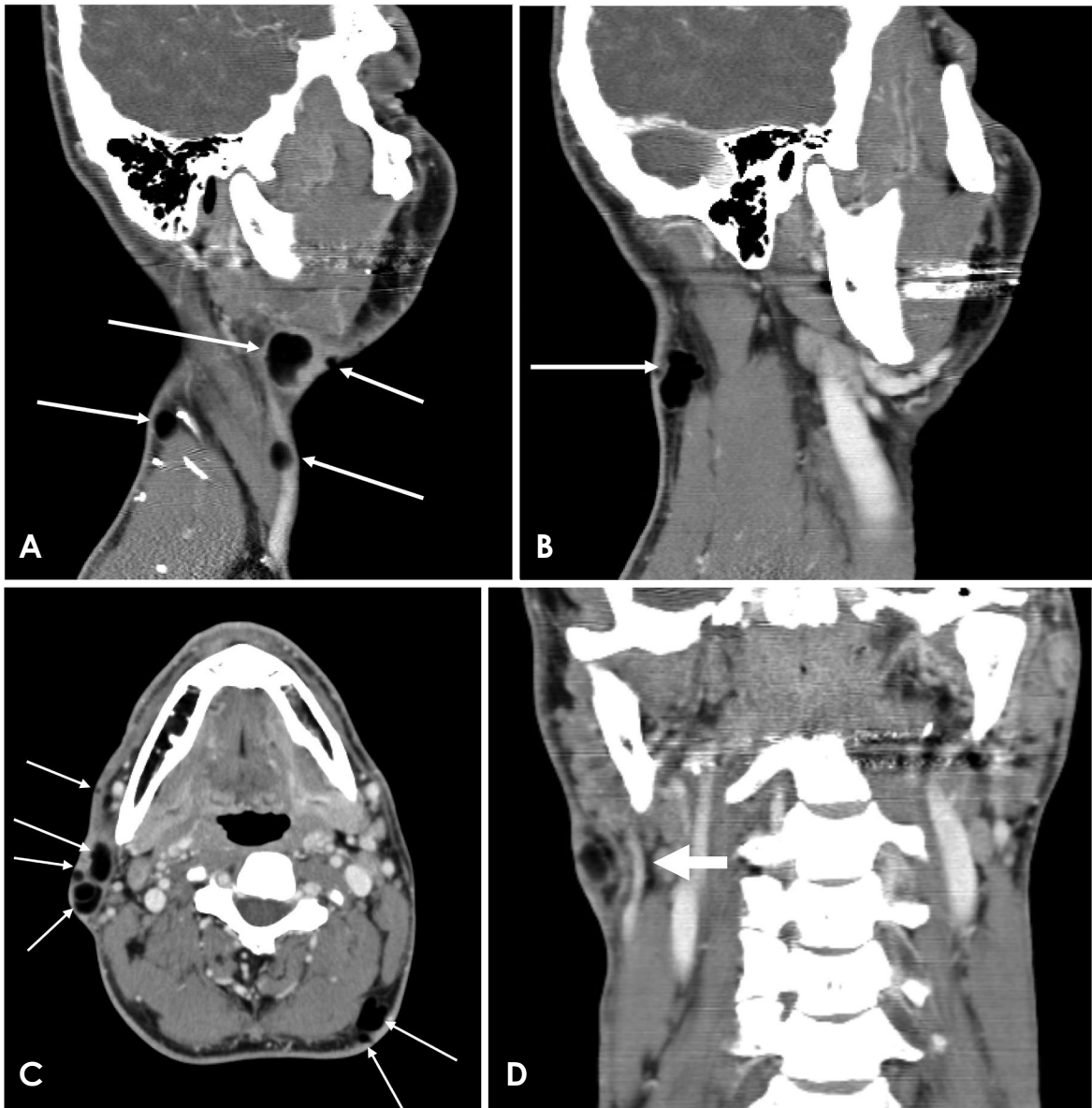

Fig. 2. Contrast-enhanced computed tomographic imaging features of steatocystoma multiplex of the bilateral cervical subcutaneous area. A. A sagittal image shows multiple well-defined round to ovoid, smooth-surfaced lesions of the right side (arrows). The internal density (-110 to -100 Hounsfield units) corresponds to fat attenuation. In the periphery of the largest lesion shown in the image, mild swelling with minimal enhancement is visible. B. A sagittal image reveals a scalloped lesion of the left side in the posterior cervical area (arrow). C. An axial image reveals lateral cervical lesions of the right side and posterior cervical lesions of the left side (arrows). The second lesion from the front on the right side shows peripheral enhancement with mild swelling, which is consistent with the largest lesion shown in A. The right rearmost lesion exhibits internal lobulation. D. A coronal image reveals that the epidermis is elevated, and the adjacent platysma muscle and external jugular vein are displaced medially by the lesion on the right side (thick arrow).

or is usually whitish or yellowish, which likely reflects sebum-like material in the cystic cavity. Therefore, small lesions can be clinically confused with acne conglobata or milia. Furthermore, it is difficult to differentiate steatocystoma multiplex from some dermal cystic lesions of different origin, such as dermoid/epidermoid cysts, multiple lipomas, and xanthomatosis, on the basis of CECT

imaging findings, as these types of lesions are also characterized by low internal attenuation.⁹

Histopathologically, steatocystoma is defined as a dermal cystic lesion containing sebum or sebum-like material and keratin debris, characterized by lobules originating from sebaceous glands, and lacking a granular layer. These features are critical to distinguish steatocystoma

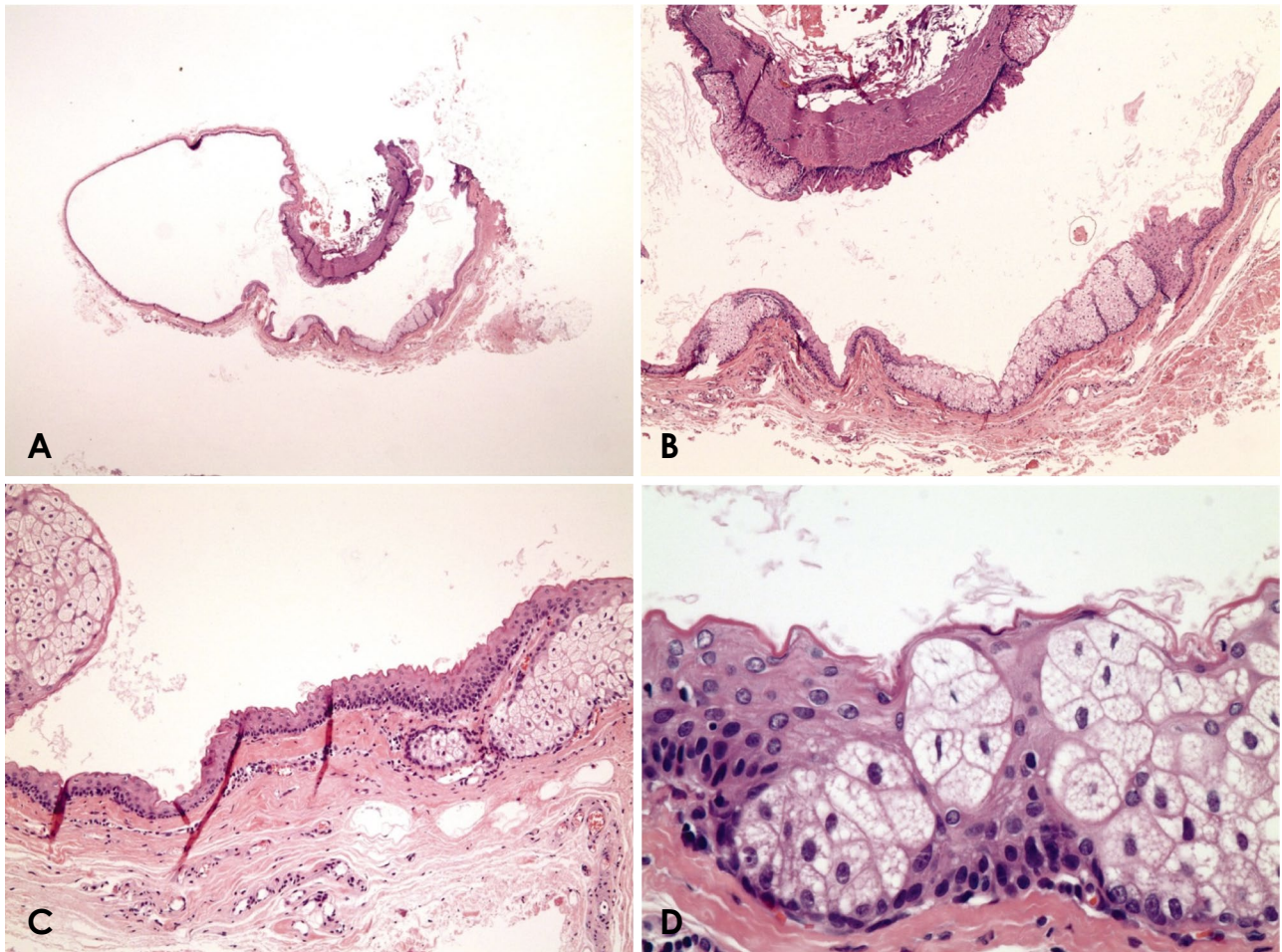

Fig. 3. Histological findings of the excisional biopsy specimen. A. Overall view of the biopsy specimen showing a cavity surrounded by a folded cyst wall in the subcutaneous tissue. The cyst is partially collapsed (H&E stain; original magnification, $\times 12.5$). B. The intramural sebaceous lobules and crenulated surface of the cyst wall are indicative of steatocystoma multiplex. The cavity contains small amounts of keratinous material (H&E stain; original magnification, $\times 40$). C. The wall is composed of 3 to 5 layers of squamous epithelium without a granular layer, and the luminal surface is wavy. Sebaceous lobules are located both very close to and within the cyst wall (H&E stain; original magnification, $\times 100$). D. The cyst wall consists of several layers of cuboidal squamous epithelial cells with abundant sebaceous lobules. The granular layer is completely absent. A wavy eosinophilic homogeneous cuticle is also evident (H&E stain; original magnification, $\times 400$).

from eruptive vellus hair cysts, which have a similar appearance, age of onset, and distribution pattern. An eruptive vellus hair cyst is formed by several layers of squamous cells, with vellus hairs as well as keratinous material in the cavity.^{10,11}

As mentioned, the familial form of steatocystoma multiplex has been described as a phenotypic variant of an autosomal dominant inherited disease associated with mutations of *KRT17*. Mutations of these genes have also been identified in patients with pachyonychia congenita type 2 (PC-2).¹² Pachyonychia congenita (PC) has 2 main types, PC-1 (the Jadassohn-Lewandowsky form) and PC-2 (the Jackson-Lawler form). Common clinical features of PC-2 include hypertrophic nail dystrophy, natal teeth, and hair

abnormalities.¹³ Individuals with PC-2 may also develop dermal cysts, including steatocystoma multiplex.¹⁴

In PC-2 patients, various dental anomalies - for instance, early primary tooth loss,¹³ natal or neonatal teeth,¹⁵ Hutchinson-like teeth,¹⁶ and friable adult teeth¹⁷ - are also commonly recognized. The congenital absence of secondary dentition with persistent partial primary dentition, which was exhibited by our patient, was first described by Gass et al.¹⁸ They reported the identification via DNA analysis of a missense mutation in *KRT17* in the described patient and his sister. Gass et al. showed that the amino acid substitution was located in the 2B domain, not in the 1A domain, which is the typical site of the mutations involved in steatocystoma multiplex and PC-

2. That report can be said to extend the range of dental anomalies recognized in cases of PC-2.

Taken together, the features of our case were sufficient to suggest ectodermal dysplasia. Among them, association with *KRT17* mutations or PC-2 have been established for steatocystoma multiplex and the dental anomalies described above, while no such association has been established for cardiac septal defect. Unfortunately, in our case, the patient's family history was not obtained, and a genetic analysis was not conducted. Therefore, we cannot be certain that this case reflects a genetic condition; however, it certainly represents steatocystoma multiplex with dental anomalies.

Steatocystoma multiplex is a benign disease that typically does not cause any symptoms or discomfort. Therefore, it can be overlooked or excised simply for aesthetic reasons. It is likely that the pain that spurred the patient described herein to seek treatment stemmed from a secondary infection. However, since the possibility of a *KRT17* mutation cannot be excluded in cases presenting with multiple cysts consistent with steatocystoma multiplex, patients should be carefully examined with regard to family history and the presence of other ectodermal abnormalities, and a histological assessment should be performed as needed.

In conclusion, steatocystoma multiplex is an uncommon benign skin disease that is particularly rare in the head and neck region. Due to the high potential of association with a *KRT17* mutation, a biopsy is recommended. CECT is useful for defining the locations, shapes, internal structures, and effects on surrounding structures of these cyst-like lesions.

Conflicts of Interest: None

References

1. Plewig G, Wolff HH, Braun-Falco O. Steatocystoma multiplex: anatomic reevaluation, electron microscopy, and autoradiography. *Arch Dermatol Res* 1982; 272: 363-80.
2. Sonnenblick EB, Buchness MR, Austin JH. CT demonstration of steatocystoma multiplex. *J Comput Assist Tomogr* 1986; 10: 357-9.
3. Park YM, Cho SH, Kang H. Congenital linear steatocystoma multiplex of the nose. *Pediatr Dermatol* 2000; 17: 136-8.
4. Marzano AV, Tavecchio S, Balice Y, Polloni I, Veraldi S. Acral subcutaneous steatocystoma multiplex: a distinct subtype of the disease? *Australas J Dermatol* 2012; 53: 198-201.
5. Feinstein A, Friedman J, Schewach-Millet M. Pachyonychia congenita. *J Am Acad Dermatol* 1988; 19: 705-11.
6. Covello SP, Smith FJ, Sillevs Smitt JH, Paller AS, Munro CS, Jonkman MF, et al. Keratin 17 mutations cause either steatocystoma multiplex or pachyonychia congenita type 2. *Br J Dermatol* 1998; 139: 475-80.
7. Jamieson WA. Case of numerous cutaneous cysts scattered over the body. *Edinb Med J* 1873; 19: 223-5.
8. Olsen DB, Mostofi RS, Lagrotteria LB. Steatocystoma simplex in the oral cavity: a previously undescribed condition. *Oral Surg Oral Med Oral Pathol* 1988; 66: 605-7.
9. Kim SJ, Park HJ, Oh ST, Lee JY, Cho BK. A case of steatocystoma multiplex limited to the scalp. *Ann Dermatol* 2009; 21: 106-9.
10. Ohtake N, Kubota Y, Takayama O, Shimada S, Tamaki K. Relationship between steatocystoma multiplex and eruptive vellus hair cysts. *J Am Acad Dermatol* 1992; 26: 876-8.
11. Papakonstantinou E, Franke I, Gollnick H. Facial Steatocystoma multiplex combined with eruptive vellus hair cysts: a hybrid? *J Eur Acad Dermatol Venereol* 2015; 29: 2051-3.
12. Xiao SX, Feng YG, Ren XR, Tan SS, Li L, Wang JM, et al. A novel mutation in the second half of the keratin 17 1A domain in a large pedigree with delayed-onset pachyonychia congenita type 2. *J Invest Dermatol* 2004; 122: 892-5.
13. Smith FJ, Corden LD, Rugg EL, Ratnavel R, Leigh IM, Moss C, et al. Missense mutations in keratin 17 cause either pachyonychia congenita type 2 or a phenotype resembling steatocystoma multiplex. *J Invest Dermatol* 1997; 108: 220-3.
14. Moon SE, Lee YS, Youn JI. Eruptive vellus hair cyst and steatocystoma multiplex in a patient with pachyonychia congenita. *J Am Acad Dermatol* 1994; 30: 275-6.
15. Leachman SA, Kaspar RL, Fleckman P, Florell SR, Smith FJ, McLean WH, et al. Clinical and pathological features of pachyonychia congenita. *J Invest Dermatol Symp Proc* 2005; 10: 3-17.
16. Oh SW, Kim MY, Lee JS, Kim SC. Keratin 17 mutation in pachyonychia congenita type 2 patient with early onset steatocystoma multiplex and Hutchinson-like tooth deformity. *J Dermatol* 2006; 33: 161-4.
17. Zamiri M, McLean WH, Hodgins MB, Munro CS. Pachyonychia congenita type 2: abnormal dentition extending into adulthood. *Br J Dermatol* 2008; 159: 500-1.
18. Gass JK, Wilson NJ, Smith FJ, Lane EB, Mclean WH, Rytina E, et al. Steatocystoma multiplex, oligodontia and partial persistent primary dentition associated with a novel keratin 17 mutation. *Br J Dermatol* 2009; 161: 1396-8.