



# **Case Report**

Received: May 22, 2019 Revised: July 9, 2019 Accepted: July 29, 2019

#### Correspondence to:

Jeong Ah Hwang, M.D. Department of Radiology, Soonchunhyang University College of Medicine, Cheonan Hospital, 31 Soonchunhyang 6-gil, Dongnam-gu, Cheonan, 31151, Korea.

**Tel.** +82-41-570-3510 **Fax.** +82-41-589-6731 **E-mail:** jeongah.h09@gmail.com

This is an Open Access article distributed under the terms of the Creative Commons Attribution Non-Commercial License (http://creativecommons.org/licenses/by-nc/4.0/) which permits unrestricted non-commercial use, distribution, and reproduction in any medium, provided the original work is properly cited.

Copyright © 2019 Korean Society of Magnetic Resonance in Medicine (KSMRM)

# Left-Sided Cisterna Chyli: a Case Report on a Rare Normal Anatomic Structure

Jin Ho Seo, Jeong Ah Hwang, Hyeong Cheol Shin, Seung Soo Kim, Chan Ho Park, Hyoung Nam Lee

Department of Radiology, Soonchunhyang University College of Medicine, Cheonan Hospital, Cheonan, Korea

The cisterna chyli, a dilated lymphatic sac in the retrocrural space, is usually located to the right of the aorta. We report a case of a left-sided cisterna chyli, which was incidentally detected on the radiologic examinations of a preoperative workup for cholangiocarcinoma. Computed tomography (CT) and magnetic resonance (MR) images revealed a cisterna chyli measuring 2.5 cm in length in the left retrocrural space. The dilated lumbar lymphatics joined with the cisterna chyli, which was continuous with the left-sided thoracic duct. To the best of our knowledge, this is the second antemortem case of a left-sided cisterna chyli in literature. The cisterna chyli can mimic retrocrural lymphadenopathy, solid tumor with cystic degeneration, abscess or hematoma. The left-sided cisterna chyli should be referred to as a structure so as to be cautious in surgical approach.

Keywords: Cisterna chyli; Thoracic duct; Lymphatic abnormalities

#### INTRODUCTION

The cisterna chyli, a dilated lymphatic sac in the retrocrural space, is usually located to the right of the aorta. Although the cisterna chyli can be located to the left of the aorta, this normal anatomic variant has been rarely reported. We report a case of a left-sided cisterna chyli, which was incidentally detected on the computed tomography (CT) and magnetic resonance (MR) images.

### **CASE REPORT**

A 76-year-old man was referred to our hospital for jaundice and itching of the whole body. Laboratory workup showed an elevated serum level of total bilirubin (18.7 mg/dL) and carbohydrate antigen 19-9 (1489 U/mL). The differential diagnosis included bile duct obstruction from a malignant tumor, so a CT was performed. Contrast enhanced CT images revealed the Klatskin type II perihilar cholangiocarcinoma, and there were no significantly enlarged regional lymph nodes. However, there was a well-defined left retrocrural lesion that measured  $1.2 \times 1.4 \times 2.5$  cm (Fig. 1). It showed near-water attenuation without contrast enhancement and sat between the T12 and L1 vertebral

276 www.i-mri.org



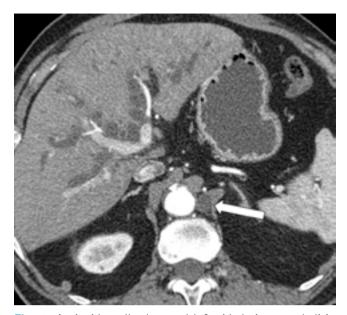

**Fig. 1.** An incidentally-detected left-sided cisterna chyli in a 76-year-old man. Contrast enhanced CT image showed a well-defined non-enhancing lesion (arrow) measuring 1.2 x 1.4 x 2.5 cm of near-water attenuation. It was located in the left retrocrural space between the T12 and L1 vertebral level.

level. MR imaging with MR cholangiopancreatography (MRCP) obtained for further workup of cholangiocarcinoma using 3.0 Tesla system. Respiratory-triggered coronal T2-weighted single-shot fast spine-echo image and breath-hold three-dimensional gradient and spin-echo (GRASE) MRCP image revealed that the left retrocrural lesion appeared as an elongated structure with uniform T2 high signal of its contents, similar to the cerebrospinal fluid (CSF) (Fig. 2). The lesion was consistent with a left-sided cisterna chyli joined by dilated lumbar lymphatics. The left-sided thoracic duct was continuous with the left-sided cisterna chyli, entering through the aortic hiatus of the diaphragm. On follow-up CT 6 months later, there was no change in the appearance of the left retrocrural lesion.

# DISCUSSION

The cisterna chyli is the initial prominent confluence of the thoracic duct, which receives the lumbar and intestinal lymphatic trunks. Classically, the cisterna chyli appears as a retrocrural dilated tubular structure of near-water

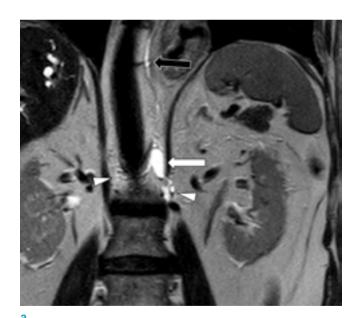

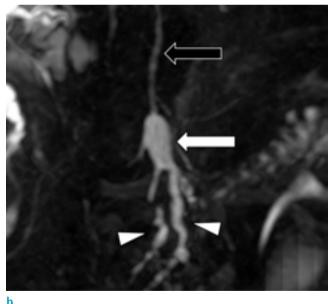

Fig. 2. MR coronal T2-weighted image (a) and coronal maximum intensity projection MR Cholangiopancreatography image (b) revealed dilated lumber lymphatics (arrowheads) converged to form a localized cystic structure demonstrating the classical appearance of a cisterna chyli (arrow). The cisterna chyli was situated in the left retrocrural space and was continuous with the left-sided thoracic duct (open arrows) at cephalad.

www.i-mri.org 277



attenuation that is less than 5 cm in length. It is located anterior to the vertebral bodies between T11 and L2, and usually lies to the right of the aorta (1). Approximately 50% of patients have a dominant right-sided thoracic duct that crosses over to the left around the T5-T6 vertebral bodies and terminates into the confluence of the left subclavian and internal jugular veins (1, 2). According to a previous study in Japan, a thoracic duct that ran its entire course along the left side was found in 1.0% of cadavers (1/104) (3). The left-sided cisterna chyli is the least common and rare compared with the bilateral cisterna chyli. To the best of our knowledge, there has been only one reported antemortem case of a left-sided cisterna chyli, which was detected incidentally on CT images during the preoperative workup in a 49-year-old man with gastric cancer (3).

Visualization of the cisterna chyli on the cross-sectional images is not rare. Kiyonaga et al. (4) reported that the cisterna chyli was observed on almost 100% of 1 mm-slice thickness axial and multiplanar reformatted CT images (the mean maximum size,  $3.8 \times 4.0 \times 14.1$  mm; range,  $1.7-7.8 \times 1.3-6.9 \times 3.8-30.1$  mm). A previous study reported that cisterna chyli with a diameter of 5 mm or more were identified in 15% of the patients (30/200) on MR images (5).

Typical imaging findings of the cisterna chyli are located between the T11 and L2 vertebral level, tubular configuration, near-water attenuation and signal intensity on CT and MR images, and lack of change in size (5). Lee et al. (6) described the characteristics of the lymphatic ducts of giant cisterna chyli on post-Gadolinium-DTPA (diethylenetriamine penta-acetic acid) MR images as showing a fluid-fluid level in 30 minutes delayed images and a uniform enhancement of the cisternal contents in 4 to 5 hours delayed images.

The cisterna chyli can mimic pathologic conditions. An unusually located left-sided cisterna chyli may cause confusion in the differential diagnosis. Retrocrural lymphadenopathy, which is seen as a soft tissue mass with enhancement after contrast material administration, can be distinguished from the cisterna chyli, which exhibits fluid contents (7). Occasionally, a neurogenic tumor with cystic degeneration may present as retrocrural mass. However, the internal heterogeneity due to calcification, hemorrhage or a mass-like configuration suggest a neoplasm (8). Abscesses or hematomas can be detected in retrocrural space (9). Retrocrural abscesses manifest as fluid collections with wall enhancement and associated spondylitis. The

retrocrural hematoma could be diagnosed by high density on CT or hemorrhagic signal intensity on MR image and accompanying fracture of the adjacent vertebra. With other clinical significance, if surgery for chylothorax is planned or surgery with the risk of developing chylothorax, the presence of the left-sided cisterna chyli should be mentioned in the radiologic report.

In conclusion, radiologists should be aware of the leftsided cisterna chyli and be aware that this normal anatomic structure could be observed on radiologic images.

## Acknowledgments

This work was supported by the Soonchunhyang University Research Fund.

#### **REFERENCES**

- Rosenberger A, Abrams HL. Radiology of the thoracic duct.
  Am J Roentgenol Radium Ther Nucl Med 1971;111:807–820
- Meguid RA. Chylothorax: surgical ligation of the thoracic duct through thoracotomy. Oper Tech Thorac Cardiovasc Surg 2016;21:139-151
- Kurosaki Y, Fujikawa A. Left-sided cisterna chyli. AJR Am J Roentgenol 2000;175:1462
- Kiyonaga M, Mori H, Matsumoto S, Yamada Y, Sai M, Okada F. Thoracic duct and cisterna chyli: evaluation with multidetector row CT. Br J Radiol 2012;85:1052-1058
- 5. Pinto PS, Sirlin CB, Andrade-Barreto OA, Brown MA, Mindelzun RE, Mattrey RF. Cisterna chyli at routine abdominal MR imaging: a normal anatomic structure in the retrocrural space. Radiographics 2004;24:809-817
- Lee KC, Cassar-Pullicino VN. Giant cisterna chyli: MRI depiction with gadolinium-DTPA enhancement. Clin Radiol 2000;55:51-55
- Gollub MJ, Castellino RA. The cisterna chyli: a potential mimic of retrocrural lymphadenopathy on CT scans. Radiology 1996;199:477-480
- Rha SE, Byun JY, Jung SE, Chun HJ, Lee HG, Lee JM. Neurogenic tumors in the abdomen: tumor types and imaging characteristics. Radiographics 2003;23:29-43
- Restrepo CS, Eraso A, Ocazionez D, Lemos J, Martinez S, Lemos DF. The diaphragmatic crura and retrocrural space: normal imaging appearance, variants, and pathologic conditions. Radiographics 2008;28:1289–1305

278 www.i-mri.org