

Research Article

Check for updates

OPEN ACCESS

Received: Jul 17, 2019 Revised: Sep 25, 2019 Accepted: Oct 1, 2019

AL-Alawi H, Al-Nazhan S, Al-Maflehi N, Aldosimani MA, Zahid MN, Shihabi GN

*Correspondence to

Saad Al-Nazhan, BDS, MSD

Professor, Department of Restorative Dentistry-Endodontics, College of Dentistry, Riyadh Elm University, Riyadh 11681, Saudi Arabia.

E-mail: saad.alnazhan@riyadh.edu.sa

Copyright © 2020. The Korean Academy of Conservative Dentistry

This is an Open Access article distributed under the terms of the Creative Commons Attribution Non-Commercial License (https:// creativecommons.org/licenses/by-nc/4.0/) which permits unrestricted non-commercial use, distribution, and reproduction in any medium, provided the original work is properly cited.

Conflict of Interest

No potential conflict of interest relevant to this article was reported.

Author Contributions

Conceptualization: AL-Alawi H, Aldosimani MA, Zahid MN; Data curation: AL-Alawi H, Shihabi GN; Formal analysis: Al-Nazhan S, AL-Alawi H; Investigation: AL-Alawi H, Al-Nazhan S, Al-Maflehi N, Aldosimani MA, Zahid MN, Shihabi GN; Methodology: Al-Nazhan S; Project administration: AL-Alawi H; Resources: AL-Alawi H, Aldosimani MA, Zahid MN; Software: Al-Maflehi N; Supervision: Al-Nazhan S, AL-Alawi H; Validation: Al-Nazhan S, AL-Alawi H, Al-Maflehi N: Visualization: Al-Nazhan

The prevalence of radix molaris in the mandibular first molars of a Saudi subpopulation based on cone-beam computed tomography

Hassan AL-Alawi , 1 Saad Al-Nazhan , 2* Nassr Al-Maflehi , 3 Mazen A. Aldosimani , 4 Mohammed Nabil Zahid , 5 Ghadeer N. Shihabi 6

¹Dental Department, Ministry of Health Endodontist, Huraymala General Hospital, Riyadh, Saudi Arabia ²Department of Restorative Dentistry-Endodontics, College of Dentistry, Riyadh Elm University, Riyadh, Saudi Arabia

³Department of Preventive Dental Sciences-Biostatistics, College of Dentistry, King Saud University, Riyadh, Saudi Arabia

⁴Department of Oral Medicine and Diagnostic Sciences, College of Dentistry, King Saud University, Riyadh, Saudi Arabia

⁵Department of Preventive Dental Sciences, College of Dentistry, Prince Sattam Bin AbdulAziz University, Al Kharj, Saudi Arabia

⁶General Practitioner, Riyadh, Saudi Arabia

ABSTRACT

Objectives: The purpose of this study was to determine the incidence of radix molaris (RM) (entomolaris and paramolaris) in the mandibular first permanent molars of a sample Saudi Arabian subpopulation using cone-beam computed tomography (CBCT).

Materials and Methods: A total of 884 CBCT images of 427 male and 457 female Saudi citizens (age 16 to 70 years) were collected from the radiology department archives of 4 dental centers. A total of 450 CBCT images of 741 mature mandibular first molars that met the inclusion criteria were reviewed. The images were viewed at high resolution by 3 examiners and were analyzed with Planmeca Romexis software (version 5.2).

Results: Thirty-three (4.5%) mandibular first permanent molars had RM, mostly on the distal side. The incidence of radix entomolaris (EM) was 4.3%, while that of radix paramolaris was 0.3%. The RM roots had one canal and occurred more unilaterally. No significant difference in root configuration was found between males and females (p > 0.05). Types I and III EM root canal configurations were most common, while type B was the only RP configuration observed.

Conclusions: The incidence of RM in the mandibular first molars of this Saudi subpopulation was 4.5%. Identification of the supernumerary root can avoid missing the canal associated with the root during root canal treatment.

Keywords: Cone-beam CT; Mandibular first molar; Radix entomolaris; Radix molaris; Root canal morphology



S, AL-Alawi H, Aldosimani MA, Zahid MN, Shihabi GN; Writing - original draft: Al-Nazhan S; Writing - review & editing: Al-Nazhan S.

ORCID iDs

Hassan AL-Alawi https://orcid.org/0000-0001-8245-9795 Saad Al-Nazhan https://orcid.org/0000-0002-5997-0330 Nassr Al-Maflehi https://orcid.org/0000-0002-1705-5417 Mazen A. Aldosimani https://orcid.org/0000-0002-4105-2283 Mohammed Nabil Zahid https://orcid.org/0000-0001-5125-4762 Ghadeer N. Shihabi https://orcid.org/0000-0001-6653-138X

INTRODUCTION

In-depth knowledge of the internal anatomy of the root canal system and its variations is important for successful root canal treatment [1]. Preoperative radiographic imaging provides much-needed information about root canal morphology, including the No. of roots and canals. This allows the clinician to assess the correct course of endodontic treatment and increase the chance of a successful outcome [2,3]. The mandibular first molars usually have 3 or 4 canals and 2 roots; however, the No. of root canals and roots may vary. The presence of a supernumerary root in the mandibular first molar is called radix molaris (RM). The supernumerary root is usually located distolingually (radix entomolaris [EM]) with a global prevalence of 0.7%–33.1% [4-20] (**Table 1**). When the extra root is located on the mesiobuccal side, it is called radix paramolaris (PM). Several studies have demonstrated differences in root canal configurations such as shape and the No. of roots and canals among different populations [21-23]. The reported prevalence of 3-rooted mandibular first molars in Saudi Arabia ranges from 2.3%–6% based on visual examinations of extracted teeth [7,24] and conventional radiographs in clinical cases of endodontically-treated teeth [10].

Conventional radiographs are the most common diagnostic tool used to evaluate the morphology of mandibular roots [25]. Although radiographs can demonstrate the main morphological features of the tooth, the complexities and details of the root canal anatomy can be harder to visualize due to the use of 2-dimensional (2D) images to view a 3-dimensional (3D) object [26]. Cone-beam computed tomography (CBCT) has excellent resolution and can provide better visualization of the external and internal morphologies of the tooth and its root canal system compared to conventional and digital radiographs [27,28]. Therefore, CBCT can be especially helpful in clinical cases regarding root canal morphology. The purpose of this study was to determine the incidence of RM using CBCT of the mandibular first permanent molars in a sample Saudi Arabian subpopulation.

Table 1. Prevalence of supernumerary root in mandibular first molar

Author/reference Origin		Incidence (%)	Evaluation method	
Curzon and Curzon [4]	Mongoloid Keewatin Eskimo (Canada)	27	In vitro (extracted teeth)	
Reichart and Metah [5]	Thai (Thailand)	19.2	In vitro (extracted teeth)	
Walker [6]	Chinese (Hong Kong)	15	In vitro (extracted teeth)	
Younes et al. [7]	African (Egypt)	0.7	In vitro (extracted teeth)	
	Asian (Saudi Arabia)	2.3		
Zaatar et al. [8]	Kuwait	2.7	In vivo (periapical radiographs)	
Sperber and Moreau [9]	Senegal	3.1	In vitro (extracted teeth)	
Al-Nazhan [10]	Saudi Arabia	5.97	In vivo (periapical radiographs)	
Ahmed et al. [11]	Sudan	3	In vitro (extracted teeth)	
Schäfer et al. [12]	Germany	0.7	In vivo (periapical radiographs)	
Al-Qudah and Awawdeh [13]	Jordan	3.9	In vitro (extracted teeth)	
Song et al. [14]	Korea (Mongoloid origin)	33.1	In vivo (periapical radiographs)	
Zhang et αl. [15]	China	29	In vivo (CBCT)	
Demirbuga <i>et al</i> . [16]	Turkey	2.06	In vivo (CBCT)	
Mukhaimer and Azizi [17]	Palestine	3.73	In vivo (periapical radiographs)	
Rodrigues et al. [18]	Brazil	2.58	In vivo (CBCT)	
Rahimi et αl. [19]	Iran	3.00	In vivo (CBCT)	
Gupta et al. [20]	Haryana (North India)	13.00	In vivo (periapical radiographs and CBCT)	

CBCT, cone-beam computed tomography.



MATERIALS AND METHODS

This descriptive-analytic study was approved by the Ethical Committee of the Research Center of Riyadh Elm University College of Dentistry (RC/IRB/2018/1086). The study was conducted in compliance with the Helsinki Declaration and Guidelines for Good Clinical Practice.

Sample collection

Data were collected from archived CBCT images taken from 2014–2018 at the radiology departments of 4 dental centers: the College of Dentistry of Riyadh Elm University, King Saud University, Prince Sattam Bin Abdulaziz University, and Uranus Dental Center. A total of 884 CBCT images of 427 male and 457 female Saudi citizens were reviewed (**Table 2**). The CBCT images were captured using 3 different CBCT machines: the Promax 3D Max (Planmeca, Helsinki, Finland) (90 kVp, 10 mA, 10–15 seconds) and the Galileos Comfort (Sirona Dental Systems GmbH, Bensheim, Germany) (85 kVp, 7 mA, 14 seconds) using an isotropic voxel size of 0.2–0.4 mm, and the CS9300 (Carestream Dental LLC, Atlanta, GA, USA) (90 kVp, 10–15 mA, 15 seconds) using an isotropic voxel size of 0.9 mm. Images of mandibular first molars that met the following inclusion criteria were chosen for evaluation: 1) fully erupted first mandibular permanent molar; 2) no periapical lesions, resorption, or canal calcification; 3) no root canal fillings, cemented posts, or coronal restoration; 4) bilateral or unilateral location; and 5) mature (closed) root apices. A total of 450 CBCT images met the inclusion criteria.

Evaluation of CBCT images

Three examiners evaluated the CBCT images, 1 postgraduate (PG) endodontic resident in the last year (referred to as 'examiner') and 2 certified oral radiologists (referred to as 'radiologist'). Prior to the evaluation of the CBCT images, the PG resident was trained in the manipulation of CBCT images, locating the supernumerary root, and assessing the root canal configuration. The CBCT images were analyzed with Planmeca Romexis software (version 5.2; Planmeca). Images were viewed on a 32 in the LCD monitor (Hewlett-Packard, Palo Alto, CA, USA) at a resolution of 1,280 × 1,024 pixels. The classification systems of Carlsen and Alexandersen [29] and Song *et al.* [30] were used for the categorization of the root configurations. The image evaluations were done under sufficient magnification and contrast to ensure optimal visualization. Extra roots, when present, were classified as either entomolaris or paramolaris.

Statistical analysis

All statistical analyses were performed using SPSS software (version 20; IBM Corp., Armonk, NY, USA). To establish inter- and intra-examiner reliability, ten cases were selected to be read by the examiner and radiologists and were measured using Cohen's kappa coefficient. The Kappa agreement test of the reading between the examiners was 97%, which considered the solid agreement and statistically significant ($p \le 0.05$). Continuous data were evaluated using descriptive statistics. The χ^2 test was used to assess the differences in root configuration classification between males and females.

Table 2. Total number of evaluated cone-beam computed tomography images

Dental center		Total fit criteria		
	Male	Female	Total	
Riyadh Elm University	105	160	265	82
King Saud University	134	135	269	193
Prince Sattam Bin Abdulaziz University	144	81	225	116
Uranus Dental Center	44	81	125	59
Total	427	457	884	450



RESULTS

Root morphology

Thirty-three (4.5%) mandibular first permanent molars had supernumerary roots, mostly on the distal side (**Figure 1, Table 3**). The incidence of EM was 4.2%, while that of PM was 0.3% (**Table 4**). The RM roots predominantly had one canal and most often occurred unilaterally. The bilateral occurrence was 1.3% (**Figure 2**). There was no significant difference in root configuration between males and females (p > 0.05).

Root configuration

Types I (1.5%) and III (1.3%) of Song *et al.* [30] classification were the most common root configurations for EM (**Table 5**), while only 2 unilateral teeth of type (B) PM of Carlsen and Alexandersen [29] classification were observed.

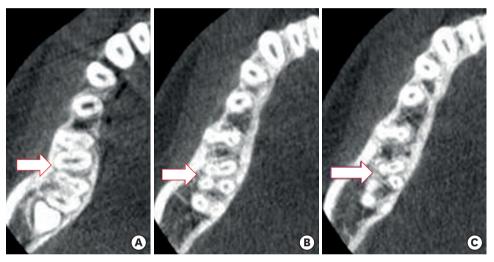

Figure 1. (A) Cone-beam computed tomography (CBCT) images of mandibular first molar showing 4 canals (arrow). (B) CBCT showing disto-buccal root with one canal (arrow). (C) Separated distal roots with one canal each (arrow).

Table 3. Number of roots of mandibular first molar in relation to sex and jaw side

Sex	Jaw side	Total No. of patients	Total No. of teeth		No. of roots		
				1	2	3	
Male	Bilateral	165	330	0	326 (44.0%)	4 (0.5%)	
	Unilateral	87	87	0	77 (10.4%)	10 (1.4%)	
Female	Bilateral	126	252	1 (0.1%)	245 (33.1%)	6 (0.8%)	
	Unilateral	72	72	0	59 (8.0%)	13 (1.8%)	
Total		450	741	1 (0.1%)	707 (95.4%)	33 (4.5%)	

Table 4. Number and percentages of patients with entomolaris (distolingual root) and paramolaris (mesiobuccal root) in mandibular first molars according to sex and jaw side (*n* = 741)

Sex	Jaw side	Total No. of patients	Total No. of teeth	Radix molaris		
				Entomolaris	Paramolaris	
Male	Bilateral	2	4	4 (0.5%)	0	
	Unilateral	10	10	8 (1.1%)	2 (0.3%)	
	Total	12	14	12 (1.6%)	2 (0.3%)	
Female	Bilateral	3	6	6 (0.8%)	0	
	Unilateral	13	13	13 (1.8%)	0	
	Total	16	19	19 (2.6%)	0	
Grand total		28	33 (4.5%)	31 (4.2%)	2 (0.3%)	



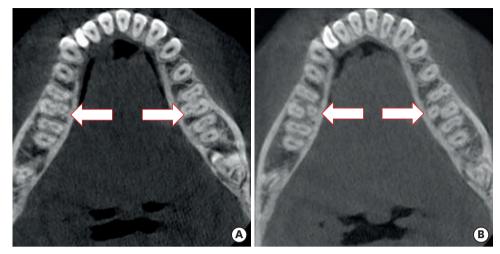

Figure 2. (A) Cone-beam computed tomography (CBCT) images of mandibular first molar showing disto-lingual root bilateral entomolaris (arrow). (B) Bilateral separated roots with one canal (arrow).

Table 5. Morphology of the distolingual root	(entomolaris) based on Song et al.	[30] classification. $(n = 741)$
--	------------------------------------	----------------------------------

	0,	0 (
Sex	Jaw side	Total No. of patients	Total No. of teeth	Song et al. [30] classification				
				Туре І	Type II	Type III	Small type	Conical type
Male	Bilateral	2	4	0	2	2	0	0
	Unilateral	8	8*	2	2	3	1	0
	Total	10	12	2	4	5	1	0
Female	Bilateral	3	6	2	2	2	0	0
	Unilateral	13	13	7	2	3	1	0
	Total	16	19	9	4	5	1	0
Grand total		26*	31 (4.2%)	11 (1.5%)	8 (1.1%)	10 (1.3%)	2 (0.3%)	0

*The other 2 teeth of 2 patients were type B of Carlsen and Alexandersen [29] classification.

DISCUSSION

The prevalence of RM in the current study was 4.5%, which is close to those values reported by Rodrigues *et al.* [18] and Rahimi *et al.* [19] and far less than those reported by Zhang *et al.* [15], Gupta *et al.* [20], and Wang *et al.* [31]. The occurrence of RM in both males and females in the current study was predominantly unilateral (n = 23, 3.1%). This value is far lower than in a previous study by Quackenbush [32], which reported RM occurring unilaterally in approximately 40% of all cases.

Previous studies have used extracted teeth to determine the frequency of RM. This technique might underestimate the true frequency because small supernumerary roots might easily fracture during extraction [5,6,21,33,34]. Periapical radiographs from different angles can also be done to identify supernumerary roots. An angulated main beam is usually used to avoid superimposition of the larger distobuccal root [33]. Although this technique may accurately capture the tooth's main morphological features, the complexities and details of the root canal's anatomy cannot be shown due to the nature of using 2D images to visualize a 3D object [26]. The identification of additional supernumerary roots in the distal and/ or mesial aspect of the mandibular first molar is considered important for the long-term outcome of the endodontically-treated tooth.

The present study used CBCT to determine the occurrence of RM in the permanent mandibular molars among a Saudi subpopulation. Patel *et al.* [35] reported that the root



morphology and the No. of root canals and their convergence or divergence from each other are better visualized using 3D imaging techniques. The use of CBCT provides the clinician with the ability to observe an area in 3 different planes (sagittal, coronal, and axial), which has been reported to eliminate the superimposition of anatomic structures [36,37]. In addition, Neelakantan *et al.* [37] reported that CBCT and peripheral quantitative computed tomography were as accurate as the modified canal staining and tooth clearing technique for the study of canal morphology. Furthermore, Matherne *et al.* [27] stated that CBCT could identify a greater No. of root canal systems than digital radiographs. Compared to conventional medical computed tomography, CBCT allows less scan time, a lower radiation dose, and higher resolution imaging [37].

The incidence of RM in mandibular first permanent molars has been reported as being associated with certain ethnic groups. RM has been found more frequently in Asian populations than in other racial groups, especially in China and Korea (27%–33%) [4,14,15,38]. In the Asian race, it is considered to be a normal morphological variant. In contrast, the incidence of RM has not been reported in Turkish [23], Spanish [39], Pakistani [40], or Ugandan populations [41]. Other studies using extracted teeth or periapical radiographs reported similar findings, including those of Zaatar *et al.* [8] in a Kuwaiti population, Sperber and Moreau [9] in a Senegalese population, Ahmed *et al.* [11] in a Sudanese population, Al-Qudah and Awawdeh [13] in a Jordanian population, and Mukhaimer and Azizi [17] in a Palestinian population.

In comparison to previous studies evaluating RM in a Saudi population, the findings of the current study are higher than those of Younes *et al.* [7] using extracted teeth (2.3%), and lower than the clinical and radiographic evaluation by Al-Nazhan [10] (5.97%) and extraction evaluation by Bahammam and Bahammam [24] (6.0%). Teeth that were clinically and radiographically evaluated by Al-Nazhan [10] were difficult cases referred to the endodontic clinic. Similar findings were reported by Song *et al.* [30], who reported a frequency of 24.5% when using computed tomography compared to 33.1% when using periapical radiographs [14]. They concluded that the relationship of the distolingual roots between the first and second molars could be explained by the developmental theory [42]. They further added that the occurrence of distolingual roots might be regarded as a characteristic feature of the field in which the first permanent molar is the key tooth.

Different classification systems have been used to describe the morphological features of supernumerary roots in mandibular molars [14,29,43]. The morphology of RM in the present study was classified according to Carlsen and Alexandersen [29] and Song *et al.* [30]. In the case of a mesiobuccal root (PM), Carlsen and Alexandersen [29] examined 203 permanent molars and found 5 cases of type A and none of type B. In the current study, we found only 2 cases of type B and none of type A. This difference could be related to ethnicity. Regarding the distolingual root (EM), Song *et al.* [30] examined computed tomography images of first mandibular molars and divided the morphologic features of the supernumerary root into 5 types according to the pattern of their morphology. In the current study, we predominantly saw Types I and III. This is different from the findings of Song *et al.* [30] who reported type II as the most predominant, and this could be related to ethnicity.

The etiology behind the formation of supernumerary roots in mandibular molars is unclear. Their formation could be related to external factors during odontogenesis or to an atavistic or polygenetic gene [44]. Kim *et al.* [45] reported that the crowns of first permanent molars



with distolingual extra-roots had significantly larger intercuspal distances between the distobuccal and distolingual cusp tips and a larger distal buccolingual width than those without. Furthermore, the distance from the EM (distolingual root) apex to the outer surface of the buccal cortical bone was calculated by Kim *et al.* [46] and found it to be within 12.09 mm. They concluded that the knowledge of the anatomic and morphologic of the mandibular first molar could be useful in endodontic treatment planning. In addition, the outline of the pulp chamber in molars with 3 root canals is triangular, while molars with 4 canals where the extra root (RM) might be present have a rectangular or rhomboidal chamber [9]. This should be considered during root canal treatment to avoid missing the canal of the extra root.

The presence of EM or PM has important clinical implications in endodontic therapy. Identification of these supernumerary roots can avoid missing the canal associated with the root during root canal treatment. EM root is often located in the same plane of the PM root, and superimposition of both roots can appear on conventional radiographs, leading in an inaccurate diagnosis. To reveal the EM, a second radiograph from a more mesial or distal angle or using CBCT should be taken. A CBCT image will show the exact position of the supernumerary root and helps in tracking its curvature in order to avoid procedural errors during root canal treatment.

CONCLUSIONS

Within the limitations of this study, we found that the incidence of RM in the mandibular first molars of a Saudi subpopulation was 4.5%. In addition, we found that CBCT is an accurate, reliable, non-invasive, and practical technique for identifying RM in mandibular first molars.

REFERENCES

- Segura-Egea JJ, Jiménez-Pinzón A, Ríos-Santos JV. Endodontic therapy in a 3-rooted mandibular first molar: importance of a thorough radiographic examination. J Can Dent Assoc 2002;68:541-544.
 PUBMED
- Slowey RR. Radiographic aids in the detection of extra root canals. Oral Surg Oral Med Oral Pathol 1974;37:762-772.
 PUBMED | CROSSREF
- Vertucci FJ. Root canal anatomy of the human permanent teeth. Oral Surg Oral Med Oral Pathol 1984;58:589-599.
 PUBMED | CROSSREF
- Curzon ME, Curzon JA. Three-rooted mandibular molars in the Keewatin Eskimo. J Can Dent Assoc (Tor) 1971;37:71-72.
 PUBMED
- Reichart PA, Metah D. Three-rooted permanent mandibular first molars in the Thai. Community Dent Oral Epidemiol 1981;9:191-192.
 PUBMED | CROSSREF
- Walker RT. Root form and canal anatomy of mandibular first molars in a southern Chinese population. Endod Dent Traumatol 1988;4:19-22.
 PUBMED | CROSSREF
- Younes SA, al-Shammery AR, el-Angbawi MF. Three-rooted permanent mandibular first molars of Asian and black groups in the Middle East. Oral Surg Oral Med Oral Pathol 1990;69:102-105.
 PUBMED | CROSSREF
- Zaatar EI, al-Kandari AM, Alhomaidah S, al-Yasin IM. Frequency of endodontic treatment in Kuwait: radiographic evaluation of 846 endodontically treated teeth. J Endod 1997;23:453-456.
 PUBMED | CROSSREF



- Sperber GH, Moreau JL. Study of the number of roots and canals in Senegalese first permanent mandibular molars. Int Endod J 1998;31:117-122.
 PUBMED | CROSSREF
- al-Nazhan S. Incidence of four canals in root-canal-treated mandibular first molars in a Saudi Arabian sub-population. Int Endod J 1999;32:49-52.
 PUBMED | CROSSREF
- Ahmed HA, Abu-bakr NH, Yahia NA, Ibrahim YE. Root and canal morphology of permanent mandibular molars in a Sudanese population. Int Endod J 2007;40:766-771.
- Schäfer E, Breuer D, Janzen S. The prevalence of three-rooted mandibular permanent first molars in a German population. J Endod 2009;35:202-205.
 PUBMED | CROSSREF
- Al-Qudah AA, Awawdeh LA. Root and canal morphology of mandibular first and second molar teeth in a Jordanian population. Int Endod J 2009;42:775-784.
 PUBMED | CROSSREF
- Song JS, Kim SO, Choi BJ, Choi HJ, Son HK, Lee JH. Incidence and relationship of an additional root in the mandibular first permanent molar and primary molars. Oral Surg Oral Med Oral Pathol Oral Radiol Endod 2009;107:e56-e60.
 PUBMED | CROSSREF
- Zhang R, Wang H, Tian YY, Yu X, Hu T, Dummer PM. Use of cone-beam computed tomography to evaluate root and canal morphology of mandibular molars in Chinese individuals. Int Endod J 2011;44:990-999.
 PUBMED | CROSSREF
- Demirbuga S, Sekerci AE, Dinçer AN, Cayabatmaz M, Zorba YO. Use of cone-beam computed tomography to evaluate root and canal morphology of mandibular first and second molars in Turkish individuals. Med Oral Patol Oral Cir Bucal 2013;18:e737-e744.
 PUBMED | CROSSREF
- Mukhaimer R, Azizi Z. Incidence of radix entomolaris in mandibular first molars in Palestinian population: a clinical investigation. Int Sch Res Notices 2014;2014:405601.
 PUBMED | CROSSREF
- Rodrigues CT, Oliveira-Santos C, Bernardineli N, Duarte MA, Bramante CM, Minotti-Bonfante PG, Ordinola-Zapata R. Prevalence and morphometric analysis of three-rooted mandibular first molars in a Brazilian subpopulation. J Appl Oral Sci 2016;24:535-542.
 PUBMED | CROSSREF
- Rahimi S, Mokhtari H, Ranjkesh B, Johari M, Frough Reyhani M, Shahi S, Seif Reyhani S. Prevalence of extra roots in permanent mandibular first molars in Iranian population: a CBCT analysis. Iran Endod J 2017;12:70-73.
- 20. Gupta A, Duhan J, Wadhwa J. Prevalence of three rooted permanent mandibular first molars in Haryana (North Indian) population. Contemp Clin Dent 2017;8:38-41.
- Walker RT, Quackenbush LE. Three-rooted lower first permanent molars in Hong Kong Chinese. Br Dent J 1985;159:298-299.
 PUBMED | CROSSREF
- Gulabivala K, Opasanon A, Ng YL, Alavi A. Root and canal morphology of Thai mandibular molars. Int Endod J 2002;35:56-62.
 PUBMED | CROSSREF
- Sert S, Aslanalp V, Tanalp J. Investigation of the root canal configurations of mandibular permanent teeth in the Turkish population. Int Endod J 2004;37:494-499.
 PUBMED | CROSSREF
- 24. Bahammam LA, Bahammam HA. The incidence of radix entomolaris in mandibular first permanent molars in a Saudi Arabian sub-population. JKAU Med Sci 2011;18:83-90.
- Wu DM, Wu YN, Guo W, Sameer S. Accuracy of direct digital radiography in the study of the root canal type. Dentomaxillofac Radiol 2006;35:263-265.
 PUBMED | CROSSREF
- Omer OE, Al Shalabi RM, Jennings M, Glennon J, Claffey NM. A comparison between clearing and radiographic techniques in the study of the root-canal anatomy of maxillary first and second molars. Int Endod J 2004;37:291-296.
 PUBMED | CROSSREF

https://rde.ac



- Matherne RP, Angelopoulos C, Kulild JC, Tira D. Use of cone-beam computed tomography to identify root canal systems *in vitro*. J Endod 2008;34:87-89.
 PUBMED | CROSSREF
- 28. Al-Shehri S, Al-Nazhan S, Shoukry S, Al-Shwaimi E, Al-Sadhan R, Al-Shemmery B. Root and canal configuration of the maxillary first molar in a Saudi subpopulation: a cone-beam computed tomography study. Saudi Endod J 2017;2:69-76.
- Carlsen O, Alexandersen V. Radix paramolaris in permanent mandibular molars: identification and morphology. Scand J Dent Res 1991;99:189-195.
 PUBMED
- Song JS, Choi HJ, Jung IY, Jung HS, Kim SO. The prevalence and morphologic classification of distolingual roots in the mandibular molars in a Korean population. J Endod 2010;36:653-657.
 PUBMED | CROSSREF
- Wang Y, Zheng QH, Zhou XD, Tang L, Wang Q, Zheng GN, Huang DM. Evaluation of the root and canal morphology of mandibular first permanent molars in a western Chinese population by cone-beam computed tomography. J Endod 2010;36:1786-1789.
 PUBMED | CROSSREF
- 32. Quackenbush LE. Mandibular molar with three distal root canals. Endod Dent Traumatol 1986;2:48-49. PUBMED | CROSSREF
- 33. Loh HS. Incidence and features of three-rooted permanent mandibular molars. Aust Dent J 1990;35:434-437. PUBMED | CROSSREF
- 34. Salarpour M, Farhad Mollashahi N, Mousavi E, Salarpour E. Evaluation of the effect of tooth type and canal configuration on crown size in mandibular premolars by cone-beam computed tomography. Iran Endod J 2013;8:153-156.
 - PUBMED
- Patel S, Dawood A, Ford TP, Whaites E. The potential applications of cone beam computed tomography in the management of endodontic problems. Int Endod J 2007;40:818-830.
 PUBMED | CROSSREF
- Cotton TP, Geisler TM, Holden DT, Schwartz SA, Schindler WG. Endodontic applications of cone-beam volumetric tomography. J Endod 2007;33:1121-1132.
 PUBMED | CROSSREF
- Neelakantan P, Subbarao C, Subbarao CV. Comparative evaluation of modified canal staining and clearing technique, cone-beam computed tomography, peripheral quantitative computed tomography, spiral computed tomography, and plain and contrast medium-enhanced digital radiography in studying root canal morphology. J Endod 2010;36:1547-1551.
 PUBMED | CROSSREF
- Gu Y, Lu Q, Wang H, Ding Y, Wang P, Ni L. Root canal morphology of permanent three-rooted mandibular first molars--part I: pulp floor and root canal system. J Endod 2010;36:990-994.
 PUBMED | CROSSREF
- 39. Fabra-Campos H. Unusual root anatomy of mandibular first molars. J Endod 1985;11:568-572. PUBMED | CROSSREF
- 40. Wasti F, Shearer AC, Wilson NH. Root canal systems of the mandibular and maxillary first permanent molar teeth of south Asian Pakistanis. Int Endod J 2001;34:263-266.
 PUBMED | CROSSREF
- Rwenyonyi CM, Kutesa A, Muwazi LM, Buwembo W. Root and canal morphology of mandibular first and second permanent molar teeth in a Ugandan population. Odontology 2009;97:92-96.
 PUBMED | CROSSREF
- 42. Scott GR, Turner CG. The anthropology of modern human teeth: dental morphology and its variation in recent human populations. Cambridge, NY: Cambridge University Press; 1997. p74–130.
- De Moor RJ, Deroose CA, Calberson FL. The radix entomolaris in mandibular first molars: an endodontic challenge. Int Endod J 2004;37:789-799.
 PUBMED | CROSSREF
- 44. Tinelli ME. Ethnic variations in the topography of the root canals. Electronic J Endod Rosario 2011;2:558-562.
- 45. Kim KR, Song JS, Kim SO, Kim SH, Park W, Son HK. Morphological changes in the crown of mandibular molars with an additional distolingual root. Arch Oral Biol 2013;58:248-253.
 PUBMED | CROSSREF
- 46. Kim HH, Jo HH, Min JB, Hwang HK. CBCT study of mandibular first molars with a distolingual root in Koreans. Restor Dent Endod 2018;43:e33.
 PUBMED | CROSSREF